



This is a digital copy of a book that was preserved for generations on library shelves before it was carefully scanned by Google as part of a project to make the world's books discoverable online.

It has survived long enough for the copyright to expire and the book to enter the public domain. A public domain book is one that was never subject to copyright or whose legal copyright term has expired. Whether a book is in the public domain may vary country to country. Public domain books are our gateways to the past, representing a wealth of history, culture and knowledge that's often difficult to discover.

Marks, notations and other marginalia present in the original volume will appear in this file - a reminder of this book's long journey from the publisher to a library and finally to you.

Usage guidelines

Google is proud to partner with libraries to digitize public domain materials and make them widely accessible. Public domain books belong to the public and we are merely their custodians. Nevertheless, this work is expensive, so in order to keep providing this resource, we have taken steps to prevent abuse by commercial parties, including placing technical restrictions on automated querying.

We also ask that you:

- + *Make non-commercial use of the files* We designed Google Book Search for use by individuals, and we request that you use these files for personal, non-commercial purposes.
- + *Refrain from automated querying* Do not send automated queries of any sort to Google's system: If you are conducting research on machine translation, optical character recognition or other areas where access to a large amount of text is helpful, please contact us. We encourage the use of public domain materials for these purposes and may be able to help.
- + *Maintain attribution* The Google "watermark" you see on each file is essential for informing people about this project and helping them find additional materials through Google Book Search. Please do not remove it.
- + *Keep it legal* Whatever your use, remember that you are responsible for ensuring that what you are doing is legal. Do not assume that just because we believe a book is in the public domain for users in the United States, that the work is also in the public domain for users in other countries. Whether a book is still in copyright varies from country to country, and we can't offer guidance on whether any specific use of any specific book is allowed. Please do not assume that a book's appearance in Google Book Search means it can be used in any manner anywhere in the world. Copyright infringement liability can be quite severe.

About Google Book Search

Google's mission is to organize the world's information and to make it universally accessible and useful. Google Book Search helps readers discover the world's books while helping authors and publishers reach new audiences. You can search through the full text of this book on the web at <http://books.google.com/>

LANE MEDICAL LIBRARY STAMFORD STOR
S561 .J13 1869
A practical treatise on operative dentis



24503364212



Gift of
Dr. Dudley Smith

LANE MEDICAL LIBRARY
STANFORD UNIVERSITY
MEDICAL CENTER
STANFORD, CALIF. 94305

LINDSAY & BLAKISTON'S DENTAL PUBLICATIONS.

1.

HARRIS'S DICTIONARY OF MEDICAL TERMINOLOGY, DENTAL SURGERY, AND THE COLLATERAL SCIENCES.

Third Edition, carefully revised and enlarged. Royal octavo.
Cloth, \$6 50. Sheep, \$7 50.

2.

HARRIS'S PRINCIPLES AND PRACTICE OF DENTAL SURGERY.

Ninth Edition, with 320 Illustrations. Royal octavo.
Cloth, \$6 00. Sheep, \$7 00.

3.

BOND'S PRACTICAL TREATISE ON DENTAL MEDICINE.

Being a Compendium of Medical Science, as Connected with the Study of Dental Surgery. Third Edition. Octavo. Sheep, \$3 00

4.

ROBERTSON'S MANUAL ON EXTRACTING TEETH.

Founded on the Anatomy of the Parts involved in the Operation, &c., &c.
Second Edition. 12mo. \$1 50.

5.

TAFT'S PRACTICAL TREATISE ON OPERATIVE DENTISTRY.

A new edition, thoroughly revised, containing 86 Illustrations.
Octavo. Sheep, \$3 75.

6.

FOX AND HARRIS ON THE HUMAN TEETH.

Their Natural History, Structure, &c. With 250 Illustrations. Octavo. \$4 00.

7.

RICHARDSON'S PRACTICAL TREATISE ON MECHANICAL DENTISTRY.

With over 100 Illustrations. Octavo. Sheep, \$3 50.

8.

HANDY'S TEXT-BOOK OF ANATOMY, AND GUIDE TO DISSECTIONS.

With 312 Illustrations. Octavo. Sheep, \$4 00.

9.

PIGGOT'S DENTAL CHEMISTRY AND METALLURGY.

In one volume, octavo. Sheep, \$3 50.

10.

TOMES' SYSTEM OF DENTAL SURGERY.

With 208 beautifully executed Illustrations. Octavo. Sheep, \$4 50.

A
PRACTICAL TREATISE
ON
OPERATIVE DENTISTRY.

By J. TAFT,
PROFESSOR OF OPERATIVE DENTISTRY AND DENTAL HYGIENE IN THE OHIO
COLLEGE OF DENTAL SURGERY.

Second Edition,

WITH
EIGHTY-SIX ILLUSTRATIONS.

PHILADELPHIA:
LINDSAY & BLAKISTON.

1868.

45

Entered, according to Act of Congress, in the year 1868,
BY LINDSAY & BLAKISTON,
In the Clerk's Office of the District Court for the Eastern District of
Pennsylvania.

WASSEL

HENRY B. ASHWAD, PRINTER,
Nos. 1107 and 1104 Sanson Street, Philadelphia.

PREFACE.

SECOND EDITION.

THE preparation of the present edition of this work, has been attended with more labor and effort, than the author had anticipated.

The first edition at the time of its writing was designed to embody and present the principles and practice of the profession in the operative department, in its highest attainment.

Since that time, however, so great have been the changes in many points of practice and application of principles, that those given as the best, nine years ago, are superseded by others and out of use; so that in many particulars the labor has been almost equal to the preparation of new matter.

The object in this, as in the former edition, has been to bring the work up to the present status of the profession; and though it has been accomplished with many misgivings and consciousness of defects, the author is not without hope that it may be of value to those preparing to enter the profession, if not to those already in it.

CINCINNATI, April 1, 1868.

PREFACE.

THE exigences of the Profession seemed to require, for the department of Operative Dentistry, a work that should contain all that is known in this branch of the science. To answer that requirement, the author of the present work has aimed to furnish, in as compact a form as possible, the Principles of the Science, properly digested, the Experiments Detailed, the Manipulations Described, and the whole methodized and thus made available to the Student and the Practitioner. In the accomplishment of this object, he has, he believes, included everything meritorious or important in this department of Dental Study.

To the dental writers whose labors have lightened, in any degree, the toil of this undertaking, the intelligent reader will ascribe the credit due; and to the members of the profession, whose suggestions have found place in various parts of the volume, the author gratefully acknowledges his obligations.

J. TAFT.

CINCINNATI, July 1, 1859.

CONTENTS.

CHAPTER I.

	PAGE
Introduction,	17
Deposits,	18
Tartar,	18
Origin of,	19
Points of Deposit.	20
Effects of,	21
Method of Removing,	22
Green Tartar,	24
Origin of,	25
Treatment of,	26
Irregularity,	27
Effects of,	28
Atrophy,	29
Cause of,	30
Effects of,	32
Exostosis,	31
Effects of,	34
Cause of,	34
Denuding,	35
Chemical Abrasion,	37
Cause of,	38
Necrosis of the Teeth,	39
Causes of,	41

CHAPTER II.

Caries of the Teeth,	42
Causes of Caries,	52
Predisposing causes of Caries,	52
Exciting causes of Caries,	56
Comparative liability to Decay,	63
Consequences of Caries,	65
Treatment of Caries,	67

CHAPTER III.

General Remarks on Filling,	73
Materials for Filling—their properties,	77
Lead,	81
Tin,	81
Silver,	83
Platinum,	84
Gold,	85
Various Preparations of Gold,	87
Crystal Gold,	88
Amalgam,	90
Non-metallic Materials,	93
Hill's Stopping,	94
Os Artificial,	96

CHAPTER IV.

Instruments for Filling,	97
Heavy Cutting Instruments,	97
Drills,	99
Bur Drills,	99
Scranton's Drill,	101
Common Drills,	102
Drill Ring,	103
Drill Stocks,	103

CONTENTS.

xiii

Broaches,	104
Excavators,	105
Manufacture of Excavators,	109
Plugging Instruments,	111
The File,	119
File Caries,	121
Use of the File,	122
Mode of using the File,	123

CHAPTER V.

Separation of the Teeth,	127
------------------------------------	-----

CHAPTER VI.

Filling Teeth,	134
Examination,	135
Opening Cavities,	136
Removal of Decay,	138
Forming Cavities,	142
Drying Cavities,	150
Introducing the Filling,	154
Cylinder or Block Filling,	159
Forming Blocks,	160
Introducing the Blocks,	163
Pellets,	166
Adhesive Foil,	167
The Mallet,	171
Crystal or Sponge Gold,	174
Finishing Fillings,	179

CHAPTER VII.

Classification of Decayed Cavities,	183
Filling by Classes and Modifications,	185
First Class,	185
Exclusion of Saliva,	188

Filling with Foil,	195
Adhesive Foil,	196
Crystal Gold,	198
1st Modification,	199
2d Modification,	201
Second Class,	201
1st Modification,	203
Third Class,	205
2d Modification,	209
Fourth Class,	210
1st Modification,	215
2d Modification,	217
3d Modification,	218
4th Modification,	219
Fifth Class,	222
Special Cases,	226
The Palatal portion of the Crown broken away, leaving the outer portion standing—nerve not exposed,	227
Filling large Cavities on the Labial Surfaces of the Superior Incisor,	231

CHAPTER VIII.

Pathological Conditions,	233
Inflamed Dentine,	234
Treatment of Inflamed Dentine,	237
Tannin, or Tannic Acid,	240
Creosote, or Carbolic Acid,	241
Nitrate of Silver,	241
Chlorid of Zinc,	243
Terchlorid of Gold,	244
Arsenious Acid,	245
Alkaline Caustics,	247

CONTENTS.

xv

CHAPTER IX.

Exposed Pulp,	249
Treatment of Exposed Pulp,	251
Destruction of the Pulp,	260
Actual Caution,	265
Potential Caution,	266
Arsenious Acid,	266
Application of,	268
Filling Pulp-Cavities and Canals,	273
Preparing the Teeth and Roots for Filling,	281
Dental Periostitis,	290
Treatment of,	293
Alveolar Abscess,	297
Treatment of,	299

CHAPTER X.

Pivot Teeth,	307
Fitting the Crown,	311
Attachment of the Crown,	314
Wood Pivots,	314
Metallic Pivots,	319

CHAPTER XI.

Extraction of Teeth,	325
General Remarks,	325
Indications for Extraction,	332
Extracting Instruments,	334
The Key,	336
Modus Operandi of,	336
The Forceps,	340
Elevators,	351
Hooks,	352
The Screw,	353
The Gum-Lancet,	354
Method of Lancing the Gums,	357

Extraction of the Teeth,	358
Superior Incisors,	358
Superior Cuspids,	361
Superior Bicuspid,	362
Superior Molars,	365
Extraction of Roots,	367
Removal of the Dentes Sapiientiæ,	368
Extraction of the Inferior Incisors,	371
Roots,	372
Inferior Cuspids,	372
Inferior Bicuspid,	374
Inferior Molars,	375
Inferior Dentes Sapiientiæ,	379
Extraction preparatory to the Insertion of Artificial	
Dentures,	380
Conditions to be observed in the Extraction,	382

CHAPTER XII.

Accidents in the Extraction of Teeth,	388
Hæmorrhage,	389
Treatment,	391
Fracture of the Alveolus,	400
Laceration of the Gums,	402
Breaking the Teeth,	402
Removal of a Wrong Tooth,	403
Dislocation of the Inferior Maxillary,	406
Syncope,	408

CHAPTER XIII.

Anæsthetics,	410
Ether—Chloroform,	410
Nitrous Oxide,	415
Local Anæsthesia,	416
Congelation,	416
Extraction by Electro-Magnetism,	420
Application,	422

OPERATIVE DENTISTRY.

CHAPTER I.

INTRODUCTION.

As introductory to the following treatise, a cursory consideration of those conditions and diseases of the teeth which require the aid of dental surgery, would seem appropriate. To refer, however, to all of these, or to remark extendedly upon any of them, would not be consistent with the design of this work, or necessary to a proper understanding of the subjects proposed. Only those affections which pertain to the teeth directly, and which for the most part, are confined to the tooth-substance itself, will here be considered. Nor will the pathology of contiguous parts be introduced; for the treatment of these, being mainly therapeutic rather than surgical, would involve a discussion of questions not within the scope of the present volume. Indeed, it is proposed merely to speak of those affections of the teeth, which generally

suggest surgical remedies, and which are implicated more or less in the operations described in the following pages ; and first, of

DEPOSITS.

In this term are included those calcareous formations commonly called *tartar*, a certain coloring matter denominated *green or brown stain*, and such other impurities on the teeth as result from neglect, the use of tobacco, and like causes. The word

TARTAR

Implies all calcareous desposits upon the teeth. Of this substance there are several varieties, the more obvious of which have respect to color, composition and consistence. In color, there are all shades, from a white as light as that of the tooth, or even lighter, to a jet black ; and in consistence, all degrees, from a thick, gummy mucus, to nearly the density of the dentine itself. The color will, in most cases, be indicative of the density, the lightest shade corresponding with the softest, and the darkest with the hardest consistence. The tenacity to the teeth is also in proportion to the density, the dense and dark adhering most firmly. The density of the desposit, too, is generally indicative

of the rapidity of its formation, being in an inverse ratio to this.

All the varieties of tartar are composed principally of the same elements,—phosphate of lime, fibrin, fat, and animal matter being contained in them all, though in various proportions. The fact that some varieties are soluble in acids, and others not, has been adduced to prove that they are entirely different in their composition. This, however, is accounted for on another hypothesis: in the softer varieties, the phosphate of lime is so protected by the fat and the animal matter that, under ordinary circumstances, acid can not come in contact with it; but the dense varieties are very soluble, because the acid readily comes in contact with the calcareous material.

Its origin.—It is a precipitate of the saliva,—or at least the phosphate of lime, and probably the fibrin, comes into the mouth with the saliva; while perhaps the fat and other animal matter are deposited from the mucus. In all cases in which this substance is formed upon the teeth, the saliva has a definite alkaline character, holding in solution the phosphate of lime, which, by the action of the acid mucus upon the saliva, is precipitated.

Persons of a lymphatic temperament, or a tendency toward it, with muscles of a soft, flabby texture, hair light, teeth of a rather inferior quality, and a free flow

of saliva, are most subject to the deposition of tartar; yet there are conditions of almost all constitutions, in which it is freely eliminated. That it is precipitated from the saliva, is a fact so easily demonstrated and so generally admitted, that it need not here be considered.

Points of Deposit.—The points at which salivary calculus is deposited in the greatest quantities upon the teeth, are in the vicinity of the orifices of the salivary ducts; and hence it is found most abundant on the lingual surfaces of the inferior anterior teeth, and on the buccal surfaces of the superior molars. Frequently, also, it collects in considerable quantities upon the external surfaces of the inferior front teeth. The points upon the teeth to which it most readily attaches, are at the necks, immediately beneath the free margin of the gum, and at the termination of the enamel where it is thickest. A nucleus once formed, and it encroaches upon the crown of the tooth, if no means are employed to prevent its lodgment, at a rate determined by the condition of the saliva.

It is deposited first and most abundantly on the necks of the teeth, because here the saliva first comes in contact with these organs, and here remains for the longest periods and in the largest quantities. That it is precipitated very soon after the saliva enters the mouth, is evident from the fact that it is

found collected upon the superior molars, just in the vicinity of the orifices of the ducts-of-Steno, where the saliva cannot be retained for any considerable time, by reason of the position, but must very soon pass along upon the surfaces of the contiguous teeth, on which we generally find it deposited in much smaller quantities. Indeed, this calcareous material has been sometimes found in the salivary ducts themselves.

Its Effects.—It exercises no directly injurious influence upon the substance of the teeth; but it is highly prejudicial to the parts immediately in connection with them, upon which they depend for support. It encroaches upon the gums and alveoli, and causes an absorption of these important surroundings; and as they become absorbed, its encroachments are continued and accelerated. In some constitutions this process goes on with little or no annoyance to the patient; while in others, irritation, inflammation, and even suppuration of the gums occur; and thus their destruction is effected in a twofold manner. This irritation and inflammation may extend to the mucous membrane, and involve all the adjacent parts. The dental periosteum, will usually become implicated in the difficulty; periostitis will ensue, and often suppuration, thus breaking up the attachments of the teeth even before the surroundings are removed.

The alveolus, too, becomes diseased, and in some instances its death and exfoliation result. Salivary calculus, however, never induces caries of the teeth, nor even favors it; except by inducing disease in the surrounding parts. On the contrary, we frequently meet with instances of decay entirely arrested by a deposit of tartar in the cavity.

Persons of all ages are subject to this affection; those past middle life being most so, and those advanced in years sometimes having teeth nearly covered with tartar. Occasionally to such an extent

Fig. 1.

do the roots become invested with it that the teeth drop from the sockets. There are some constitutions whose diathesis is favorable to a deposition of salivary calculus through life. Others, again, will be entirely exempt from it till some peculiar constitutional change intervenes, when it will begin to be rapidly eliminated.

Method of removing it.—The removal of salivary calculus is an operation that does not involve a great

amount of skill, but, with suitable appliances, is easily performed. There are two methods of effecting it; the one, that of scaling and scraping, and the other, that of decomposing the deposit by the application of an acid. The former is always to be preferred; for, in the latter, the chemical action of the acid does not stop with a decomposition of the deposit, but, by the same affinity, and nearly as readily attacks the tooth itself. For the successful accomplishment of the operation, instruments of various forms and curves will be necessary, adapted and adjusted to the various shapes and situations of the surfaces to be operated upon. The most common forms are represented in the following figure. The blade of the instrument should be applied at a slightly obtuse angle with the surface of the tooth, just beyond

Fig. 2.



the edge of the deposit next the gum, and thus slid under the tartar, scaling it off to the point, in such a manner as not to roughen or abrade the enamel. De-

posits of this substance on proximal surfaces of the teeth are to be carefully observed, and removed with instruments of attenuated blades. When the thick incrustations have been thus removed, the surface should then be gently scraped, so as entirely to clean off all remaining portions, and afterward thoroughly polished with fine pumice, or Arkansas or rotten-stone, and finished by burnishing. During the operation, a frequent employment of the toothbrush with water will be required, to cleanse the mouth of the detached deposits and the increased secretions; and, in general, the completion of the process will occupy more than one sitting. Since this deposit often extends beneath the free margin of the gum, much care is necessary to see that it all be removed.

GREEN TARTAR.

This deposit has been so referred to by writers, as to convey the impression that it is of the same generic character as salivary calculus. Such a misapprehension is hardly pardonable. The teeth of young persons only are subject to this affection, it being often found on those of children three or four years old; appears on the labial surfaces of the superior front teeth, and in largest quantity near the margin of the gum. It is seldom seen on the inferior

teeth, and only on the anterior surfaces of the superior. The color of this deposit varies from a light brown to very dark, inclining to green. Wherever it attaches, the surfaces of the teeth are abraded, and when it is of long standing, the entire enamel beneath it is destroyed, and the dentine is gradually involved in the dissolution. This effect upon the teeth is not produced by the coloring matter observed upon them, but by an acid in combination with this material before it is deposited. The stain is a precipitate from this compound, and the acid, leaving this, combines with the calcareous ingredients of the teeth, to their detriment as above; but the precipitate is entirely innocent.

Its Origin.—Green tartar, or green stain, doubtless has its origin in the mucus, when this is in a particular acid condition. That it does not proceed from the saliva is proved by the fact that it is never found where there is a free flow of saliva, or where it has free access; but the point of its deposit is where the saliva is least frequently present, being most abundant in cases in which there is a large relative amount of mucus, and this in a very acid condition. But the query might arise here, if the mucus of the mouth were wholly in that condition, why would not the teeth suffer from it elsewhere. Because, on the masticating surfaces of the teeth, the friction of the

food will prevent it, and on the inner surfaces, *the* friction of the tongue; besides, wherever there is *a* free flow of saliva, this will have a counteracting effect. Decay goes on very rapidly, after it has once commenced, upon teeth affected by this deposit.

There are points of dissimilarity between this *green tartar* or *stain* and salivary calculus, that it may be well to notice. The latter is from the saliva; the former from the mucus; and hence the one exists where there is an abundant flow of saliva, and the other where the relative quantity of this is small. The calculus is deposited when the saliva is in an alkaline condition; the stain, when the mucus is very acid. The former is deposited in large quantities and thick incrustations, and upon the surfaces of the teeth, and is easily removed without detriment to their substance; whereas the latter is a thin film, barely sufficient to stain the surface, and yet it enters into the tooth-substance itself, and cannot be removed without detaching some portion of the tooth with it. The one seems rather preventive of caries, which does not occur beneath it; but the other is highly promotive of decay. With these marked features of difference, it is surprising that the two should ever have been confounded, since it is so important that the distinctive character of each be understood, in order to its correct treatment.

Treatment.—In order to a perfect and final remedy

for green stain, therapeutic treatment must be combined with the operative; but only the latter will be here described, which has for its object the removal of the deposit, and the rendering of the eroded surface smooth and polished. There are two or three methods of accomplishing this object. When the erosion is but slight, it will be effected with Arkansas-stone, or pulverized pumice and water applied with a wooden polisher of the proper form till the stain disappears, and with the subsequent use of the burnisher with a solution of soap. But when the erosion is too extensive to be thus reduced, it must be cut down with a file, and then finished with stone and burnisher, as before. And when the erosion is extreme, a cutting-instrument must precede the file.

IRREGULARITY.

By this term we imply those variations from a beautiful and natural position, in which the teeth are so frequently found. The principal cause of irregularity is a disproportion between the actual size of the arch, and the size required for the accommodation of the teeth. When this disproportion exists, the teeth which are first erupted, occupy very nearly their proper position; but those which come in afterward, are more or less disarranged, in proportion to the pre-

occupation of the space. There are cases in which the roots of the temporary teeth are not absorbed, and the permanent teeth are erupted out of their true position, even when there is room enough for them were the former removed. Irregularity is mainly confined to the front teeth, and consists in either an inward or an outward inclination, and, in some instances, both. Sometimes the incisors are turned round in the socket, so that the edge stands at a very considerable angle with the proper position.

The upper teeth are oftener materially disarranged than the lower, though the latter frequently exhibit some irregularity in front, in consequence of a crowded condition. The teeth most liable to be out of position are the cuspidate. These, of the teeth of replacement, are the last in their eruption; and it often occurs that the arch is previously well-nigh occupied; in which case they are thrown outward. When there is any irregularity of the bicuspid, it is that of an inward inclination. The first and second molars are very seldom out of proper position. The third molars, however, for want of room, are sometimes thrown out toward the cheek, or even prevented from coming out at all in any direction.

Effects.—In all cases, irregularity is favorable to decay. It is even maintained by some that the organic structure of irregular teeth is less perfect than that

of regular, because the former are impeded in their eruption, and thus impaired. But this, to say the least, is questionable; for it will be remembered that the crowns of the teeth are formed and ossified before they can be much affected by a crowded state; and it is hardly probable that they could be materially modified in their structure after this period. The crowns of the teeth are rarely if ever deformed by a crowded condition. The principal cause of the liability of irregular teeth to decay, is the facility they furnish for the lodgment of foreign substances about them, and the difficulty they present to its removal. And, again, in irregular teeth, parts are approximated that nature did not intend should be brought together. Irregularity impairs the speech, impedes the mastication, and often distorts the countenance and deforms the features.

ATROPHY.

This affection is characterized by defective spots in the enamel, white, chalk-like—which scarcely ever penetrate the dentine. In these spots there is little or nothing of that organic structure exhibited by well formed enamel. They are in all cases quite small, but vary greatly in number. They are often found arranged in transverse rows across the tooth affected.

The superior incisors are most frequently found with atrophy, though the bicuspid and molars sometimes exhibit it. The front upper teeth are attacked by it only on the anterior surfaces.

Instead of the spots we sometimes find pits, or indentations, into or through the enamel, which occasionally run together, so as ultimately to form transverse grooves of considerable extent upon the teeth. In many cases, where on the eruption of the teeth the spots only are presented, the organs are not injured, except in appearance, the spots retaining the smooth, enamel-like surface during life. In other cases, the spot is of such a soft, friable texture, that it early crumbles out, leaving the little pits above referred to. These indentations, however, sometimes exist at the first appearance of the tooth, but more frequently afterward, being formed by the disintegration of the defective portion.

Atrophy usually occurs on teeth of good structure, short, thick crowns, and rather yellowish color. The long, thin, white tooth, of imperfect organization and insufficient density, seldom or never presents an atrophied condition.

The Cause.—It may be difficult to point out the precise cause of this affection, but some facts in regard to it are very obvious. There is, in every case, an obstruction in the development of the enamel at

the point of defect, and at the time of its origination. In some cases, doubtless, there are a deficient amount and an inferior quality of the material elaborated for the upbuilding of the structure; and this is probably the case when the pits exist at the eruption of the teeth. In other cases, the requisite quantity of material may be elaborated, and yet the vital energy be insufficient to organize it, as in the case of the spots referred to. The latter condition is more frequent than the former, as is evidenced by the more frequent appearance of the spots than of the pits. We are led to infer, then, that the origin of this affection is for the most part constitutional, and not local. There are commonly found traces of it on all the teeth whose enamel was in process of formation at the time of the interruption.

Any general disturbance, such as to interrupt the assimilative process, would be detrimental to the perfect formation of the tooth. Again, some affections may materially affect the organizing power of the system, without interfering with the assimilative power. Any disease that should interrupt the functions of the digestive apparatus, would be prejudicial to the process of assimilation; whilst other diseases, such, for instance, as those of a febrile character, would diminish the vital power, and consequently the ability to build up organic structures, without

INTRODUCTION.

... in any special manner the process of ... These things are referred to here for the purpose of showing under what circumstances ... of the teeth may occur.

... In the best formed teeth, there are no ... results from atrophy, other than its de- ... from their beauty. The spots are unsightly, ... when the pits are present, they become dark, ... sometimes black, from deposit; which, by ordi- ... means, is difficult of removal. In teeth of infe- ... structure, decay often supervenes in these pits, ... extending thence, involves the other parts; and ... that will affect the tooth-substance, will ... spots in a greater degree.

EXOSTOSIS.

... critically defined, implies *outgrowth from* ... as applied to the bones generally, and ... to the teeth, it probably conveys the idea ... *from the bone*. The affection thus denomi- ... common to all the bones; some, however, ... more frequently attacked by it than others. ... upon the roots of the teeth, but is never ... developed where there is no periosteum. The man- ... of its deposit is not uniform; but it is commonly ... in an enlargement on the point of the root, or from

the point some distance toward, and occasionally all the way to, the neck of the tooth. In some cases, it extends entirely round the root, and in others, is confined to one side. It sometimes results in such an enlargement of the root, especially if it is near the point, as to render the tooth very difficult of removal. When it is bulb-form, the entire attachment of the tooth may be broken up, so as to allow this to rotate in the socket, and yet the tooth be very difficult to remove; indeed, in some instances, impossible, without cutting away a portion of the process.

The density of the deposit is usually greater than that of the root on which it is found; though in this respect there is considerable variation: in a few instances we have found it softer than the root proper. The surrounding parts are absorbed for its accommodation. The color of the substance is slightly yellow, not differing much from that of the root itself; and frequently it exhibits a semitranslucent appearance. The rate of its formation varies considerably, sometimes increasing so rapidly as to occasion much difficulty, and at other times seeming to advance very slowly; and frequently it is arrested altogether. Roots are often found affected with exostosis, that have been dead and crownless for a number of years, and yet have never, so far as known, given any trouble

because of the affection; and teeth perfectly healed in other respects may be thus affected.

Its Effects.—It always increases the difficulty of removing the tooth, either by enlargement of the point of the fang, or by deposit upon one side of it, causing it to curve; in which latter case the difficulty is all the greater, from the impossibility of determining the direction of the curve. It sometimes produces a diseased condition of the surrounding parts—in some instances chronic inflammation—that may continue as long as the tooth remains. Nervous affections often result from exostosis, either through irritation caused by pressure on the nerve, or through the diseased condition of the surrounding parts. The floor of the antrum is sometimes absorbed away, in consequence of the enlargement of the point of the fang; and then disease of the lining membrane of that cavity may occur.

The Cause.—The cause of this affection is not well understood. Though much light has been thrown upon it by the researches upon the reproduction of bone, and especially so far as the function of the periosteum is concerned. It is most probably deposited by the periosteum when this is in an abnormal condition; but what peculiar condition, it is not clearly ascertained, though some have supposed it to be inflammation. It is patent, however, that something more than

a state of simple inflammation exists; for there is inflammation in numerous instances without this deposit. Again, in all cases where there is periostitis, that state is definitely indicated by percussion upon the affected tooth: indeed, in the occlusion of the jaws, pain is usually experienced. Yet there are found many teeth whose roots are subjects of this deposit, that have never given any indications, either by pain or otherwise, of a diseased condition.

This subject is one in which there is room, at least so far as dentists are concerned, for extensive observation.

DENUDING.

This consists in a wasting away of the enamel of the anterior teeth, from the points toward the necks. The affection, however, is of too rare occurrence to demand extended consideration. The color of the enamel is not changed by this process, nor is its natural polish impaired by any abrasion. The dentine, on becoming exposed by this removal of its natural protection or covering, is perfectly smooth, but of a yellowish cast, in some cases inclining to brown. When the enamel is removed, there seems to be a cessation of the destructive process; for the crowns of such teeth will, in many instances, endure for a

long time—indeed, till they are worn down by the friction in mastication.

This wasting process usually begins at the points of the teeth, and proceeds toward the necks, on all sides, till the enamel is entirely destroyed. Sometimes, however, it commences on their labial surfaces; this is particularly the case with the superior anterior, but very seldom with the inferior teeth. The affection, however, attacks the inferior more frequently than the superior teeth; yet it is found assailing both with about equal energy.

The cause of the disease is not well understood, though it is generally conceded to be the operation of an acid contained in the mucus. Doubtless, the agent producing the affection is contained in the mucus; for it usually occurs where there is a large relative amount of this secretion; but that it is an agent of a very decided acid character, we are not prepared to affirm. Decay of the teeth does not seem to progress with greater rapidity while this affection exists, than at other times; and again, the enamel does not present the roughened, abraded appearance we find resulting from the operation of any ordinary agent. With these apparently incongruous facts, it is rather difficult to arrive at a definite conclusion as to the precise manner in which this condition is produced, or the exact character of the agent instrumental in its production.

CHEMICAL ABRASION.

This consists in a gradual destruction of the entire substance of the crown of the tooth—the enamel and the dentine. It is an affection of comparatively rare occurrence. It assails the superior more often than the inferior teeth, though both are subject to it. It begins upon the points of the central incisors, wasting them away most rapidly at the median line, from which it progresses each way, involving the lateral incisors, cuspids, and sometimes the bicuspid, so that a curved line is presented by the edges of the teeth, of greater or less inclination, according to the rapidity of the process. When the superior teeth only are affected, the opening between the ends of the upper and of the lower front teeth, when closed, is a semi-ellipsis. If the inferior teeth are affected, as is sometimes the case, then the opening will be an ellipsis.

In the case of Mr. G., the affection had been in process about two years and a half; the wasting away extended to the first bicuspid both above and below; and when the jaws were closed, the ends of the upper and of the lower central teeth were about one third of an inch asunder, and the opening was of the elliptical form. It was a mystery to him. Two years and a half before, his anterior teeth shut close together

on the ends. He had not used them in the mastication of his food, for his molar teeth were all good, and sufficient for this purpose; and moreover it had been impossible for him to use them in mastication, since he could not bring them together; and he had not been in the habit of putting any hard substance between them.

The Cause.—The cause of this affection, like that of denuding, is not well understood. It is supposed, however, to be induced by an acid contained in the mucus. If this supposition is correct, it must be some acid with whose nature we are but little, if at all, acquainted; or, if any ordinary acid, it certainly must be modified by very peculiar circumstances, so that it effects a solution of both the animal and earthy constituents. The surface upon which it acts is always perfectly smooth and polished, never presenting that roughened and abraded appearance caused by the action of any ordinary acid upon enamel or dentine. And again, if this affection results from the operation of an acid in the mucus, why does not this acid, to some extent at least, affect the teeth at other points? Such is not the fact; and caries that has previously commenced at other points on the teeth, does not progress more rapidly during the existence of this disease, than before; but it certainly would, if there were a large quantity of acid in the mucus.

It has been supposed that the mucous follicles of that part of the tongue which comes in contact with the teeth at the affected part, are the agents that produce the disease. Of this, however, there is not evidence sufficient to warrant an adoption of the theory. The cupping of the molars and bicusps bears strong indications of being an analogous process, and yet no such influence can exist for its accomplishment. We have no theory on this subject to present, regarding it as still an open field for investigation. There can be little doubt, however, that the cause of denuding, of chemical abrasion, and of cupping, has its origin in the constitution, is not merely local, and may be removed, and the affection arrested by constitutional treatment.

NECROSIS OF THE TEETH.

By this term is understood the death of the part affected. It has been remarked that the condition is similar to mortification in the soft parts of the system. But in the latter there occurs a change of structure; whereas, in the bones, and particularly in the teeth, there is not necessarily any structural change consequent on the loss of vitality. The teeth have their organic connection with the surrounding parts by the external and the internal periosteum

and the pulp; their crowns depend chiefly for vitality upon the internal organism, as is evident from the total loss of sensibility in them immediately after the destruction of the pulp.

Necrosis of the teeth differs from that of the other bones in some particulars, one of the most obvious of which is, that in the former there is no exfoliation, the living structure not having the power to throw off the dead or necrosed portion. Again, a dead part in contact with the living, does not materially affect it. The roots of the teeth depending for their vitality upon both their internal and their external connections, the former of these connections may be destroyed, without materially affecting the latter. Thus, a tooth may be partially necrosed,—that is, vital in one part and dead in another,—without immediate injury to the living portion, and without separation of the living from the dead. It is a happy provision that the analogy between the teeth and the other bones does not, in this respect, obtain; for if it did, we should find the crowns of the teeth separated from the roots in all cases, immediately after the death of the pulp.

There results but little change of color to the teeth from necrosis, unless coloring matter is absorbed by the dentine from the decomposed pulp; though of course the lifelike lustre and appearance of the

living teeth are not present. Total necrosis destroys the entire organic connection of the teeth with the surrounding parts; in which case they are immediately expelled from their sockets as useless.

Causes.—Caries is a very common cause of necrosis, especially the partial form of it to which reference is made above. Protracted fever, or diseases of any kind that diminish the vitality of the constitution, will in a corresponding degree diminish that of the teeth, and sometimes destroy it entirely. Excessive medication, especially with mercurials, will sometimes produce partial, and occasionally total necrosis, as will also sometimes blows or violent shocks, when these are not sufficient to displace the teeth. Great and sudden changes of temperature have been reckoned causes of this affection; but it may well be doubted whether they are adequate, without the concurrence of other influences.

CHAPTER II.

CARIES OF THE TEETH.

NOTWITHSTANDING the teeth are so important in the human economy, having functions so various and so extensive to perform, they are greatly neglected in most instances, and, in many subjected to positive violence; as, for example, in crushing or biting hard substances, sustaining weights, and suffering severe percussion, sudden extremes of temperature, bungling dental operations, etc. Very few give that attention to these organs, which is requisite to preserve them from injurious influences; and, owing to artificial modes of life, and consequent impairment of health, this is often difficult to do. Indeed, these influences are frequently not known, and the causes of disease in the teeth not explored.

Such is the truth, to some extent, in regard to caries; though this affection is more generally a result of conditions well understood. The dentine is affected more frequently by caries than by any other form of disease. It is both frequent in occurrence and fatal in tendency. Scarcely any that have at-

tained maturity, are exempt from its ravages. It is a disease which the vital forces, owing to the nature of the tissue, can but feebly withstand, at least with far less efficiency than in more highly organized structures; and the restorative process is wholly inoperative here. Some maintain that softened dentine does in many cases regain its normal density; but this cannot be, unless it retains its vitality. But any agent possessed of sufficient energy to decompose the dentine, will destroy its vitality. What is that decomposition? Either a lack of vital power to maintain the integrity of the organic structure, or the action of some agent having an affinity for a certain part of the dentine more potent than that vital power. In either case, the vitality is destroyed. In an organized structure, removal of one of its essential constituents occasions a loss of vitality.

Caries usually makes its first attack upon the dentine, and progresses most rapidly in the direction of the tubuli. There are variations from this course; as, for example, in the large superficial caries on the labial surfaces of the superior incisors. In many cases, too, it advances immediately beneath the enamel. Portions of the dentine imperfectly protected by the enamel, on account either of an injured condition or of an imperfect formation of the latter, are liable to be attacked by this disease; and points that,

by their location or any other unfavorable circumstance, retain injurious agents in contact with the tooth, are very subject to decay.

The attack and progress of caries are modified by the constitution of the teeth. These may be defective either originally or accidentally. Original defectiveness would extend to all the teeth of the same individual, whilst accidental might exist only as to some of the teeth in the same mouth, and these only at particular points. Such conditions are peculiarly favorable for the attack of caries. When the whole crown of the tooth is imperfectly organized, the decay will advance with uniform rapidity, till the whole is destroyed. But when it is only portions of the tooth, the caries, after a time, becomes retarded in its progress, and in some cases checked altogether.

Among the circumstances which modify the progress of this disease, are, a change of the condition or character of the agencies producing it, and an increase or a diminution of the amount of such agencies. The progress of caries will also be governed somewhat by the age of the person whose teeth it attacks, and by the peculiar constitution of the organs themselves: for, in regard to constitution, these present an almost infinite variety, the relative proportions of their constituents being exceedingly various, even in persons of the same age, and con-

tinually varying in the same person at different ages. There is a constant change going on, the calcareous elements increasing, and the animal decreasing. But a proper relative amount of elements may be elaborated, and yet a defective organization exist. This condition arises from defective organizing power, or from a failure in arrangement and combination of the materials; and is dependent entirely on accidental causes. In vital energy, indeed, the teeth exhibit great diversity; and this corresponds with, and to some extent depends upon, the vital energy of the general constitution. Dead dentine is decomposed more readily than living; and hence the conclusion that vitality resists caries, and that this resistance corresponds with the vigor of the vitality.

The points most frequently attacked by caries, are the proximal surfaces of the teeth, the indentations and fissures on the masticating surfaces of the molars and bicuspid, the longitudinal depressions on the buccal and palatal walls of the molars, and the necks of the teeth at the termination of the enamel. On the proximal surfaces, the enamel is thinner than elsewhere; and the situation is peculiarly favorable for the accumulation and retention of injurious agents. The union of the enamel in the fissures and indentations of the crowns of the molars, is often imperfect; and thus there is a way of entrance for vitiated fluids

to the dentine. Decay is found at the terminations or intersections of these fissures earlier than at any intermediate points. The indentations, or grooves, on the sides of the teeth, are usually attacked by caries at that point next to the neck. Less frequently, the disorder is exhibited at the neck, just beneath the border of the enamel, under which it burrows with a transverse extension.

The order in which the elements are removed, is governed by the nature of the agent which effects the decomposition; and this is usually one having an affinity for the calcareous elements strong enough to destroy the texture of the dentine, and remove the earthy portion. Those acids which have an affinity for the lime of the dentine, produce its decomposition in this manner. When the decay is thus caused, the portion remaining in the cavity is soft, and approximates the gelatinous condition as the calcareous material is abstracted. Agents of a different character, too, often produce decay. Alkalies will act upon the animal portion of the dentine, and remove it; and in caries thus produced, the residue is friable and chalk-like.

In other cases the constituents are simultaneously removed. Nitric acid will cause an entire breaking-up of both the earthy and the animal constituents.

The dentine outside of the decay may be in an inflamed and irritable condition, so that contact with the

decayed portion will produce pain: and thus we may be led falsely to conclude that the softened dentine is sensitive; and, indeed, it is maintained that in some cases the partially decomposed dentine is so, on the supposition that a small portion of the calcareous elements may be removed, and yet the vitality of the part, not be destroyed.

The progress of caries is far more rapid in the crowns of the teeth than in the roots, for the reason that the former are more exposed to the influences of external injuries. It is true that the crowns are covered by enamel, which is designed to shield the dentine from injury, but which is often defective, and on which are accumulated agents that it can not resist, even when it is perfect; so that the enamel itself is sometimes decomposed. The roots, too, possess a higher degree of vitality than the crowns, and their ability to resist the encroachments of decay is correspondingly greater; and hence we often find the roots of teeth solid and free from decay, the crowns of which have been removed by rapid decomposition. Injurious substances are sometimes pressed into contact with the dentine, through defects in the enamel, or under its projections, and there retained till their mischievous effect is produced.

It is maintained by some writers that caries is contagious. Dr. Koecker was of this opinion. The

question, then, is, whether there is any property in the decayed dentine of one tooth, capable of producing the same condition in the healthy dentine of another. The residue of abnormal dentine in the soft decay, consists of the animal elements and a small portion of earthy material; and in decay in which the gelatinous constituent is abstracted, the remainder is chalk-like, consisting mainly of phosphate of lime. In neither of these is there anything that can possibly operate on the healthy dentine. There is one thing here, however, that is worthy of remark, and that has perhaps led to the mistaken notion that caries is contagious: decayed dentine will absorb and retain fluids that injuriously affect sound dentine; and when the decay is on the proximal portion, two teeth are subject to the same exciting cause. But it is seldom that two teeth thus situated are both in the same stage of decay; a fact principally attributable to the difference in their constitution. The decay of the teeth in pairs has also been adduced as evidence of the contagious character of the disease. This, however, results from the fact that the pairs are formed at the same time; are subject to the same influences in their formation, and hence are constituted alike; and if one of the pair is defective, the other will be in a like condition. When there is a vitiation of the saliva or mucus, they will be similarly affected. In no common acceptation of the

term contagious, can it be applied to caries of the teeth.

The color of caries is exceedingly various, from that of healthy dentine, through every intermediate shade, to jet black. The rate of the progress is indicated by the color of the decay, being slower as this is darker, so that when the decay becomes almost stationary, the affected portion is usually black. The degrees of color are differently enumerated by different writers; as, by Koecker five, by others seven, and so on. Three, however, are sufficient for our purpose: white, brown, and black. The sensitiveness of the dentine is greatest in teeth affected by the white decay, and usually decreases as the color darkens; though there are exceptions to this rule; for occasionally we find teeth affected by dark decay, that are quite sensitive. The light-colored decay is more difficult to arrest than the dark. In many cases of the former, filling seems hardly to retard its progress; whereas, in the latter, by proper filling, the advance of the decay may be checked altogether. The cause of the dark color of caries is not perfectly understood; but is probably owing to the carbonization of the animal portion.

The opinion is entertained by some, that this dark material protects the dentine from the influence of injurious agents. But this is most probably not correct, at least to any perceivable extent. If the

deposit does thus serve as a protection, the removal of the discolored portion would subject the dentine to a renewed attack of caries, which experience assures us it does not do, but that after some time it assumes the dark hue again. Those who maintain this opinion, refer, in support of it, to the fact that a deposit of oxyd of silver being made upon a decay of light color, by the use of nitrate of silver, the progress of the decay is thereby retarded. This retardal, however, is effected more probably by a change in the character of the decay, than by any protection afforded by the coating of oxyd of silver.

Some sensitiveness commonly accompanies caries. It does not often amount to pain, but is rather a sense of uneasiness; yet from change of temperature or contact of acids or hard substances, intense pain may be produced. Dr. Koecker remarks that caries is most tender in its first stages; and Dr. Cone, that when a tooth is attacked by it, the sensitiveness is increased. The surface of the dentine, or that part united to the enamel, is susceptible of the most acute sensitiveness, this being on the periphery of the vital force. When there is inflammation of the dentine, intense pain may be produced by the contact of an instrument, in a cavity of decay, at the line of union of the dentine with the enamel, and very little sensitiveness be present elsewhere in the cavity.

CAUSES OF CARIES.

The causes of caries of the teeth may be considered under two general divisions—predisposing and exciting. Of the former some are original, others accidental. The original development of the constitution may be defective, either from original or from accidental defect in the parent; but more certainly from the former. Constitutional characteristics are transmissible, and a defect is as surely hereditary as anything else. In the fetus, during gestation, there may have originated germs from which perfect organs can never be developed, and these germs may be more or less defective according to the constitutional condition of the mother, or according to accidental conditions to which she may be subject, and which may seriously affect the fetus. After birth, too, the child is exposed to injurious impressions, which will, to a greater or less degree, render the development defective; as imperfect nourishment and the diseases and functional derangements peculiar to childhood. A diseased condition, or functional derangement, will interrupt the proper elimination and perfect upbuilding of the materials necessary for the perfect structure; and indeed anything that will disturb the equilibrium of action in the system, may be detrimental to the teeth.

In some instances the teeth will exhibit the peculiarities of the mother, and in others, those of the father; while sometimes they simulate those of both parents; and when the parental imprint is thus found stamped on the teeth, it will also be found that those of the same class decay at the same points and at about the same age as in the parent. In such cases the defect is manifestly hereditary; it cannot be accidental: the coincidences thus constantly occurring preclude any other conclusion. Hereditary taint, then, may be regarded as a predisposing cause of caries.

Impaired vitality is another predisposing cause; and not only impaired vitality of the teeth and contiguous parts, but also that of the general system. Indeed, the vital vigor of the teeth depends upon that of the general system, and, when there is no local adverse influence at work, corresponds with it; so that when the general system is in the most healthy condition, the teeth possess the greatest power of resistance to deleterious agencies. This resisting power is, at best, comparatively feeble; but its feebleness is, to some extent, compensated by the peculiar structure of the teeth, which are less liable to decomposition than any other part of the human body. Yet the integrity of these organs depends much on the maintenance of a healthy vitality, and this on that of the general system. A dead tooth will decay far more

rapidly than a living one in similar circumstances; and hence the conclusion that vitality resists injurious agents, and that the resistance will be in proportion to the vitality.

All febrile conditions promote and facilitate decay, and frequently in two ways: by diminishing the general vitality, and by changing the secretions of the mouth so that these act injuriously upon the teeth. Accompanying such conditions, there is generally inflammation of the dentine; and in such cases, this always partakes of the general disorder so as to become very susceptible to injury. All diseases, indeed, that impair the vitality and change the secretions, may be considered predisposing causes of decay, and some even more; dyspepsia, for instance, being not only predisposing, but also exciting, since it prepares in the stomach an acid that is almost continually thrown upon the teeth, and that acts upon them with great energy. Residence in miasmatic regions, is also a predisposing cause, inducing unfavorable conditions.

Diminished vitality may result either from constitutional or from local causes. These latter are such as produce an irritable or diseased condition of the contiguous parts, or an abnormal condition of the dentine, without the power to effect its decomposition. Local causes of a diminution of vitality are not in

their character so formidable, and not so difficult to control, as those which are constitutional.

Many medicinal agents are regarded as predisposing causes of caries ; and among these, mercurials occupy a prominent place. They operate by vitiating the secretions of the mouth, and producing an abnormal condition of the periosteum about the fangs of teeth, the mucous follicles, and the salivary glands. Some entertain the opinion that the abnormal action of the absorbents, induced by mercurials, predisposes to decay.

Dental operations performed at an improper time and in an improper manner, may be reckoned among the predisposing causes of caries. The vitality of the teeth may be thus impaired, or a diseased condition established, or the part operated upon may be permitted to remain rough, so that foreign substances will be retained, and, becoming vitiated, produce a deleterious effect. Often, from an improper use of the file, extensive inflammation of the dentine supervenes, which is sometimes followed by death of the tooth, and by disease of the contiguous parts. Artificial substitutes imperfectly adapted, are, in many instances, the occasion of caries ; not that clasps or the edges of the plate tend directly to injure the tooth, but the agencies superinduced by them do,

... ..

... .. material used is not of the

... .. mastication induces a
... .. both by favoring the
... .. upon the teeth and by with-
... .. normal exercise. Tartar and
... .. are much more rapidly
... .. are idle.

... .. and impunity, undergo great and
... .. temperature, or even such vari-
... .. by the surrounding parts.
... .. of the dentine may be induced,
... .. the teeth diminished. And in
... .. of the enamel may occur, and
... .. that will facilitate decay.

... .. CAUSES OF CARIES.

... .. predisposition to caries, any of t
... .. with more effect. Well organiz
... .. health and vitality, withsta
... .. is less favorable circumstances, d
... .. a very short time. The immedi
... .. the action of agents chemically u
... .. I do not here proposed to enter upon
... .. the manner in which these var
... .. that would open up a vast

sidered that the teeth, in many cases, are not equally well organized in all their parts ; that some parts are not so well protected as others ; and that between the teeth there is room for the retention of saliva and foreign substances, which there combine their influence upon them. In cases in which there is a great quantity of viscid saliva constantly flowing, the teeth decay very rapidly. The decay is of a light color ; so light, indeed, that, in many instances, it is difficult to distinguish it, by this, from undecomposed dentine -

The gastric fluid often becomes deranged by irritation or disease of the stomach, so that the function of the latter is very imperfectly performed, and fermentation of the food occurs, evolving agents that injuriously affect the teeth. In dyspepsia, such agents are often brought in contact with the teeth by eructation and vomiting; and the diseased gastric fluid, which contains a large proportion of hydrochloric acid, is also thus brought in contact with them, acting upon them with great violence. After food commingled with this secretion is ejected from the stomach, the tooth will be found eroded over all their surfaces. Dyspeptics will appreciate this remark. In such cases, if the teeth are not of superior organization, they are destroyed in a short time. Their surfaces thus roughened, afford a lodgment for foreign substances on all parts.

There are acids taken with the food that act directly upon the teeth; as acetic acid, or vinegar— Professor Westcot says: “Acetic and citric acids so corroded the enamel in forty-eight hours, that much of it was easily removed with the finger-nail.” And “Malic acid, or the acid of apples, in its concentrated state, also acts promptly upon the teeth.” Now, these acids, in the use of many kinds of food, are brought into frequent contact with the teeth. In the manufacture of vinegar, sulphuric acid is often employed; so that in this article of food we have that acid either alone or combined with the acetic, the former acting with greater energy upon the teeth than the latter. Acetic acid also facilitates the fermentation of food retained in the mouth, and thus reproduces itself in abundance.

After eating apples that contain a great amount of malic acid, the teeth will be found corroded over all their surfaces. This acid, as well as the others, affects the enamel somewhat, and when the latter is very thin, though it may not be all removed from any particular point, yet its integrity will be destroyed, so as to be readily fractured, thus admitting injurious agents to contact with the dentine, which is much more susceptible of injury from acids than the enamel: points imperfectly protected by this are violently attacked by acetic, malic, and sulphuric acids. In decayed

measure, for in most instances the fluid comes in contact with all parts of the mouth. A subsequent rinsing of the mouth with water effects only a dilution, not an entire removal of the acid. In order wholly to counteract their injurious influence upon the teeth, an alkaline solution should be used after the administration of such medicines.

Galvanic action is a cause of decay of the teeth, only so far as it is a means of decomposing compounds in the mouth, and the elements of which, according to the laws of affinity, form other compounds, prejudicial to the teeth. The elements hydrogen, nitrogen, and oxygen, may thus be set free from animal and vegetable substances, when they will at once seek other elements with which to combine; and the character of the combinations will be determined by the nature of the elements, and by the attendant circumstances. These compounds will frequently be of an acid character.

Such an arrangement may exist as will maintain a constant galvanic action, whose legitimate effects will be as constant upon the teeth; and this ceaseless process cannot but make its mark. It is a favorable arrangement for galvanic action when there are two or three kinds of metals in the mouth at once, particularly if these are such as differ in their affinities for oxygen, and in their electric conditions. In some

cases three or four kinds of metals are employed in filling teeth of the same mouth; in some, fillings of one metal and a plate of another; and in others, plates of so low a carat are used that they oxydize rapidly in the mouth, without the aid of any other metal.

COMPARATIVE LIABILITY TO DECAY.

All classes of teeth are not alike liable to decay. Their difference in this respect may arise from a dissimilarity in their organic structure, the best organized being the most capable of resisting disease; or from a concentration of the destructive agency upon the tooth first affected. The first molars are much more liable to decay than any other teeth, since they are less perfectly developed than those formed at a later period of life. They are the first permanent teeth erupted, and are subjected to all the irritating conditions consequent on the removal of the temporary, and the development and eruption of the permanent teeth. But these conditions, in many cases, produce no apparent injury upon them, they maintaining their integrity till all the other permanent teeth appear, and then decaying earlier than any others. In such cases, the decay is a result of influences more potent than those occurring on the eruption of the other teeth.

After the first, the second molars are most subject

to caries; and after these the second bicuspid. The latter two classes doubtless are so subject, more from the facility they afford to the lodgment of deleterious substances, than from a relatively imperfect organization. Besides, from six to fifteen years of age, the teeth are less appreciated and less cared for than at a later period of life. The next most liable to decay are the third molars. Then follow in order the first bicuspid, the lateral incisors, the central incisors, and the cuspids. Below are appended, in tabular form, one thousand cases of decayed teeth, as observed under ordinary circumstances, exhibiting the number and per cent. of these in each class :—

26, or $2\frac{1}{2}$ per cent.,	in central incisors.
38, or $3\frac{1}{2}$ “	in lateral incisors.
24, or $2\frac{1}{4}$ “	in canines.
87, or $8\frac{1}{2}$ “	in first bicuspid.
134, or $13\frac{1}{2}$ “	in second bicuspid.
370, or 37 “	in first molars.
218, or $22\frac{1}{2}$ “	in second molars.
102, or $10\frac{1}{2}$ “	in third molars.

Of these, a large proportion were removed for relief from disease originating in caries of the dental tissue. In general, the superior teeth are liable to decay earlier and more rapidly than the inferior.

CONSEQUENCES OF CARIES.

It is here proposed to refer only to some of the more common results of this affection, one of the most obvious of which is the exposure of the pulp of the tooth; on which exposure, disease ensues, and finally death. During this diseased condition of the pulp, there occurs that very peculiar sensation commonly denominated toothache. As well as the destruction of the pulp, the entire destruction of the crown of the tooth is the inevitable consequence of caries, unless arrested in its progress. After the destruction of the pulp and the lining membrane, the external periosteum in many cases becomes involved, the affection being but an extension of that which destroyed the internal periosteum. Inflammation and suppuration are of common occurrence, by which a discharge is established from between the margin of the gum and the neck of the tooth, or through a fistulous opening in the process and the gum, as is the case when an abscess is formed at the point of a root.

A diseased condition of the alveolar process is, in many instances, produced by diseased and dead teeth; necrosis and exfoliation of considerable portions being sometimes the result. Indeed extensive caries of

the jaw is occasionally thus produced. Disease of the antrum, too, is very generally induced or greatly aggravated by the same cause. Tumors, sometimes of a malignant character, connected either with the bony or with the soft parts, not unfrequently spring from this source, particularly in constitutions of a cancerous diathesis. Great nervous derangement may result, either in whole or in part, from decayed teeth, as does very frequently facial neuralgia, which is sometimes confined to a single nerve-branch in the immediate vicinity of the irritating cause, sometimes ramified over the whole side of the face and head, and occasionally spread much farther, so as even to implicate the shoulder and the arm. Neuralgia of these, extending down to the hand, is often found to be instantly relieved by extraction of a diseased tooth; and any operator of much observation can call to mind numerous instances in which facial neuralgia has been thus relieved or wholly cured. This affection of the face, however, does not always originate in diseased teeth; though there is little doubt that, in a majority of cases, it rises wholly or partially from this cause.

Inflammation of the mucous membrane of the mouth, is a common result of diseased teeth; and it is liable to extend to distant parts of this membrane, and occasion greater difficulty than in the mouth, as

would especially be the case when there is an irritable condition of the throat and bronchia; and the esophagus and stomach are not exempt. In what degree such an implication of the respiratory and the digestive apparatus is referable to diseased teeth, it may not be easy to determine; but it is impossible that a number of such teeth, involving in their disease all the ramifications of the facial nerves and the whole mucous membrane of the mouth, could remain there with impunity. And besides this direct influence on the lungs and stomach, diseased teeth are constantly emitting offensive odors, which are taken in by inhalation, and offensive matter, which is swallowed with the food.

TREATMENT OF CARIES.

In the rational treatment of caries, the first considerations are the nature and peculiarities of the obvious predisposing causes; whether these are constitutional or local; and if constitutional, whether they are such as can be modified by therapeutic treatment of the general system. If the latter, such treatment should be adopted as will bring about the most perfect state of health, so as to obviate as far as possible all conditions favorable to decay, by securing a healthy condition of the mouth in all its parts—as

the gums, the mucous membrane, and the salivary glands. The teeth should be kept free from all deposits and accumulations of whatever character; for, though some of these may not affect the teeth directly, yet they induce disease of the surrounding parts, and thus indirectly exert a pernicious influence upon them.

The foregoing remarks, however, refer rather to the prevention of decay than to its treatment after it actually exists. Yet they are, on that account, none the less important, since here, as elsewhere, prevention is better than remedy. But they apply to such prevention as well after decay has commenced as before, if the ultimate object is preservation of the teeth. After the first attack, the teeth are more vulnerable, and less capable of resistance.

When decay has attacked a tooth, the treatment depends upon the nature and extent of the disease. Rapid decay requires more prompt and energetic treatment than that of slow progress. Remedies that would be appropriate and efficient in the one, would be quite inapplicable to the other. The persistence of caries is not always in proportion to its rate of progress. We sometimes find teeth in which the decay is not advancing rapidly, and thence are led to conclude that it may be easily arrested; the affected part, if superficial, is removed, and the den-

subdued ; as it may be, by the use of some preparation that will counteract the exciting influence—some dentifrice or lotion containing an alkali ; or a rubbing of the sensitive surface with a smooth steel burnisher, will in many cases effect this object, and prevent the development of decay.

It has been suggested that the character of the caries may be modified by the local application of therapeutic agents—that the rapid decay may be changed to the slow—and this, too, without regard to the attendant circumstances, such as the condition of the secretions of the mouth, the causes producing the disease, etc. ; for this purpose various agents have been proposed. It is held that by an application of the nitrate of silver, the white, rapid decay being changed to that of a dark color, is arrested in its progress. But there is no very palpable principle on which this agent can be supposed to operate to arrest caries. It is generally conceded to be injurious to a healthy tooth ; how, then, it becomes beneficial to one decayed, it is not easy to perceive. The notion may have originated in the fact that, after the application of nitrate of silver, the cavity turns dark, or black ; and this color being naturally associated with the slow form of decay, it may have been concluded that it might be thus associated by artificial means. This conclusion, however, is fallacious ; for the coloring

tors employ simply the bicarbonate of soda for the purpose, with the happiest results. As another class of topical applications to check or modify caries those have been suggested, which will form an insoluble compound with the gelatinous or animal portion of the tooth ; such as tannin, creosote and some of the essential oils. The only effect of these, however, is to form a shield or protection over the structure beneath : there is, of course, no change effected in the conditions or agencies which produce the decay.

such success in different operations, equally well accomplished, cannot be calculated, without considering a variety of circumstances, such as differences in constitutions, in states of health, in previous and subsequent habits.

The filling of the teeth is predicated upon the nature of decay, upon the fact that the lost portion will not be restored by nature, and upon the fact that caries is an effect of external causes, and not of any cause within the tooth itself. If the cause of caries were alone within the tooth, then filling would not be its rational treatment. The organic structure of the teeth is of such nature that no change to the extent of decomposition will take place in it, independently of external influences. Any organ possessing sufficient vitality and circulation to be susceptible of disease and decomposition, independently of external influences, possesses recuperative power enough to restore to itself a lost part; and if dentine could be decomposed without external agents, the introduction of any foreign substance whatever into the cavity, would certainly not arrest the decay, but most probably accelerate it. If it is true that the decay of the teeth ever originates in constitutional causes, then the treatment should be constitutional, and not local.

The filling of teeth, then, is based upon the ina-

bility even of healthy dentine to resist the encroachment of decay. As preliminary to the operation, all the circumstances, both direct and collateral, should be carefully noted in every case, and the course of treatment should conform to the indications thus observed. The constitution, temperament, and health of the patient; the peculiarities of the teeth; their susceptibility of decay; their present condition, and that of the parts about them; the periosteum, the gums, the mucous membrane, the secretions of the mouth, the saliva, and the mucus, should all be closely considered; for only on a correct diagnosis can a proper treatment be based. Every operation should be performed as completely as, under the circumstances, is possible. Indeed, every step in the operation should be perfect, before a successive one is attempted. All the instruments employed should be unexceptionable in material, form, and condition; inferior instruments should find no place in the case of the dental operator. The material for filling should be of the best quality and prepared in the best possible manner. Not that material for filling should be prepared in only one way; for some materials, gold for instance, may be prepared in three or four different forms, each perfect in its kind, and efficient in the hands of the expert manipulator. While with instruments and material all in the most perfect con-

dition, and with a thorough cognizance and appreciation of all the attendant circumstances, our most skillful operators barely attain success, need we be astonished that the man ignorant of all these circumstances and possessed of only a few crude, ill-conditioned instruments and materials, the nature of which he does not understand, fails in almost every essay?

Much depends on therapeutic treatment; not, indeed, to restore parts already lost, or to restore to health parts much diseased, but to avert a tendency to disease in parts but feebly organized. This treatment may be either constitutional or local, or both; but constitutional when there is indicated any idiosyncrasy favorable to decay. If, however, the whole difficulty is local, topical treatment only is required. What the special treatment should be in either case will be more fully considered hereafter. Comparatively little can be accomplished by local application to the substance of the tooth; but the parts contiguous, as the gums and the mucous membrane, may be thus treated, with an assurance of more signal results.

Though in the teeth nature does not assist to restore a lost portion, as in those parts more highly organized, yet, to compensate in some degree, the destructive process is far less rapid in the former than in the latter. The general surgeon depends much upon nature for the success of his operations; for,

A mere mechanical mixture would not be an appropriate material for permanent filling; and all compounds of the metals, so far as we are familiar with them, are unfit for this purpose, by reason of the facility with which they are destroyed in the mouth.

The next most important property of a material for filling is *adaptability*; by which is meant a capability of being wrought into suitable shapes for the purpose,—a facility of being applied and conformed to the parts upon which it is to be placed. There are substances that would be entirely indestructible in the mouth and that would be very desirable in other respects as materials for filling, yet that are altogether worthless for this purpose, from lack of adaptability. Quartz, if it possessed this property would be valuable as a material; but as yet there has been discovered no method of preparing it in an available form. On the other hand, many things possess the property of adaptability, that are lacking in some other important particulars.

The next important property is, *hardness*. A material may possess all the other suitable qualities, and yet be too soft. A material should be hard enough not to be broken or worn away by any pressure or friction liable to be applied. This property is especially desirable for fillings in the masticatory surface of the molars and bicuspid. It would, however,

piecemeal. Non-adhesive material is retained by the general form of the cavity, which is to be shaped as to bind all the pieces together, and thus hold the in place; but a substance that will weld, requires on two or three good retaining points, angles, or pits properly situated, in order to be firmly and permanently fixed in a cavity of any form.

Color.—Another desirable property of material for filling, is, such a color as shall best harmonize with that of the teeth, particularly if they are in front. In this respect, all the metals are objectionable; though gold is probably less so than any of the others, the objection to this being not so much in its color as in its luster; which objection, however, may be partially obviated by the kind of finish given to the work. In teeth of certain shades—semitransparent bluish white, for instance—gold, for exposed fillings, is very objectionable; indeed, in some cases, almost as unsightly as the absence of the tooth; and, in such instances, the darker metals would of course appear much worse. For such teeth, some mineral substances, having more nearly the color of the teeth, would be most desirable.

Most of the materials employed for filling are metallic; only a few non-metallic substances have been used, and these rather by way of experiment, and for temporary purposes, than with any hope of permanent results. Of the metals, gold possesses more of the

wrought into foil, and in that condition is readily adapted to the purpose, by reason of its softness and pliability. Fillings can be made with it in all cases in which non-adhesive gold foil can be used, to much of which, indeed, it can, by skillful manipulation, be made superior in adhesive property. Its quality, however, is greatly dependent on the manner of its manufacture. It is harder than lead, and in many cases hard enough for permanent fillings: we have known it retained in crown cavities of the molars, effectually preserving the teeth, for fifteen years. In favorable conditions of the mouth, it is not materially changed, not oxydizing easily, and not readily uniting with any substances liable to be brought in contact with it. But in an unhealthy mouth, with the secretions in an abnormal condition, and the teeth neglected, tin fillings are very rapidly destroyed, chiefly by the action of the soluble chlorides. Such a change may take place in the mouth, as will in a little time destroy tin fillings that had long remained in good preservation; and hence this material is not entirely reliable in any case, since such change may at any time occur. Some cases seemingly favorable to its use, are found, on examination, to be otherwise; and in almost any mouth in which there is a large secretion of mucus secreted, it cannot be depended upon for permanency. Its color renders it unfit for

MATERIALS FOR FILLING.

the anterior teeth. It is a less perfect conductor of heat than gold; on which account it is frequently employed where the latter metal can not be. It should not be used in a tooth in which there is another metal notwithstanding some economical dentists do sometimes use it to fill the interior of large cavities, placing upon it a covering of gold. This method is objectionable in two particulars: first, the tin is softer than the gold, and under much pressure yields beneath so as to destroy the integrity of the filling; and second, when the fluids of the mouth come in contact with the two metals, a chemical action is induced, by which the tin is rapidly corroded. It is for this reason that two metals should be applied to the same tooth; as, for instance, tin for filling a tooth round which there is a gold clasp, or in contact with which there is a gold plate. Finally, the use of this material should be determined not only by all these circumstances, but also by the constitutional predisposition of the patient and the character of the teeth, which should be determined and well organized, in order to render it at all desirable.

Silver.—This metal was formerly in more extensive use as a material for filling, than it is at present. It is not for this purpose superior to tin in any particular, except in being somewhat harder; and in some particulars it is inferior, being quite as

structible in the mouth; more easily affected by certain agents, such as nitric acid, nascent chlorine, etc.; less pliable and less adaptable; more difficult to work into foil; not so readily formed into fillings; and possessed of much less cohesiveness, being almost unweldable by the ordinary method of manipulation. Silver is a better conductor than tin, and would therefore in some cases be more objectionable. The saliva is often in such a condition as to act upon it with great energy and rapidity. Its color, too, is objectionable. With these disadvantages, its use has very properly been wholly abandoned.

Platinum.—This metal has been but little used for the purpose of filling; though it possesses some of the requisite qualities in a very high degree; as, for instance, indestructibility, in which property it is superior to gold. In other respects, however, it is very deficient; it has not as yet been wrought into any form in which it can be welded with facility; it is difficult to work into foil; and when it is put into this form, it possesses a stiffness and harshness that render its adaptation and condensation almost impracticable. It is more on this account, perhaps, than on any other, that it has been so little employed for the purpose of filling. It has also less adhesiveness than gold, and much sooner parts with this property. Slight crumpling or bending serves to stiffen it so as to de-

stroy its applicability. Good fillings may be made of well prepared platinum sponge, recently annealed. It requires skillful manipulation, however; for the least moisture destroys its cohesive property entirely. It is a good conductor of heat, and on this account objectionable. In the respect of color, too, it is undesirable. Platinum should never be placed in close proximity to tin fillings, or to gold plate or clasps of low carat. It is not now, however, used in filling at all, except experimentally.

Gold.—Of all the metals that have as yet been used for filling teeth, gold possesses more of the requisite properties than any other, except platinum, and sufficiently so for all practical purposes. Twenty-carat gold is very seldom affected by any agencies with which it is brought in contact in the mouth; pure gold never. In the filling of teeth, there are two objects to be aimed at: one, a sufficient hardness to withstand the wear of mastication; the other, a thorough protection to the cavity against all foreign substances. For the attainment of the first of these, gold is not all that could be desired; yet it is, perhaps, as efficient in this respect as any other metal that can be employed. But the second object, gold when well manipulated, accomplishes very effectually; that is, so long as the filling maintains its integrity; after it is partially worn out, it thus far fails, of course.

In adaptability, too, gold is superior to any other metal. It can be elaborated into a variety of forms, with any of which very good fillings can be made. It can be perfectly conformed to any shape of surface, however irregular. A tooth that can be filled at all, can be filled with gold. This assertion was made a number of years ago; and if it was true then, it is much more true now; for then the adhesive property of gold was not employed at all, or even recognized as available; but now, this property has been rendered efficient and practicable. Then, our best operators did not aim to unite the different portions of gold of which the fillings were composed. The idea that such consolidation could be effected, seemed never to have entered their minds. Indeed, with the instruments and the method of manipulation then employed, this adhesive property could not have been made available; but as it came to be recognized, the instruments and the manipulation were adapted to the purpose. Formerly, an ordinary gold plug when removed from a cavity, could be readily separated into as many pieces as originally composed it; but now, when adhesive gold is skillfully used, the mass composing a filling can not be divided into its original parts, but may be wrought into plate, wire, or foil. Non-adhesive gold the modification in which, till recently, it was always employed—would not weld, even under great

In adaptability, too, gold is superior to any other metal. It can be elaborated into any form, and combined with any of which very good fillings can be made. It can be perfectly conformed to any shape, however irregular. A tooth, for example, being broken, can be filled with gold. The filling is cut into squares, the number of years ago; and the pliers between vel- much more true now; for sixty or seventy in a of gold was not employed. The packets are drawn, in- available; but now, the pack then is hammered efficient and practical. The hammer weighing twelve did not aim to unite the leaves are spread out to which the fillings are packed. Much experience and consolidation contribute to the proper accomplishment of entered their teeth by a single unskillful stroke of and the method by which the pack might be spoiled.

adhesive property is determined according to the grains con- but as it can be made ranging from 2 to 30. The most the man- are 2, 3, 4, 5, 6, 8, 10, 15, 20, and merly, from 2 to 6, being in most frequent cavity. It has heretofore been a desideratum to obtain as perfectly uniform; but some few manufac- turers now seem to have attained this perfection.

Gold.—This form of gold was introduced to the profession about fourteen years ago. Some ex- periments in this direction, indeed, had been made as early as 1825, by C. Ash, of London, and again in

PREPARATION OF FILLING.

To prepare the gold, combine the precipitate with twelve times its weight of pure mercury, and, after a short time, subject to a gentle heat. Wash the mercury with dilute nitric acid, and wash the nitrate of mercury from the surface of the metal with water upon a slide, and bring it up to a red heat in a muffle, and the gold is then in a condition to be used for filling. This is about the method in which a patent was granted to A. J. Smith. The preparation possesses some advantages over the old method, as it is as readily introduced; it is more easily consolidated; it has, besides the property of adhering to a foil, the additional property of interlocking the pieces one with another, by which property, without cohesion, the pieces of a filling are united; and it takes a better hold upon the walls of the cavity, to which it presents the sharp edges and ends of the crystals, so as to be more completely adapted and fastened.

Amalgam.—By this term are designated all the preparations formed by a combination of mercury with various other metals; most frequently with silver and tin, but occasionally with gold, platinum, bismuth, cadmium, zinc, and lead. The several formulas for amalgam need not here be specified. The kind most in use is prepared by melting together carefully mixing pure tin and silver, filing this

The consequence is, either that the mass
contracts; that it contracts; the former,
where the oxydation blackens
the water, where it is confined to the
plug is in either of these conditions,
the tooth is very uncertain. On
an amalgam plug that has been worn
the entire surface will generally be found
tooth filled with this material gene-
rally weakened, and its appearance ruined.

Notwithstanding against this material, another is
in cases in which there are fillings or plat-
gold: galvanic action will be estab-
lished in degree proportionate to the proximity an-
distance of the metals and the condition
of the tissue. This may occasion much mischief.
Persons are very susceptible of the influ-
ence of mercury: and a gradual decomposition of sev-
eral fillings in the mouth, may seriously
affect the general health. Therefore, before this
material is ever employed, the health, temperamen-
tary condition of the patient, should be carefully noted
and other circumstances may often indicate
its unsuitability.

So great and so numerous are the objections to this
material, that it is but little used by reliable opera-
tors. Its adaptability is the main property on which

mercury. The filling is made by fillings —
 becomes porous, and the filling being wa —
 doubtless, in the process it becomes —
 through, and the filling is reduced and
 surface. When the filling is applied also in —
 the presence of the filling till it approach —
 removal of the filling in a pledget of cotton —
 for some time, where the chloroform —
 only the filling is percha as a filling. **T**
 and the filling is, the contraction of —
 of the chloroform. Another —
 substance highly valuable —
 heat, it being in this respect —
 other material employed.

Gutta-percha with mineral sul —
stopping, has for some years —
 for temporary fillings; indeed —
 gutta-percha almost entirely —
 preparation was to obviate two —
 are gutta-percha; as, its contra —
 vity, its softness, and its color. Th —
stopping is as follows: With put —
 in a plastic state, are mixed quicklin —
 and quartz and feldspar one part each —
 matter are reduced to an impalpable powder, an —
 added into the mass as long as it will receive the —
 without becoming brittle. Such is the formula give

to subserve the purpose of the cavity, should be possesses great strength, and is obtained there with con- over a spirit lamp, and is cooled. After cutting tie, and is then filled as perfectly as formed to the shape of the cavity by passing over the tion. To be finished, a brush, with chloroform, a pasty substance, and a perfect finish will be made. and is perhaps, nothing better than this preparation of gutta-

This preparation is an oxy-chloride and has been used for several years for filling teeth. When well prepared, and properly manipulated, it is a very valuable purpose. In very many cases, for secretions of the mouth quite effective. In dental fillings it resists the wear of mastication. For crown fillings it is not sufficiently strong. It is one of the best materials for temporary fillings. A little experience renders its use easy. It excludes all foreign substances; is a good conductor; and is only displaced by wear. It is a good protection to sensitive dentine, and in many cases for exposed pulp, under gold filling. It more nearly resembles the natural teeth in color than any other material that has been used for filling. To Dr. C. H. Roberts is due the credit of having brought this material to its present state of perfection.

CHAPTER IV.

INSTRUMENTS FOR FILLING.

IN describing the instruments for filling teeth, it will be convenient to take them somewhat in the order in which they are employed in ordinary practice; first referring to those which are used for cutting away portions of the teeth, for the purpose of separating them, and for dressing off the borders of cavities; then to those for removing decay and forming the cavities; and finally to those for introducing, consolidating, and finishing fillings. The first, then, that claim our attention, are the

HEAVY CUTTING-INSTRUMENTS.

These are of the thick chisel shape. They should be of good steel, well wrought, and thoroughly tempered. Every step in the process of their manufacture should be most perfectly executed, so as to insure an edge that will cut not only dentine, but also enamel, which is the hardest animal substance. Various sizes of the straight chisel form are required.

their efficiency; so firm
 or tremulous motion
 required to sustain. For
 however, they must be thin
 the intended space, and

Fig. 3.



inch wide at the edge. But,
 and molars the instruments
 broader; as thick, indeed,

Fig. 4.



space will admit. In some cases,
 the edge oblique, as in Fig. 5.
 that these instruments need any curve -

Fig. 5.



is the best, unless, as it rarely hap-
 to be operated upon cannot be reached
 with it; as, for instance, in a small mouth,
 anterior curve will be required in the shaft

the bulb is formed, it is usually cut with a sharp-edged file.

Fig. 8.



Of these drills, Fig. 8 represents a bur of a spherical form. Fig. 9 is cone-shaped, which may have

Fig. 9.



various degrees of bevel, terminating in a sharp point. Fig. 10 is of a cylindrical form, cut upon the sides and end. Fig. 11. is in the form of a wheel, cut upon

Fig. 10.



the edge only, or upon both the edge and the end. The cutting upon all of these should be very regular and uniform. This should be made by machinery, though it is usually done by hand. Of these instru-

Fig. 11.



ments, there should be a variety in size, the smallest

considerably less than the smallest cavity the dentist ever attempts to fill—that is about one thirty-second of an inch in diameter, and the largest about one-fifth of an inch. Inclusive of these extremes, there should be about ten sizes of each particular form. These instruments are used for opening cavities. With them a more regular and perfect orifice is made in small and medium-sized cavities, than by any other method. They are also used to some extent for forming the cavities, and even sometimes, in large cavities, for making retaining-points for a filling.

Within comparatively a recent period a new form of drill has been introduced by Dr. Scranton; and hence denominated "*Scranton's Drill*."

Its form is spherical, and in the manufacture the bulb is formed as for the ordinary bur drill; but instead of having cut upon it numerous serrations, thus forming a series of sharp edges: a cutting is made upon two opposite sides with a small round file. The instrument then presents two concave and two convex sides, with four sharp longitudinal edges; these may be so inclined as to cut, only when rotated in one direction; or to operate alike well when rotated either to the right or the left.

This instrument has two or three advantages over the ordinary bur; it can be kept sharp with the oil stone till it is almost entirely used up; and will con-

FOR FILLING.

and it will cut m—
 serrated bur. It is a v—
 operating upon firm str—
 in Fig. 12.

Fig. 12.



Of other drills, Fig. 13, re—
 a square point, beveled from b—

Fig. 13.



measuring from a half to a whole line in leng—
 to a small round shaft. The edges
 should be very hard, so that they may c—
 greatest celerity. Of this kind, there shou—
 ten sizes, ranging in width from No. 12 t—
 Stubb's gauge. These are used mainly for
 retaining-points in cavities.

Fig. 14.



Fig. 14 is the spear-shaped drill, the edges of which
 are formed by dressing from both sides; or, it may be,
 from only one, in which case it will cut only when

... especially, of bringing it
 accessible to the straight in-
 these stocks are very compli-
 that denominated *Chevalier's*

Fig. 16.



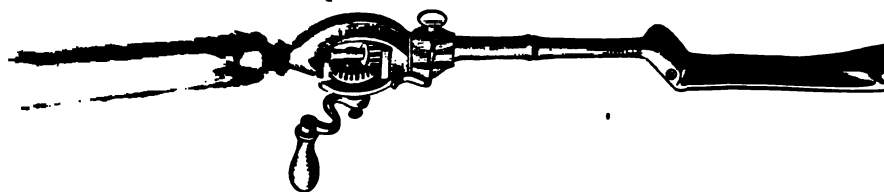

... which there are none better adapted
 the drill to bear in various directions.
 Another, more simple in construction,
Henry's drill-stock, was some years ago intro-
 the notice of the profession. With this,
 the drill can be applied at any desired angle, the
 having almost as complete control of the in-
 as of the common straight drill. (Fig. 17.)

Fig. 17.



Broaches.—The broaches of three or four sides are
 made of the best steel, and are of various sizes.
 They are constructed both of a straight and of a ta-
 pered form. They should in no case have more than

ING.



1. flat point slightly curved, cutting edge at an angle of 45° to the shaft. Four sizes for ordinary purposes.
2. point with a short curve, bringing the cutting edge at an angle with the shaft; the edge of the blade differs from No. 1 in having a short and abrupt, and the edge of the blade.
3. Of these there should be five sizes of form.
4. flat point with a square transverse edge, cutting at a right angle from the shaft; the blade from one to two lines in length. Five sizes.
5. flat point, curved so as to be at a right angle to the shaft; the blade, from the centre of the point to the handle.

... has the same shape as in Nos.
... edge is transverse to the shaft,
... small neck at a right angle from it.

... the most important forms of excavators
... modifications will be required for particular
... Nos. 8, 9, and 10 are not in extensive
... operators have used them for some years
... them very highly. In many difficult cases
... far more applicable than any other instr
... we have. For instance, in the formation of the
... wall of a proximal cavity in any of the teeth
... particularly in the superior bicuspid and molar
... there is no other instrument so applicable and efficient
... No. 9: with it, that part of the cavity, so fr
... neglected, is just as easily formed as an
... other.

Cases will occasionally be presented, in which some
curvature of the shaft of the instrument will be requ
ite. But no more curve should be given to any instr
strument than may be absolutely necessary, for it is
impossible to manipulate with the same precision and
delicacy with curved as with straight instruments
The degree of curve necessary in any given case will
be determined by the position of the decay on the
tooth, and the location of the latter in the mouth.

Since the first edition of this work was written,

inclusive, may be formed by pressing up with the file. The points may be formed by the files out of a piece of steel for which purpose different qualities will be required, in order to be able to file the angles and points. In heat-treating for forging or tempering, a full red heat should be exceeded, since a higher degree of heat is required. After the points are formed, they should be rubbed with an emery stick or wheel, they should then be tempered; which is a delicate process, requiring much experience and care. The point should be heated in a spirit-lamp, and then covered with oil to prevent oxydation and scaling. The instrument should then be brought up to a full red heat with a spirit-lamp, blow-pipe, and charcoal, and suddenly plunged into a cake of soap or into cold water; when it will present a silvery whiteness: the steel in this condition is extremely hard and friable. It then should be polished off with an emery stick or oil-stone, and drawn down to the proper temper. This tempering is accomplished by placing the edge of the instrument on a piece of cold polished steel or iron, and the shaft placed near or in the flame of a small spirit-lamp, and retaining it there till it changes to a deep blue color, graduated down to the point in a deep brown or copper hue. The purpose in holding the

intended point. Nos. 1 to 6 are indistinctly by forging, and afterward the bulb is of different sizes. Nos. 7 to 12 must be forged, to facilitate the removal of the bulb left from the former use; of different forms and sizes, of different capacities, definitely to show the difference, they require a slight ing steel, either to the point; for some heat should be a right-angle. green the point and are are



When the plugging instrument, when shut together, should be used for plugging instrument, so that it can be used to some extent for consolidating the instrument should be about five inches

condensing instruments may be multiplied to almost indefinite extent. They are all, but modifications of two or three general types. The particular form of the plugging point will be determined by the form in which the gold is used. With non-adhesive gold, small square, round, sharp points, of various curves, will be required. (Fig. 29.) These points are easily kept in proper condition, and, in some instances, are used for years without any change or repair.

For introducing and condensing key-blocks—the intended to bind the filling in place—Fig. 23 is the proper form.

Fig. 23.



Figs. 24 and 25, are designed for condensing the surface of crown fillings, in the superior and inferior molars respectively.

Fig. 24.



Fig. 25.



The instruments represented by the following, are for condensing the surfaces of proximal fillings.

Fig. 26.



For
intende
proper

ive sizes, the
gauge, and the



mer should have six point —
four. (Fig. 30.) The cut

Fig. 30.



made directly across the end. If
the end is rounded, and the fil
an acute angle with the side of the
the cuts, three in number, are made
of the point, which thus becomes

Fig. 31.



er three-pointed, from a common center.
Four or five sizes of these may be

pits or indentations, and still so impressed that it will receive and retain more gold, if necessary, as it would not do, if the end of the instrument were perfectly smooth. A smooth-pointed instrument or bur-nisher may be applied after all the gold has been added.

Fig. 34.



Fig. 34 is an instrument with file-cut sides. It is valuable for dressing down proximate fillings to a uniform surface. There may be two, one with the sides parallel with the shaft, and one with its sides transverse to the shaft; it terminates in a sharp edge.

In many cases a valuable instrument for consolidating is the plugging forceps, the general form of which, except the beaks, is that of the ordinary straight extracting forceps. The beaks are formed into sockets for the reception of the plugging points, one of which is of the common construction, but the

Fig. 35.



other has a broad flat surface, to rest against the tooth. (Fig. 35.) This instrument is applicable only

in certain cases, principally in filling proximal cavities. Its main advantage consists in its capability of applying a strong pressure upon the filling, without affecting the socket. Manipulation with it is less rapid and definite than with the ordinary condensing instruments; and with it, too, there is much danger of fracturing friable teeth.

There has been within the last few years, very great improvement made in the serrated plugging instruments—those employed for working adhesive foil. It consists in delicacy and perfection of form, a large addition to the variety, and a good systematic arrangement.

These instruments are now manufactured and put up in sets, embracing every requisite form, numbering from forty to sixty; this includes surface condensers and burnishers.

The profession is largely indebted to the efforts of Drs. W. H. Atkinson and F. Abbott, of New York, for the perfection obtained in the production of these instruments.

THE FILE.

Of this valuable and indispensable instrument there is a variety of forms used by the dentist. The thin files (Fig. 36) are chiefly applicable to the ante-

rior; the thick, heavy, knife-shaped (Fig. 37), to the posterior teeth. The latter, to facilitate their approach to the points operated upon, have various curves, some single, others double; the double being preferable, since they bring the handle of the instru-

Fig. 36.



ment on a line with its cutting edge. The cuts upon this instrument, too, are quite various; in size

Fig. 37.



ranging from very coarse to very fine, and in obliquity from a line almost at right angles across it, to one at an angle of forty-five degrees. These cuts, too, are either single or double, the double being those made across one another. The single, however,

These carriers are made with a variety of curves, to accommodate different positions. There is also a great variety of small file-point instruments for dressing down fillings, the more important of which are represented in Fig. 40.

Fig. 40.



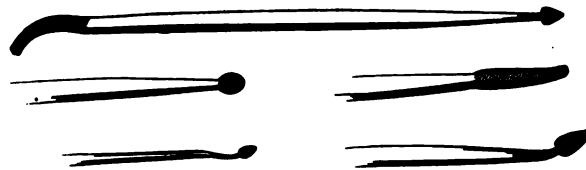

The Use of the File.—When a separation of the teeth is requisite, preparatory to filling, it is accomplished, either in whole or in part, with the file. Principally, in such a case, its use is restricted to finishing and smoothing, after the greater portion of the work has been done with the heavy cutting instrument. The file is valuable for removing superficial decay, being called into frequent requisition in caries of this kind. It is employed to dress off fangs preparatory to the insertion of pivot teeth; for which purpose it is required to be of a round or half-round form. It is used for dressing off sharp portions or edges of the teeth, that may be injurious to the soft parts, and in some cases for dressing down a tooth that is elongated. In finishing fillings it is indispensable. It was formerly used to some extent in the

treatment of irregularity; but for this purpose it is now, or should be, abandoned.

Mode of Using the File.—The patient should be conveniently seated, with the head on a firm support, and under the control of the operator, who should occupy a position at the right of the patient in most cases, so disposing the head of the latter as to give the free access to that point which is to be operated upon. In manipulating with the file, considerable skill and delicacy are requisite. It should not be held with a stiff, unyielding grasp, so as to catch and jar, but should be applied with a gentle pressure, and drawn across the tooth with a free and flexible motion. It should be frequently moistened, and not allowed to clog with the filings, being kept free of these by constant applications of the brush. A sharp, new file, with a quick, light movement, will cut far more rapidly, and less unpleasantly to the patient, than one that is dull or clogged, applied with a heavy pressure. If the tooth bone is sensitive, the file should be moistened in warm water. When a file has become clogged with the dentine, it may be perfectly cleaned by immersing it a few hours in dilute hydrochloric acid, and then washing, boiling, and finishing with oil. The form of a file may be changed by drawing the temper, bending it as desired, and then re-tempering it. It is better,

however, to have them made of the proper form at first.

The teeth, while being filed, should be supported by the fingers, or by an instrument for the purpose; or a cork or piece of soft wood may be inserted between the tooth being filed and the teeth of the opposing jaw, and the pressure thus used as a support. The tooth being sustained in this manner, there is less jarring experienced by the patient, and less liability to produce irritation of the periosteum. When filing the anterior teeth, it is generally better to hold the file in the fingers. For filing the incisors and canines, a thin, bevel-edged file is to be preferred. In dressing a tooth with a file, the last that is used should be a fine one; after the application of which, the surface operated upon should be made as smooth as possible with a stone and burnisher, or with a buff charged with rotten-stone.

In separating teeth with the file, where but one is decayed, care should be taken not to cut the sound one. For this purpose, it will usually be necessary to have a safe sided file—one side smooth to present to the sound tooth; and even then the cutting edge should be somewhat beveled from the safe side, that the sharp angle of that edge may not rasp the sound tooth; in no case of this kind should a square-edged file be used. In cases in which it is necessary to

there has been, and still is, much prejudice, though without sufficient cause: whatever injury results from this operation, is mostly from the imperfect manner in which it is performed, and from subsequent neglect of the tooth which has been subjected to it. A tooth skillfully treated with this instrument, and properly cared for afterward, will not be more liable to decay at the point operated upon, than at any other where the dentine may be exposed.

CHAPTER V.

SEPARATION OF THE TEETH.

IN most cases of proximal decay, the teeth, before the operation of filling can be performed, must be separated; though cases are not unfrequent, where the space between them is sufficient to admit of free manipulation without this preliminary. An imperfect accomplishment of this first step in the process of filling, is a prolific source of the many failures, in proximal cavities, to attain to efficient and durable results; for, unless this step be thoroughly performed, so as to make room for the free introduction and use of the various instruments requisite, no part of the work can be complete. Though the most common object for which teeth are separated, is, to obtain space for free manipulation with the instruments in filling, yet there are various other objects for which they have been separated, but many of which are now better accomplished by other means. It is sometimes necessary to cut away more than would otherwise be requisite, in order to remove thin, friable edges of the cavity, so as to obtain sufficiently

firm borders. Teeth are in some instances separated for the introduction of clasps; a practice always to be deprecated, since it usually proves highly injurious. Though the practice was once very common, yet many of our best operators have now, with good reason, abandoned it altogether. At one time, too, it was a general practice to separate the teeth with the file to relieve a crowded condition; but this, also, has been abandoned.

There are two methods of separating the teeth: the one, to cut away a portion; the other, to force apart by pressure, acting upon one or more teeth, as the circumstances admit. Formerly, all separations were effected with the file, and this of very crude form and cut; by which instrument, especially in unfavorable cases, much injury has been done. Though the file is a valuable instrument, one that no other could supply, yet, for removal of any considerable portion of dentine, it is not to be recommended. Its action upon inflamed dentine is exceedingly painful, besides being tedious and wearisome to patient and operator; and it is liable to irritate the periosteum, and to increase inflammation. When a separation is to be made that requires the removal of a considerable portion of the tooth, the chisel, or heavy cutting instruments, are to be preferred. These, if of the proper form and temper, and

in good condition, are very efficient for the purpose, performing the work far more rapidly than the file, and far less unpleasantly to the patient. They effect the removal of sensitive dentine with but little or no pain, and without liability to increase the inflammation, or to produce irritation or disease of the periosteum. The force of these instruments is sustained by the entire attachment of the tooth, their pressure being applied almost in a line with its axis. Besides, by their use, the contiguous teeth are not liable to injury, as by the use of the file they often are.

The manipulation with these instruments is very simple. For separating front teeth, the instrument is firmly grasped in the hand, the thumb placed on the points of the teeth, and the edge applied at the point or crown surface of the tooth from which the portion is to be removed, and pressed gradually toward the gums, but not thrust into the interval as a wedge before it has freely cut its way. In this manner, as much of the dentine as it is desirable to remove, is cut off in a few moments. This class of instruments is invaluable for forming the V-shaped spaces between the bicuspid and the molars that have been popular with many operators, but are pointedly condemned by others. It requires a prolonged use of the file to make these separations properly; and hence the practice of attempting to fill

proximal cavities without any separation at all, by operating through a small opening at the crown angle of the tooth, or a small hole drilled through its outer or inner portion. With the heavy cutting instruments, points upon the teeth, that the file cannot touch, are approached and operated upon with facility.

But the method of separation by pressure is, in many cases, to be preferred, especially in the case of anterior teeth, whose natural form it is important to preserve.

Till within comparatively a recent period, it has been the general practice to separate by gradual pressure; and it is even yet the favorite method with many operators. But in almost all cases where separation is to be made by pressure, it can be done at once quite as well, if not better, than to prolong the process through several days; there is economy of time, and the patient has far less to endure, and there is less liability of doing injury to the teeth or the parts about them.

The anterior teeth, or those of single roots, yield very readily to a strong separating force, applied in the form of a wedge, notwithstanding the teeth may all be in contact with each other; though in some cases the teeth are so firmly set, and the parts about them so dense and unyielding, that it is with great difficulty they can be moved, without too much

violence to the parts. It is not generally practicable to attempt to separate the molar teeth by pressure.

The method of effecting immediate separation is very simple; it consists in forcing a wedge of some fine grained wood of medium resistance—orange or box wood—between the teeth to be separated, either by pressure with the hand, or better by the blows of a mallet. The wedge should be driven in at the necks of the teeth; and when they are very firm, an assisting wedge may be used, inserted between the points of the teeth, and receiving strokes alternately with the other. The assisting wedge should be of very dense wood, and driven in with great care, for its leverage upon the teeth is very great. When the required space is obtained, the wedge at the necks of the teeth should be driven tightly in, and the other withdrawn. If all the teeth in the vicinity of those to be separated stand in contact, the resistance to separation, whether by immediate or gradual effort, will be greater.

The rapidity with which the operation may proceed, and the extent to which it may be carried, will be determined by the tolerance of the parts to the movement, which should not be greater than the elasticity of the tissues will permit, not the slightest laceration or rupture should be made; again great care should be observed, lest strangulation of the ves-

sels that enter the roots, pass to and supply the pulp, be effected; this would be far more liable to occur in the teeth of young persons, or before maturity. There is in adults, however, a great diversity in their susceptibility to injurious influences.

Many operators still prefer gradual separation, by pressure. In order to secure the most successful results, the conditions of the parts should be strictly observed. The gums, periosteum, etc., should be in a healthy condition; for much injury may be done by attempting to separate teeth by pressure, when the contiguous parts are in an irritable state. In persons of a neuralgic diathesis, in those whose vital energy is weak, and particularly in those whose constitutional tendency is inflammatory, this operation is scarcely admissible. If, in such cases, it is attempted at all, it should be proceeded with very carefully and gradually, and should be preceded by constitutional treatment. There are many cases in which it is best to make the separation partly by pressure, and then to complete it by dressing off the thin, friable edges of the cavity with the cutting instrument or file. Whether the process is to be wholly or only partly accomplished by pressure, should be determined beforehand.

Various materials have been employed for separating the teeth by gradual pressure, the chief of

which are cotton, wood, India rubber, and ligatures. The condition and character of the parts to be operated upon, will indicate the material best adapted in any given instance. In a good constitution, with the teeth firmly set, and the contiguous parts healthy, wood or India rubber may be applied; but in cases of an opposite character, a more yielding and tractable material is indicated. The degree of pressure to be applied and continued, will be determined by the susceptibility of the parts to irritation. Soreness usually occurs in a few hours after the introduction of the material. The pressure should be gradual and constant, slight at first, and increased in force as the patient will bear; the increase being made every day, and continued till ample space is obtained. The time necessary for the completion of this process is from ten to twelve days; only one separation should be made at a time. The teeth should be retained apart till the soreness has abated, before the operation. If not thus retained too long, they will return to their former position. It is by some supposed that separation by pressure is admissible only in the case of the young, or those under thirty years of age. It is true that they are the most susceptible; but the operation is, under favorable circumstances, proper at any age.

CHAPTER VI.

FILLING TEETH.

The operation of filling teeth is an interesting and peculiar one, requiring for its successful accomplishment a peculiar talent and large experience. It is the only means as yet ascertained of completely effecting the object for which it is employed, namely, arrest of decay and preservation of the organs. Therapeutic means avail but little here, so low is the organization, so feeble the vital power. Nature, so efficient in the highly organized structures, does comparatively little, in disease of the teeth, toward arrest of decomposition. Yet, on the other hand, these organs are less liable to decomposition by the action of foreign substances; indeed, the enamel is almost invulnerable to any agents to which it is ordinarily exposed. The dentine, however, is more easily acted upon, and, when there is defect in the enamel, is very liable to injury.

Scarcely an individual in our country arrives at mature age with a perfect set of teeth; indeed, nine-tenths of our people have decayed teeth at an early period of life. Hence, for beautifying, preserving

operation; if much or but little labor is required; whether the operation will be a simple or a difficult one; and if difficult, what circumstances render it so; and, besides, some conclusion is arrived at in regard to the precise means to be employed for obtaining the desired result, as well as the permanency of that result.

OPENING.

The next step is to open the cavity of decay, so that it may be approached and operated upon at all points. The particular manner of performing this is determined by the extent of the decay, and its position upon the tooth. In all cases the opening should be such as to give free access to all parts of the cavity, for effectually removing the decayed portion, for perfectly forming the cavity, and for introducing and thoroughly consolidating the filling. In central crown cavities of the molars and bicuspid, the projecting or pendent portions of enamel should be cut away. There are cases, however, where such portions are firm and not liable to be broken, and where they can be well sustained by filling under, in which it is admissible to leave some projection. This is true of only those teeth which are of good, firm texture. There are two objections to these abrupt

projections of enamel: it is very difficult, and in many cases impossible, to fill perfectly beneath such portions; and again, they are liable to be broken down during mastication.

For opening up these cavities, in many cases the bur drill alone will be quite sufficient; those of different sizes being employed, to open up the orifice gradually, so that too much violence may not be done to the teeth. In all very small cavities, the bur is all that is required, except in decayed fissures.

In cases where the decay is more extensive, and the cavity larger, the chisel or heavy cutting instrument, in connection with the drill, will be found very useful. Fig. 41 represents valuable forms of these instruments.

Fig. 41.



An instrument first brought to the notice of the profession by Dr. I. Forbes, is very valuable for opening and enlarging crown cavities of the molars. It consists of a socket-handle, which receives a screw-clamp, and this receives the bits; which are of

various forms, such as the gouge-, chisel-, and V-shape: these fit into the clamp, and are grasped by

Fig. 42.



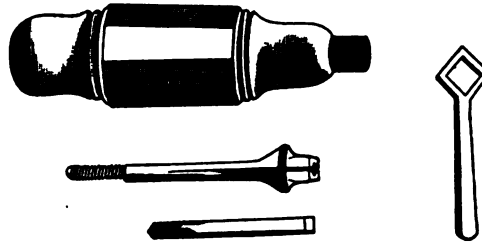

it, as it is screwed into the handle. (Fig. 42.) By the use of these instruments the operation will be very much facilitated, and less jarring communicated to the tooth; but after it is used, the bur or fine file will be required to give a smooth, uniform border to the cavity. In these cases, the orifice should be almost or quite as large as the cavity within. In proximal decay, the cavity must be sufficiently exposed to enable the operator to see distinctly into it, and to manipulate freely, in all parts of the operation. These cavities may be exposed by the use of the chisel, file, or pressure.

REMOVAL OF DECAY.

After the cavity is opened, the next step in order is the removal of the decayed dentine. As a general rule, this should be entirely removed. There is,

circumstances ; but with such constitutions and circumstances, where the softening is not too extensive, and the decomposition but partial, it may be permitted to remain, with a strong probability of a favorable result. This would certainly be better than to cut it all away and expose and perhaps wound the pulp, and then endeavor to cover it with some wholly foreign material that would not be perfectly adapted to it, that would press a little too hard at one point, and not touch at another, and that would be quite as liable to be pressed down on the pulp as the softened dentine.

In this discussion, much depends upon the point whether partially decomposed dentine can retain its vitality. This it is not now proposed to consider. There are some particulars in regard to the removal of decay, however, about which there is no diversity of opinion : first, that all decomposed dentine should be removed from all parts of the cavity, where the pulp would not be exposed or injured thereby ; and that in *all* cases it should be entirely removed from the lateral walls of the cavity, and especially from the vicinity of the orifice. Even discolored dentine should be removed from this point.

Dentine often becomes changed in color when there is no apparent decomposition ; such portion is usually, though not always, without vitality. It is

not important to remove such changed portion, except for the appearance of the tooth; it will produce no change upon the living or normal part beyond it; and it is better material to be in contact with the living part than the metal of which the filling is made.

Decayed dentine is readily removed with the excavators. In any given case, such instrument should be selected as would be best adapted for the purpose, as well in regard to size and the form of its edge, as to the curvature, or inclination, of its shaft. The edge of the instrument should come upon the walls of the cavity at such an angle as to accomplish the work most efficiently. It should be very sharp, and pressed firmly to the bottom of the decay at one side, so as to remove the principal part at one cut. With the proper instrument, and that in the right condition, all the decay should be removed from any cavity by a very few, firm, steady strokes. By this method less pain is caused the patient, and the work of the operator is facilitated. It is intolerable to think of being subjected to an awkward, clumsy hand, with a dull, ill-shaped excavator, scratching upon the surface of a decayed tooth, for a length of time, apparently to the patient, interminable.

FORMING CAVITIES.

The next step in the operation is the formation of the cavity. By this the cavity is so formed that it will retain the filling when properly introduced. In very few cases is the cavity of proper form when the decay is removed. Much time, patience, and labor are required of the operator, for the proper accomplishment of this part of the work, and much endurance on the part of the patient. Excavation is often necessary to give a regular form to the cavity; and in this process there are several particulars worthy of consideration. The great object, however, is to give to the cavity such a form as will most certainly retain the filling in place. The cutting for the formation of the cavity should be accomplished with the least possible loss of healthy dentine; this is a point upon which good judgment should be exercised. The strength of the walls of the cavity, and the ability of the parts to withstand the pressure, both in the introduction and consolidation of the filling and in the act of mastication, should be well noted. It may be regarded as a rule from which there should scarcely ever be a departure, that the enamel should never be encroached upon in excavating to give form to a cavity. When there is but a lining of dentine

at any given point on the enamel, after the decay is removed, it should remain for the preservation of the enamel; it should not be cut through either by pits or by grooves, much less should any considerable portion be removed.

There are cases occasionally in which the dentine is wholly decayed, and its removal lays bare the enamel; when such a case occurs, the enamel should be retained as perfect as possible, and no attempt made to form pits or grooves in it. The reason for this is found in the friability of the enamel.

It may be regarded as an axiom, that where it is necessary to cut the healthy dentine to give proper form to a cavity, it should be done at that part of the cavity, where the tooth will suffer least from the loss. The precise point and amount of cutting will be determined by the form and size of the cavity, and the amount of solid dentine remaining after the decay is removed.

In small cavities, where there is sufficient material to work upon, the object is to give the cavity a regular form, and make the retaining points where it is most convenient.

In large cavities, where one side of the tooth is weak, places must be selected for making the retaining points, that will not affect the weak point. Frequently, in proximal decays of the anterior teeth, the

mesial and palatal walls are friable, and would be easily broken: much cutting upon such walls would be inadvisable. Again, the decay often extends almost to the point of the tooth, down to the union of the mesial and palatal plates of the enamel; in cases of this kind, all that can be done at this point is to remove the decay; and fracture will sometimes occur, even in accomplishing this.

In some instances, as in the crown cavities of the molars, the cavity will be nearly or quite of proper form when it is perfectly opened up, and the decay all removed. This is the case when the decay is confined to a simple perforation of the dentine, without any lateral extensions. In proximal cavities, there is always more or less excavation of the solid dentine required, to give the cavity proper form.

There is no definite rule for the formation of cavities, that will be applicable in all cases. The form will be modified by the tooth, the position of the decay upon it, and the extent and ramifications of the decay and the manner in which it is to be filled. It is given, by some, as a rule, that the depth of a cavity should be equal to its least diameter. This is a direction, however, of no general application, for many cavities will be much deeper than the greatest diameter, as in crown cavities of the molars; and the reverse will often occur, as in labial cavities of the

filling perfectly, for there may be two opposite sides parallel, or even divergent; in that case, the axis of the cavity will not be in the direction of the center of the crown.

Two opposite sides may converge and the others diverge, and a filling be retained firmly. When two contiguous sides have the same converging inclination, making the orifice larger than the interior, if the walls are smooth, plain surfaces, a filling will not be retained; but retaining points may be made by forming transverse grooves, or pits upon them, and by this means the filling be firmly retained. As a general rule, it will be necessary, when the orifice is larger than the cavity within, to make grooves or pits on the walls. For this purpose the diamond point excavator is invaluable.

If the cavity is large, and the walls near the orifice thin, and liable to be broken, the situation of the grooves or under-cutting should be farther within the cavity than if the walls are firm out to the edge. Sometimes it is best to make little pits at the bottom of such cavities for retaining points. In cases where it is necessary to make an under-cutting, one or two little transverse grooves upon one side will be sufficient, and in no case on more than two sides, leaving the others perfectly plain surfaces.

In the formation of retaining points in difficult

cavities, there is considerable diversity of practice—under-cutting and grooving have been very commonly employed. Another method has been very frequently adopted during the last three or four years, namely, that of drilling little holes or pits into the dentine at the most favorable points, these taking different directions. This kind of retaining points is much better calculated to answer the purpose, in filling with crystal gold, or adhesive foil by Dr. Arthur's method, than with the ordinary foil after the old methods. When these perforations are made at different inclinations, and then perfectly filled with adhesive gold of any kind, the filling will certainly be retained in place. For making these perforations, a small square-edged drill is the proper instrument.

Such retaining points are seldom or never required in crown cavities of the molars; but in proximal cavities they are frequently employed with great advantage. In forming them, great care should be exercised, lest the pulp-chamber is encroached upon by the instrument. In almost all cases, the proper point for forming them is in the cervical wall of the cavity.

Another particular to which attention should be given is the border of the orifice. It should always be an object to secure an *even, smooth, and strong* border to the orifice of the cavity. It is impossible

to make a good finish with a rough, uneven border; the filling is also more exposed to injury by mastication. The integrity of a smooth, plain surface is perfectly retained under influences that would break up and destroy an uneven one. It is also very desirable to have a *firm* margin; to obtain this, it is often necessary to cut away more, than would otherwise be desirable. A smooth, firm border should not be sacrificed for the form, and especially in the posterior teeth. It is very objectionable to some persons to have the perfect form of the front teeth marred or changed; but it should be remembered that even a front tooth, one-third cut away, and so filled as to be permanently preserved, is far more valuable than an artificial one.

Another particular that should always be observed, is, to obviate all acute angles. These are seldom or never found in proximal cavities of the molars and bicuspid; occasionally they are found in proximal cavities of the cuspids, and frequently in proximal cavities of the incisors, particularly at that part of the cavity next to the cutting edge of the tooth. Such angles are very often found also in crown cavities of the molars, where there is an extension of the decay along one or more of the fissures of the crown.

It is difficult—almost impossible—to fill perfectly

a sharp angle, and hence the necessity of obliterating such when they occur. This may be done either with a small delicate cutting instrument, or with a small bur drill. It is an operation requiring great care and delicate manipulation, at least so far as the anterior teeth are concerned. When a sharp angle occurs in the proximal cavities of the front teeth, it is usually near the cutting edge of the tooth, just at the union of the labial and palatal plates of enamel. A small chisel-shaped instrument is very good for cutting out such angles: indeed, in fissures of crown cavities of molars, where the decay extends backward, the straight, chisel-shaped instrument is just adapted to this purpose; but when there is an anterior extension, the instrument should be curved to almost a right angle, and forced down by pressure of the thumb of the left hand. Some good operators recommend a slight reaming at the orifice of all cavities, where it can be accomplished. The object of this is twofold: to remove the sharp angle at the orifice of the cavity, as it is liable to be roughened in putting in the filling; and to give a better margin to the filling. In making this bevel, the bur, if one is used, should be but little larger than the orifice of the cavity. The cutting should be but slight—just sufficient to remove the sharp corners; much cutting here would give too thin and yielding an edge to the filling.

DRYING CAVITIES.

After a cavity is properly formed, it should be thoroughly cleaned and dried. Every particle of detached bone or foreign substance should be removed; during the excavation every thing should be kept out, every fragment removed as soon as it is detached; but generally there is something of the kind to remove after the cavity is formed. This may be done probably better with a syringe than by any other method; this, however, used in connection with a moist lock of cotton on a probe, will serve to remove every extraneous material that may be in the cavity. Any foreign substance remaining in the cavity prevents a perfect adaptation of the gold to the part, and consequently as perfect an attachment as would otherwise be obtained. After washing out thoroughly, wipe out with successive locks of dry cotton, till all the moisture is removed. The ordinary cotton will not accomplish this very effectually. By washing cotton in sulphuric ether, it is much improved for this purpose. The ether removes a peculiar oily substance from it, and thus increases its capacity to absorb moisture. Ether or chloroform will either answer the purpose; or boiling the cotton in water in which there is a small portion of carb. soda, or

some such alkali, for a short time, will accomplish the same thing. Bibulous and blotting paper have been employed for this purpose; and by some they are preferred. Prepared flax has likewise been used. Either of these is no better than cotton well prepared. The respect in which the paper is any better than common cotton, is, that it has the same treatment in effect as the prepared cotton.

With none of these things can a cavity be made absolutely dry. It is not necessary to have absolute dryness to make a good filling, yet a more perfect filling can be made where that condition is obtained. Gold takes a better hold upon a perfectly dry, than upon a moist surface. This is quite apparent in the following experiment: Place two or three blocks of gold in any ordinary cavity, wiped as dry as possible, and press them firmly in place, consolidating them as much as would be done in filling, and then test the attachment by removal. Afterward reduce the same cavity to absolute dryness, take the same amount of gold, in the same form, and place it in the cavity, and consolidate as before, at the same point in the cavity; and then test its attachment in the same manner. The latter will be found much more firmly attached than the former.

But it is objected that this is useless, inasmuch as the natural moisture of the tooth is removed, by pro-

ducing absolute dryness, and that this will soon return, and then the cavity will be no dryer than it could have been made with good cotton or paper. Admitting this, perfect dryness will remain long enough for the introduction of the filling. And if this is facilitated by absolute dryness, and a better adaptation and attachment obtained, then it is desirable to obtain that condition.

It has already been remarked that perfect dryness can not be obtained with cotton or paper. To warm these on a hot metallic plate, after being wrapped on the instrument, will very much increase their efficiency in removing moisture. Asbestos wrapped on a small bulb-pointed instrument, and heated, is very good for drying out cavities; with it, perfect dryness can be obtained, as it can be reheated and applied as often as necessary. To prepare this, select a proper-sized bulb-pointed instrument; a worn-out bur drill answers well; and fold over its fibers of asbestos, passing them a little way beyond the bulb on the shaft of the instrument, and there binding them firmly on with fine platinum wire; and the instrument is ready for use. Another method of obtaining perfect dryness—one that is very certain in its result—is to throw a jet of warm air into the cavity. This is accomplished by a little instrument, simple in structure and easily used. (Fig. 43.) It consists

of a small blowpipe with a cylinder an inch long, and half an inch in diameter; this is placed down within two inches of the point of the instrument.

Fig. 43.



This cylinder is either made of very heavy metal, or filled with wire or something that will retain heat; on the other end is attached a stiff India-rubber ball with an eyelet opening one-fourth inch in diameter. By placing the thumb upon this opening, and making compression, a jet of air is forced through the point of the pipe, and the cylinder being previously heated, the temperature of the jet will be governed by that of the cylinder, and the velocity with which it is forced through the instrument. This jet thrown into a cavity that has been made as dry as possible by wiping, soon makes a very perceptible change, the walls becoming whiter than before. This we consider the most desirable condition in respect to dryness, that can be obtained.

INTRODUCING THE FILLING.

Having, in all the steps for the preparation of the cavity, made thorough work, the next thing to be accomplished is the introduction and consolidation of the filling. The manner of performing this part of the work will be governed by the kind of material employed, and also, somewhat, by the form of the particular material, as well as the method adopted. Some materials, as gold, for instance, may be used in three or four different forms, each involving a principle peculiar to itself; and each of these forms is susceptible of being used in different ways. It is proposed to describe, as clearly and concisely as possible, the various methods of filling that have been found efficient. This is the more important since different operators differ in their election of methods; some preferring one, others another; the result of mere choice, habit or some peculiar fitness.

The first method for consideration is that of filling with ordinary non-adhesive gold foil. The principles applicable to the use of this kind of foil also obtain in the use of foils of other metals. Gold is used far more than any thing else. The common, and, indeed, the almost universal method of using foil, in the early periods of the profession, was in the form of a roll, or

for its position can not be changed, except at a sacrifice of the adaptation, after it is condensed. The end of the roll being placed in the cavity, it is seized far enough without the cavity to form a fold that will extend to the bottom, and protrude about one line beyond the border of the orifice. This fold is pressed firmly upon the preceding portion of gold and adjacent walls. Thus fold after fold is introduced, passed to the bottom of the cavity, and, protruding from the orifice, consolidated firmly, each portion as it is introduced, being perfectly adapted to the walls of the cavity and the preceding portion of the filling.

It is important to obtain as complete an adaptation of the filling to the walls of the cavity as possible; and in order to accomplish this the center should not be filled too rapidly. The gold is thus introduced fold after fold till the cavity is full. When it is filled to two-thirds of its diameter, the gold should then be adjusted to all the remaining walls of the cavity, and the last portions of gold introduced somewhere in the body of the filling, certainly not next to any wall of the cavity. A more thorough adaptation of the gold can be made to the walls of the cavity, by this manner of arranging it, than by introducing the last portion at one side of the cavity. There is less liability of fracturing a frail tooth by placing the gold on the walls first, and terminating the introduction

instrument of a wedge form into a filling with sufficient force to condense the mass, there would be great danger of breaking a weak wall of the cavity. The principal pressure is lateral, and would consequently come upon the side of the tooth.

In crown cavities of the molars where there is any considerable inward expansion of the cavity, that method of condensing would be wholly inefficient; it would not render the inner portion dense enough to support the surface of the plug, and it would be forced down, and necessarily be loose. In filling the proximal cavities of the incisors, it is very objectionable on account of the great liability of breaking the inner and outer walls, which are usually quite thin.

In preparing the foil for filling, some operators tear off the foil in irregular pieces, and form into little balls or pellets, round and loosely rolled, corresponding in size with the cavity to be filled. These pellets are placed in the bottom, if a crown cavity, and at one side, if a proximal cavity, and condensed with a sharp-pointed instrument, attaching one pellet to another till the cavity is full. This mode is not so good as that previously referred to, unless the gold is in a condition to weld perfectly; there is no continuous portion from the bottom to the orifice of the cavity; and the outer portions are liable to become detached. Both of these methods of arranging the

gold are objectionable in One particular, namely, the irregularity of the leaves or laminæ of the foil; these are placed in the cavity without any regard to regularity, and the consequence is, that without very great care, far less gold will be introduced than by some other arrangement. Far more difficulty is experienced in obtaining a uniform and equal density than when the laminæ are placed smoothly together.

Another method of preparing the foil is to fold it into from four to twelve thicknesses, then cut off strips in width corresponding to the diameter of the cavity. The strip thus prepared is introduced in the same manner as the roll, except that as each fold is inserted, it is placed smoothly against the preceding portion, and kept smooth and free from wrinkles. By this arrangement very little force is required to bring the folds in perfect contact. Some care and skill will be necessary to bring the instrument to bear upon the whole surface of the fold. More gold can be put into a cavity in this manner than in rolls or pellets, unless these are used in very small portions, and condensed very thoroughly as they are put in.

CYLINDER OR BLOCK FILLING.

Another and in some respects far preferable method, is filling with cylinders or blocks. Some

of the advantages of this method over that just described, are the following: the filling can be introduced far more rapidly; and the laminæ, or leaves of foil, take a more perfect position in the cavity, and consequently the structure of the filling is better. The form of the cavity should be much the same as that for any other method of filling; there should be some retaining point so situated that the first block, or blocks, can be fixed firmly in place, so that there will be no liability of loosening during the subsequent part of the process. It is important to have such an arrangement, as otherwise it would be necessary to employ an instrument in the left hand to retain the first blocks in situation, till enough were introduced to bind the whole by pressure upon two opposite points in the cavity.

Forming Blocks.—For forming blocks, use any number of foil that may be desired, usually No. 4 or 6, and either lay four to six sheets together, or fold a single sheet into that number of thicknesses; then cut off, from the sheets thus prepared, strips about one-third to one-fourth wider than the depth of the cavity to be filled; which are then rolled on a small three or four-sided broach—the three-sided is better; this instrument should be very small; no larger, indeed, than is necessary for strength. Its sides should be perfectly smooth, and its angles

sharp; ordinarily it should not taper, or at least very slightly. For forming the conical blocks, some prefer the tapered broaches, but they can be as well made on the parallel-sided instruments. The strip being taken between the thumb and the index finger, is rolled on the broach equally, till the block or cylinder is large enough, when the strip is broken off. The sizes of the principal part of the blocks should correspond with the sizes of the cavities to be filled. Different sizes and forms will be required in almost all cases. Relatively large cylinders may be employed for the principal part of the filling. If the walls of the cavity are parallel, almost all the blocks may be truly cylindrical; but if there is an under-dipping of one or more of the walls, the blocks adjusted to that particular part should be cone-shaped, corresponding to that under-dipping. A number of small graduated cone-shaped blocks, of different degrees of density, will be required for completing each filling; as the aperture becomes smaller, smaller blocks will be needed. The cone-shaped blocks are formed, by gradually running the strip back from the point of the instrument as it is wound on; greater or smaller taper can be given to it, as the strip is run less or more rapidly back from the point. The density of the block can be regulated by the firmness with which the strip is held between the thumb and

finger; upon which it is well to have a fine silk or India-rubber covering to protect the gold from the perspiration of the hand. There are other methods of forming blocks. They may be made square, by making a great number of folds—fifteen to thirty—and from this, cutting strips as before directed, and then from these heavy strips cutting off the blocks of the desired size, which will then be flat or nearly square. In one respect these blocks are objectionable: the edges, when they have been cut off, are rendered dense by the action of the shears, so that they do not possess the uniform density or consistence of the rolled blocks, and it is impossible to adapt them as perfectly to the walls of the cavity, or to one another. This objection, however, may be obviated by cutting off the blocks with a very fine saw.

Another method of forming blocks, first employed by Dr. Blakesley, is to roll a sheet of No. 5 foil into a rope, and cut off from it blocks corresponding with the size of the cavity to be filled. These are liable to the same objection as those last mentioned, the shears hardening them, when they are cut off. They are subject to the additional objection, that the folds of foil are not as regular as by either of the other methods. But by proper manipulation, with the gold prepared in this manner, superior fillings may be made. Another method of preparing blocks is by

position, one end upon the bottom of the cavity, and the other protruding from the orifice, and pressure then be made upon it to consolidate it, and force it into its position against the wall of the cavity. This may be done with the pliers, or better with the instrument represented by Fig. 21. The part of the instrument brought to bear upon the gold should be roughened either longitudinally or transversely, so that a proper surface may be left for the reception of the succeeding portions. The largest blocks are then introduced and consolidated successively as described, the end of each left protruding, till the cavity is filled; each portion as it is introduced, should be perfectly condensed. The gold should be filled in faster at the sides of the cavity than in the center, thus being disposed round the walls till it meets at a point opposite the place of beginning; and thus it is adapted to all the walls of the cavity before it is entirely filled, the last portions being introduced somewhere near the center of the filling. As the cavity diminishes by the introduction of the gold, the small and more dense blocks will be required; which should be forced in and condensed, by crowding the instrument (Fig. 23) down against the side of the cone. Some operators terminate the filling against the wall of the cavity, forcing down the blocks and compressing, as above, till it is full. By this method there is danger

of fracturing the tooth, breaking down the wall of the cavity, where the filling is terminated. Another method is to fill up the cavity principally with blocks, and to put in the last part of the filling in the strip, fitted in from the bottom to the orifice. The objection to this method is, that unless adhesive foil is employed, the portion inserted in the strip is liable to be displaced, and in this way the whole filling become destroyed.

Another method of arranging this kind of filling, particularly when the bottom of the cavity is irregular, is to make a large, flat pellet, condense it firmly to the bottom, and set the blocks upon this for a foundation. By this method there is a more perfect adaptation of the gold to the bottom of the cavity, than by placing the ends of the blocks down upon an uneven surface. After the gold is all introduced, a small-pointed plugger must be passed all over the surface, to consolidate the protruding portions and form a surface to the filling. These protruding portions should be sufficient to make the surface perfectly flush with the border of the cavity; for a depression here is fatal to a complete finish. After the surface is condensed with the fine and large points, it may be rubbed down with an instrument serrated upon the side, and afterward with the coarse file, and then with the fine, etc.

Dr. Badger describes a method of filling a small cavity on the posterior proximal portion of a second molar, the third molar gone. The cavity is formed with a bur drill. A cylinder is then formed in the usual manner, and forced through a series of holes in a drawplate, down to the size of the bur with which the cavity is formed. The block is thus rendered quite dense. The cavity is then dried, and the block forced into it, which it exactly fits, protruding a little from the orifice. This block is pierced in the center with a sharp instrument, and a small dense roll forced into it; and all is then condensed and finished in the usual manner.

Pellets.—Pellets made by rolling fragments or pieces of foil between the thumb and fingers, are used by some operators, and with them they profess to make as good filling as by any other method. They are made of various sizes, and packed into the cavity with sharp-pointed or serrate-pointed instruments. The pieces may thus be very solidly worked together, and a good filling made, provided the pellets are not too large; they should be small enough to permit the point or points to work through them into the preceding portions. Some operators use pellets and crystal gold together. This may do very well, if the adhesive property of the gold is employed; but in that case, either form of the material would answer

The one most frequently employed, is that of heating the gold, either in the sheet, in the roll, or in fragments, over the flame of a spirit-lamp, almost or quite to a red heat; if in the sheet, it should be laid upon a piece of wire gauze, and passed over the flame of the lamp for a moment or two; if in the roll, it may be taken in the center with fine pliers and passed rapidly through the flame; if in small fragments or pellets, placed upon a piece of charcoal and a light flame thrown upon them with a blowpipe. The other method is that adopted by Dr. Coates. Into a little platinum pan, large enough to hold an unfolded sheet of foil, are put one or two gills of rain water, to which are added about forty drops of sulphuric acid; and in this liquid the foil is boiled a few moments over the flame of a spirit-lamp. The acid removes all foreign substances from the surface of the gold. Remove it from the boiling liquid, and in a moment it is dry and ready for use, and will be most thoroughly adhesive.

There are different methods of using gold in this condition; but in general the cavity should be formed about as for the other methods of filling, except that to retain the first piece, there should be two or three small pits or holes made for retaining points in the most available position. The first portion of gold should be a little pellet; this forced into these re-

taining points, serves as a foundation for the remaining portion of the filling. Dr. Arthur's method is, then, to tear off fragments from the sheet, and pass it into the cavity without folding up, and condense it with an instrument of fine serrated point, so that it not only unites by cohesion, but it is worked into the surface of the preceding portion of gold; and in this manner portion after portion is introduced and condensed, until the cavity is full. The filling may be commenced in any part of the cavity that is most convenient; in many, as in crown cavities of the molars, at the bottom, and filled to the orifice. In putting in the gold, it should, during its introduction, be kept fuller about the walls of the cavity than in the center; by this means the adaptation will be most perfect to the walls, and there will be no liability of clogging up the center. The gold may thus be built up to any desired extent if the filling is kept dry; moisture is fatal to its adhesiveness.

Others use the adhesive gold in a different manner. To Dr. Blakesley belongs the honor of first detailing the following plan: The sheet of gold may be folded or not at the pleasure of the operator, and then each sheet cut into from two to six strips, and these formed into a loose roll between the thumb and fingers. It may now be passed rapidly through the flame of a spirit-lamp to remove any foreign substance that may

little blocks or pellets—
 1. The size of the pellets is regulated by the size of the
 instrument used. For the introduction of the gold into
 the cavity, use three sizes of instru-
 ments, each having fine serrated points
 of different sizes of these points.
 2. The pellets should just enter.
 3. Use No. 20 and 26 of the wire-gauge.”
 The following case, however, is desirable
 1. The filling may be com-
 pleted in a cavity or at one side, if
 the cavity is sufficiently large to be set
 with the points. Then take up the
 pellets at the point of the plugging
 and pack them exactly in the desired
 position. Pack them thoroughly, building
 up the filling and higher than the center
 of the cavity, filling up the little corners
 with a manipulation the smaller
 the cavity. The gold is then packed in
 the cavity when it is finished as usual.
 2. Tear off fragments from the
 pellets and stamp up into round pellets, and fill
 the cavity with the same instruments and upon the
 same case as above described. But by this
 method you cannot make a perfect filling; the gold
 does not fill the cavity, and fail in adaptation.

About the year 1861, condensing gold, in filling teeth, by the use of the mallet was introduced to the profession by Dr. W. H. Atkinson. This method is especially applicable and effective for the condensation of adhesive gold, and indeed, gold in any form when the aim is to condense each portion as it is introduced. A more thorough condensation is made by the use of the mallet than is possible by the hand alone; greater precision of manipulation is attainable; it is easier for the operator; and usually less unpleasant to the patient.

The character of the results in the use of this instrument depends much upon the skill of the assistant. It requires time, care and patience to familiarize the assistant with the use of the instrument. The plugger should be held firmly in position by the operator, and receive the stroke squarely upon the end; it should be a sharp springing tap. Very much depends upon the character of the blow; a dead heavy stroke will not unite the gold as it should be. It is important that the assistant be able to follow the indications of the operator, without loss of time. Many assistants are disposed to give time strokes instead of following indications; which are not admissible except in very simple cases.

In order to avoid the employment of an assistant, and to place the strokes of the instrument more under

than they should be. It is true that in both, the

Fig. 45.



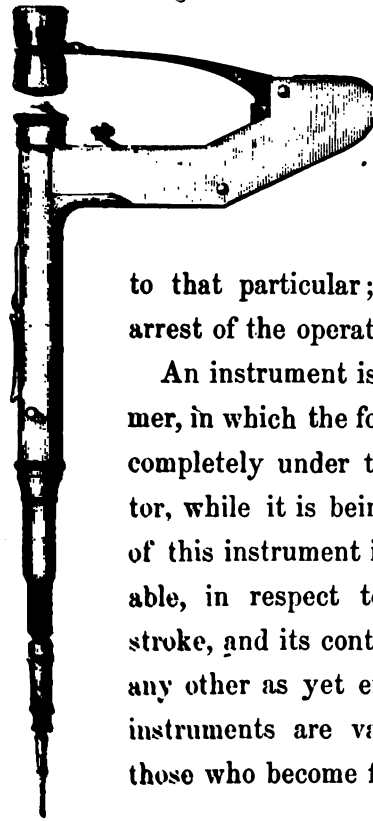

force can be regulated to the most minute degree, between a very light and a very strong stroke; it cannot be done however, without giving special attention

to that particular; which necessitates an arrest of the operation of the instrument.

An instrument is made by Dr. S. B. Palmer, in which the force of the blow is placed completely under the control of the operator, while it is being used. The operation of this instrument is perhaps less objectionable, in respect to the character of the stroke, and its control by the operator, than any other as yet employed. Any of these instruments are valuable in the hands of those who become familiar with their use.

CRYSTAL OR SPONGE GOLD.

The form of the cavity for crystal gold filling, should be much the same as that described for other ranges, except that the same care is not necessary for several retaining points; for the first portion of good

THE TOOTH.

Seal it, and dispel all doubt. It in no case be brought to the surface and usually not to that surface carefully, so as not to fuse the filling, and would impair their facility of access: small portions are often inserted, or notches.

The filling should begin at the cervical wall, at the cervical wall. In this manner, the pressure is applied to the axis of the tooth; which is the axis of the tooth. The surface of the filling should be the same as that of the lost portion of the tooth. It may be done except where the filling is not away, and even then very rarely. In many cases, to restore the tooth will depend, however, upon the quality of the gold. In crown fillings of the teeth, the antagonism of the teeth should be formed for the teeth of the opposing tooth. Proximally be convex; yet many good fillings are effected with a surface perfectly flat. The borders of the cavity. The filling, however, are better protected by a convex.

A perfect character, presents to the

from the cavity, during the process, the better for the success of the operation. The surface of every filling should be consolidated for finishing, before it is allowed to become moist; for, if it becomes saturated with moisture before consolidation, it is impossible to make a perfect finish. There should always be gold enough superadded to insure this; and the consolidation of the surface should be effected with a burnisher of the proper form, used with the mallet, consolidating the entire surface as thoroughly

Fig. 46.



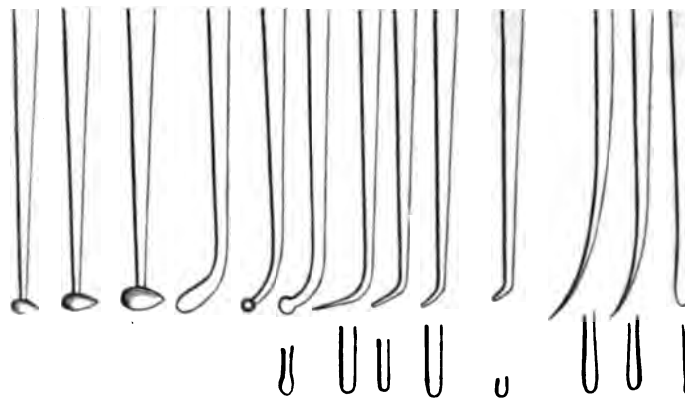

and smoothly as possible, exercising great care about the borders of the filling. Fig. 46 represents the forms of the burnishers suitable for almost all cases.

FINISHING FILLINGS.

The method of finishing a filling, and the manipulation required, will depend somewhat on its locality. When the filling has been thoroughly consolidated over all the surface, and especially all round its border, the file should be applied to dress off any projecting portion, and render it smooth. In consolidating the surface, an instrument should be used that would not pit it, and the file should remove all indentations. The work of the file, however, should be but partially performed at first, and the surface burnished again. To obtain the most perfect finish, the surface should be brought to a uniform consistence; and this condition can not be reached by the use of sharp-pointed instruments, nor fully by that of the blunt plugger at the first effort, but by the alternate use of the file, the blunt condenser, and the burnisher. A coarse file should be employed in this part of the process; but when the filling is dressed sufficiently, and in good condition, the fine file should be used, alternately with the burnisher, till a perfectly uniform surface is obtained. In all cases, after the file has been applied, the plug should be washed off with a brush, to remove all detached pieces of gold, before the burnisher is put upon it; and after the

fine file and burnisher, the Scotch- or Arkansas-stone, or corundum slips of the proper form, used with the port-polisher, or very fine pumice should be employed to remove the filemarks. The pumice may be applied with water on a strip of chamois skin, a piece of linen tape, or a stick of soft wood—the latter being the most convenient, as it can be used with one hand and shaped to suit any place or position.

After the stone or the pumice has accomplished its work, and the filling has been thoroughly washed, a fine burnisher, with a solution of castile soap, is employed to give the finish. The burnisher should be of the best cast steel, and of high temper and fine polish. Considerable skill is requisite to give the best effect with the burnisher; it should pass smoothly and gently over the surface, throughout its whole extent, and in parallel lines, with a pressure neither too light nor too heavy. It should also be applied very thoroughly upon any portion of the tooth about the border of the filling, that may have been cut by the file or any other instrument. Indeed, quite as much, if not more, care should be exercised upon this as upon the plug itself: it should be polished as smooth as the enamel, if possible; for the more nearly perfect it is in this respect, the better will it resist the action of the deleterious agents.

This method of finishing gives to the filling a per-

fect metallic luster; which, under some circumstances, is objectionable. Two other methods are in use: after the burnisher has been applied, as above, the buff or tape, with rouge, may be employed, by passing it rapidly over the filling, till the metallic luster is destroyed, or deadened, so as not to reflect the light as before, thus leaving a very desirable finish; and the other method is, to stipple over the surface of the burnished filling with the end of a piece of hard wood—sandal wood is recommended—charged with finely pulverized pumice. This gives a beautiful, velvet-like surface, and is fine for fillings in the anterior portion of the mouth, where they are exposed to view. Rotten-stone, applied either with the buff or with hard wood, imparts a finish which, though a little different, is equal to any of the others.

For finishing, some operators prefer to cut and polish, instead of filing and burnishing. But neither so good nor so fine a finish can be effected in this way, and it is probable that economy of time and labor, especially the latter, suggested the method. In all cases, the filling should have a distinct and definite margin: the gold should be trimmed off quite up to the border of the cavity, by passing round it a small, sharp instrument, so as to detect and pare down any portion that might overlap the tooth. For, if overlapping portions are permitted to remain,

foreign substances will lodge beneath, and induce decay. Neglect in this particular has occasioned the loss of thousands of teeth that otherwise might have been saved. This direction does not apply to those cases elsewhere mentioned, in which it is recommended to form a thick firm overlapping portion, for the protection of a thin friable border.

The subject of finishing is almost entirely overlooked by very many operators; but by the neat and skillful it is esteemed of sufficient importance to demand as great labor and pains as any other part of the operation.

CHAPTER VII.

CLASSIFICATION OF DECAYED CAVITIES.

THE following classification of decayed cavities in the teeth, though from the very nature of the subject imperfect, will be found sufficiently accurate for the purposes of the dental student and the practitioner. It is based primarily on the position of the cavities, and secondarily on the extent of the decay; the *classes* having reference to the former, and the *modifications* to the latter. The *classes* are numbered according to the accessibility of the cavities, beginning with those most easily approached and operated upon; and the *modifications* according to the extent of the decay, beginning with the smallest and simplest in form.

FIRST CLASS.—Central crown cavities in the molars and bicuspid.

1st *Mod.*—Extension of the decay along one or more fissures or depressions.

2d *Mod.*—Two decays in close proximity on the same crown, which may be formed into one cavity for filling.

SECOND CLASS.—Cavities in the buccal and palatal

surfaces of the molars and bicuspid, and in the labial and palatal surfaces of the canines and incisors.

1st Mod.—Extension of the decay beneath the margin of the gums.

2d Mod.—Extension of the decay so as to involve a portion of the crown surface.

THIRD CLASS.—Anterior proximal cavities of the bicuspid and molars.

1st Mod.—Extension of the decay toward the neck of the tooth, beyond the termination of the enamel.

2d Mod.—Extension of the decay so as to involve a portion of the grinding or crown surface.

FOURTH CLASS.—Proximal cavities of the incisors and canines.

1st Mod.—Palatal wall of the cavity broken away.

2d Mod.—Labial wall broken away.

3d Mod.—The cavity at the point of the tooth, terminating at the surface.

4th Mod.—The borders of the cavity very thin, and the lateral walls inclining to the center.

FIFTH CLASS.—Posterior proximal cavities of the molars and bicuspid.

Modifications same as those of third class.

Modifications common to all the classes:—*1st.* Superficial cavity and a large orifice. *2d.* Deep cavity and a small orifice.

Modification common to classes three, four, and

five:—Transverse extension of the decay round one or more angles of the tooth, under the termination of the enamel.

FILLING BY CLASSES AND MODIFICATIONS.

First Class.—Central cavities of the molars and bicuspids. These decays always begin in the depressions on the masticatory surfaces, which are vulnerable points, the enamel-membrane folding together here, and often being imperfectly united, so that an opening is left through it to the dentine: besides, these indentations afford lodgment for foreign substances, which may be forced into them in the process of mastication, and there retained, till, becoming vitiated, they produce decay. Examine carefully the extent and the nature of the decay, and the form of the cavity, which, of course greatly varies. In some cases, the cavity is found with a small diameter and a comparatively great depth, the diameter at the orifice being the same as within; in others, with a diameter larger at the orifice—as occurs in cases in which a considerable portion of the enamel at the depressions on the crown is imperfect. In the majority of instances, however, the diameter of the cavity is much larger within than at the orifice. Sometimes the decay is found to burrow directly beneath the

enamel more rapidly than in any other direction; where there is an imperfect union between the enamel and the dentine. In other instances, the cavity seems to expand uniformly as it extends into the tooth.

The manner of opening up and preparing the cavity for filling, will depend somewhat on the form given to it by the decay. If it is larger at the orifice than within, there will be little or no cutting of the cavity about the orifice necessary, except to make even and smooth; and its preparation will consist in an entire removal of the decay, and such a shaping of the interior as will insure a retention of the filling. This may be effected either by enlarging the cavity within, till its walls are parallel with each other, or, if these are left converging, by forming pits or grooves upon them at proper points. Converging walls present one or two advantages, which will be hereafter considered. Usually, where the decay has formed a cavity of nearly uniform diameter from the orifice to the bottom, about all the preparation for filling that is requisite, is a thorough removal of the decay. In cases in which the decay burrows under the enamel, the projecting portions are to be cut down, either with a bur drill, or, what is generally better, a heavy cutting instrument. In most instances, it is best to cut away the enamel as far as the decay has extended beneath it, since it is difficult to make a perfect filling

under a projecting portion. In some cases, however, where the enamel is thick and firm, it is admissible to leave a slight projection, so as to form, as it were, a shallow groove.

The walls of these cavities will be of various inclinations. If they converge, pits or grooves may be required upon them for retaining points, especially if the enamel be cut away at the orifice to the solid dentine. If, however, the walls, or two opposite walls, are parallel, or but slightly divergent, these special retaining points will not be necessary, except for the reception of the first pieces of gold. Small cavities of this class may be opened up and formed principally with the bur drill; but in large cavities, this instrument is not available. Thus the orifices of the small cavities would be round, while those of the large would be of various forms, determined by the direction of the decay; as, round, square, triangular, elliptical, parallelogramic. Cavities should not be formed much larger within than at their orifices, unless the filling can be consolidated so perfectly that it will not yield in the least under the greatest pressure of mastication; for, if there is any yielding in such cases, under direct pressure, the filling being forced into a larger part of the cavity, withdraws from the walls, leaving an interval coextensive with the depression it has undergone; and thus fluids would be admitted

between the walls and the filling, and the purpose for which it was inserted would be entirely defeated.

The operators ream the orifices of all the small unclassified cavities of this class, in order to make a better finish to the border of the filling. Some operators prefer in all cases to remove the margin formed by the wall of the cavity and the filling, by the use of the tooth about the orifice, giving a rounded border to the orifice, the object being to insure the securing or comminuting the edge of the filling about the cavity. All acute angles in the cavities, especially if they extend to the margin, should be obliterated, since it is impossible to fill them properly. This obliteration can be effected with the excavator, or with the appropriate excavator. After the formation of the cavity, the next particular to arrange as entirely to exclude moisture, and to prevent the saliva or from the breath. Ordinarily, for operations on the superior teeth, the following arrangement will be sufficient for the purpose: To draw the mucous membrane about the mouth of the patient; then lay directly upon this a piece of bibulous paper, or a roll of bibulous paper; then, after the paper is folded cornerwise, place the end of it between the cheek and the gum, and the back of the tooth to be operated upon, and the palatal surfaces of the teeth and the gums

its contact during an operation, and especially the inferior teeth.

Various appliances and methods have been devised

Fig. 47.



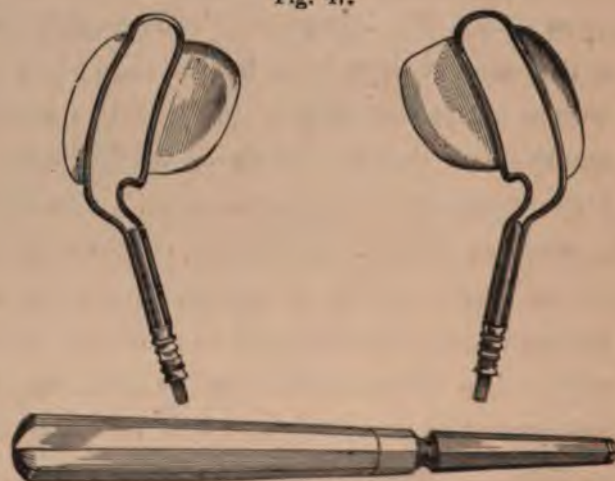

and employed for overcoming this difficulty. The idea was several years ago conceived, of removing the saliva as it accumulates; and hence the construction and employment of the saliva pump represented in Fig. 48. This instrument, though very good in its

Fig. 48.



operation and accomplishing much in the right direction, does not completely fulfill the requirements.

An instrument recently brought to the notice of the profession, by Dr. W. H. Dibble, called "Dibble's Saliva Pump," performs the work of both the saliva pump and speculum, or tongue holder. As a saliva pump it is much superior to the instrument represented in Fig. 48, which is in common use.

It is operated by the patient, and removes the saliva immediately after it enters the mouth, and may be in constant action, without the slightest interruption of the operation of filling; the saliva passes into a reservoir, and is perfectly enclosed, till the operation, however protracted, is completed.

That part of the instrument designed to hold the tongue, and the buccal surface, from the tooth to be operated upon, and to hold the jaws apart, is of a very excellent form, and accomplishes its work well. It is in three parts, one adapted to each side of the mouth—in these the saliva is taken up by the instrument opposite the lingual surface of the second inferior molar—and one for the front, with a compressor passing on to the tongue and holding it firmly down, and the pump-tube, taking the saliva from the immediate vicinity of the sublingual ducts.

This latter part of the instrument is the device of Dr. B. F. Arrington. The instrument is well represented in Fig. 49.

In the use of the common speculum, much difficulty

Fig. 49.

is often experienced by the patient relaxing the hold, or compression, or moving it from one side to the other, on account of fatigue of the parts upon which it bears. This fact induced the idea, and subsequently the production of the Tongue Compressor or Clamp Speculum. This instrument in many cases serves a very valuable purpose, holding the tongue in a fixed position; and in connection with it, by the proper adjustment of pads of bibulous or blotting paper upon and beneath the tongue, entirely arresting the discharge of saliva from the sublingual and submaxillary ducts. This instrument is represented in Fig. 50.

Many experiments have

been made with the view of excluding the saliva by building a fortification of some proper material about

Fig. 50.



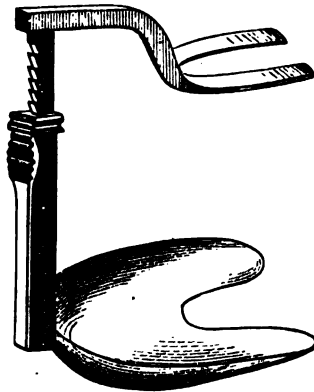

the tooth. But while in some cases this method will accomplish the desired result, in the greater proportion of instances it will prove a failure.

A far better and more efficient method—one recently adopted—is the use of fine rubber cloth, forming with it a coffer-dam; which is done by making a round hole, or series of holes, from two to four lines in diameter through a piece of the cloth, which should be from four to six inches square; draw this over the tooth to be protected and those immediately adjoining; it should be manipulated well up on the neck of the tooth, even beneath the free margin of the gum; if a proper adjustment is made, the saliva will be entirely excluded, and for a far longer time than by any other method now used.

It is often the case, that the finger is too short to reach a desired point, to hold down a napkin, or paper, or hold away the soft parts, or so large as to fill the space inconveniently, obstructing the view or the operation. To overcome both of these difficulties an extension thimble is used; it may be made of silver or rubber, though better of the former. In addition to the uses mentioned it may by having a fine steel point, be used to aid in introducing fillings. (Fig. 51.)

Fig. 51.



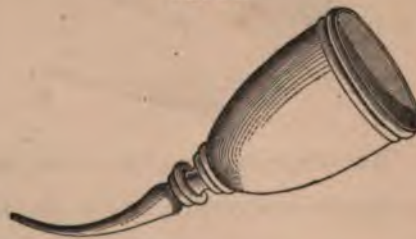

Various appliances have been used for holding away the cheek, keeping down the tongue, and re-

Fig. 52.



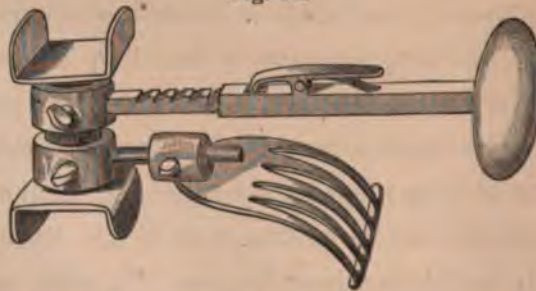

taining the jaws apart. A good instrument, however, for this purpose is shown in Fig. 52.

Filling with Foil.—If non-adhesive gold is employed, it should be formed into blocks, by cutting from four to eight thicknesses into strips one fourth wider than the cavity is deep, and rolling them on a broach suitable for the purpose, into cylindrical blocks corresponding in size with the cavity to be filled, and varying not only in size, but in form and density. The blocks first to be introduced should be largest, followed by those diminishing in size, the last portions being small, dense, conical rolls. Where there is an inward or outward inclination of the walls of the cavity, the first blocks should be cone-shaped. For introducing the blocks, the plugging pliers will be required. The first block is taken up with this instrument, and placed against the posterior wall of the cavity with one end on the bottom and the other protruding from the orifice, and there compressed firmly to its place with the appropriate condensing instrument; and, unless there is some special retaining point, it may be necessary to hold it in its position with a second instrument, till the next portion is added. As the successive blocks are introduced, each is to be thoroughly consolidated, so as to be immovable. The filling is to proceed from the posterior walls to the center. After the cavity has thus been filled to the center, commence in the same manner at the anterior wall, filling from thence toward the center, and

condensing the last blocks by forcing in at their side a small sharp-pointed instrument: the final portion introduced will be the small, dense, conical roll already mentioned. The gold being all introduced, a smooth-pointed instrument or burnisher condenses the projecting portion of the filling till it is perfectly solid, when it is finished with a file, stone and burnisher, in the manner already described. The particular shape of the surface of the filling will be suggested by the form of the antagonizing tooth. If there is nothing to prevent, the surface may be slightly convex; but if there are cusps striking upon the center of the crown, it should be concave.

For dressing down the filling when a concave surface is required, the instrument represented in Fig. 53 is very efficient. It consists of a spherical file, or bur,

Fig. 53.



finely cut, and on a proper shaft or handle; and may be used in the manner of the ordinary bur drill. A variety of sizes and forms should be at hand, in order to operate properly upon fillings of various sizes.

Adhesive Foil.—For filling these cavities with adhesive foil, definite retaining points should be formed in them, or the bottom of the cavity of such a form as to retain firmly in position the first pieces of gold intro-

all around next the walls than at the center, for the reason that a more complete adaptation of the gold can thus be made, than by any other plan. Some, however, advocate the opposite practice; that is, of keeping the filling higher in the center than at the walls, and thus forming an angular space into which to crowd the gold; because the gold is thus kept in more thorough contact with the walls of the cavity; and it is objected that, to add and consolidate the gold to the center, while the edges are left higher, tends to draw them from the walls. This objection, however, has no force, if the gold is thoroughly consolidated as it is introduced.

The cavity is thus filled up, consolidated, and finished in the usual manner. In adding the last portions of gold, great care should be taken to make a perfect border to the filling. Crystal gold may be very advantageously used as a foundation for adhesive foil fillings, as it will retain its position perfectly in a cavity, where foil would not.

Crystal Gold.—The method of filling this class of cavities with crystal gold is very simple. The material should be annealed just before its use, and then cut or broken into blocks corresponding with the size of the cavity to be filled: they may be used as large as will freely enter the cavity; many small pieces will be required to fill up interstices or angles. The

filling may be commenced at the bottom of the cavity, and built up from that to the orifice, the same plan being followed in adapting it to the walls as with adhesive foil, the pieces being passed into the cavity with either the plugging pliers, or a condensing instrument. Each piece should be well consolidated before another is added. For condensing the filling next to the walls, a small wedge-shaped instrument is valuable. In all cases where there is a divergence of the anterior wall, much care is required in order to make a perfect filling; and too much care can not be exercised in perfecting the filling round the border of the cavity. In condensing adhesive foil or crystal gold, the force may be applied almost exclusively in a line with the axis of the tooth; and this is always preferable to lateral pressure.

1st Mod.—Extension of decay along one or more crown fissures. In a case of this kind, the central cavity is first to be opened and excavated, according to the principles already announced. Decay in the fissures is in some cases an extension of this central decay, and at the point of its termination there will be found an acute angle; but in others, it will be the effect of an equal attack all along the fissure, or of an extension from some other point than the central cavity. This modification of decay may terminate either in an acute angle, or in an expansion.

These decayed fissures should be opened up by cutting away any projecting portion of enamel, and the cavities formed with a small chisel-shaped instrument, beginning at the juncture of the fissure with the main cavity, and cutting down to the bottom of the decay in the manner of a mortise, thus cutting out the entire fissure and the acute angle at its termination—the latter an important consideration. In case there is a very considerable expansion of decay at the termination of the fissure, the bur drill may be introduced into it, and the rest of the fissure cut out, as the form of the cavity may indicate.

If blocks are used to fill these cavities, they should be set in and compressed against the end of the fissure, protruding from it sufficiently to admit of a proper finish; and block after block added, till the fissure is filled up to the main cavity. Where there are two or three of these decayed fissures in one tooth, it may be quite as much as can be done at one sitting, to fill them, the main cavity being left for another time. In such cases, the filling introduced at the first sitting, should then be consolidated and burnished, so that it may not absorb moisture till the main cavity is filled, as already described. Much care should be exercised to prevent the gold from overlapping the enamel at the sides of these fissures. In filling this modification with crystal gold or an-

nealed foil, it is better to begin at the bottom of the cavity and build up to the orifice, first completing the fissure, as we have already described, and afterward the main cavity.

2d Mod.—Two cavities on the same crown in close proximity. The thickness of the portion of tooth intervening between two cavities on the grinding surface of the same crown is determined by the extent of the decay and by the form of the cavities; and these two conditions will suggest the method of operation. If this intervening portion is thin throughout, and devoid of vitality, it should be cut away, and the two cavities formed into one; but if it is thick within, though it may be thin at the surface, the cavities should be filled separately. In some cases it is proper to leave a part of it standing, as a sort of ridge between the cavities, though not as a definite partition; in which case the filling would be begun as in two cavities, and finished as in one. In no case, however, when the tooth is living, should this intervening portion remain, if its vitality is gone. The details of the process of filling crown cavities have already been indicated.

SECOND CLASS.—Buccal and palatal cavities of the molars and bicuspid, and labial and palatal cavities of the canines and incisors. In the molars, this class of decay begins either at the margin of the gum, in

the form of a transverse groove, or along the vertical depression on the buccal surface of the tooth, or at its termination. These groove-like decays, extending along the side of the tooth at or near the margin of the gum, are ordinarily not very deep; but they burrow considerably under the enamel, particularly at the side next the grinding surface. In preparing these cavities, the projecting portion of the enamel must be mostly cut away, leaving them but slightly larger within than at the orifice. These grooves, at their ends, are shallow; but in their preparation for filling, they should be cut as deep at the ends as elsewhere, and, when the main part of the cavity is comparatively shallow, deeper. Much difficulty is often experienced in protecting these cavities from moisture while being filled. The rubber coffer-dam when well applied accomplishes the object better than any other appliance; it is in such cases invaluable.

The method of introducing gold in the form of blocks into these cavities, is, to set in the first block at the posterior part of the cavity, and consolidate it, and so one block after another till the cavity is nearly full; and then proceed in like manner with the anterior end, back toward the middle, the blocks, of course, being permitted to protrude sufficiently for the purposes of a finish. For filling with crystal gold or adhesive foil, the method is, to form pits at the end of the groove,

into which the gold is consolidated, and built across from one to the other, and then up from the bottom to the orifice, when it is finished as usual. Care is requisite to prevent the gold from overlapping the tooth. Any projection of the filling, especially beyond the margin of the cervical wall of the cavity, is very objectionable; it would afford a lodgment for extraneous substances. The tendency of which is to produce irritation and decay.

Cavities of this class, which are formed in the depressions of the buccal portions of the teeth, are more easily filled. Often a simple round cavity is formed, which may be entirely prepared with a bur drill. The method of filling these cavities will be readily inferred from the remarks before made. If, however, the decay extends along the depressions, making a groove-like cavity, this should be filled by commencing the introduction of the gold at that side of the cavity next the gum.

1st Mod.—Decay at or near the neck of the tooth, and partially or wholly overlapped by the free border of the gum. In this modification the gum is a great obstacle to the various steps in the process of filling: it is liable to be wounded and to bleed at every touch; it exudes mucus constantly; and it conducts saliva to the parts with great facility. To obviate these difficulties, the gum must be removed somewhat from the

OF DECAYED CAVITIES.

is practicable. This removal of the gum may be made either by pressing away with pledgets of appropriate substance placed in the cavity, or by drawing from it, so as to make pressure sufficient to a sufficient extent, the free margin, which will usually be accomplished by the former method, however, the latter will subject at once: some good hemostatic, such as iron, steel, and tannin, is all that is then required, and the filling immediately practicable. In the application of this application the exudation of mucus, where there is much mucus eliminated, is an important item—and also such a margin of the part that it will not so readily exude saliva. It is, perhaps, preferable in the former method to cut away this free margin, so that the filling will be in contact with the filling after the filling is completed.

In the latter preparation, the cavity is formed and the filling is made. The napkins and paper, if these are to be placed in the precise position, and the filling is retained there. Two or three thicknesses of paper should be laid on the gum up to the margin of the cavity, and kept there during the process of filling, so as to exclude all moisture. In filling cavities of the buccal portions of the *dentes sapientie*,

peculiar difficulties are met with: the decay is frequently found two-thirds covered by the gum; the muscles of the cheek, thick and rigid, lie close against the side of the tooth; and, in most cases of this kind, the view, at best, is but partial. In operating upon these cavities, an instrument for holding out the cheek is required.

THIRD CLASS.—**Anterior** proximal cavities of the molars and bicuspid. This class of cavities in teeth with short, broad crowns, takes place at their necks; but in those with long crowns, and with a diameter less at the neck than at the masticating surface, it begins at some distance from the neck, toward the crown surface, or at the first point of contact of the crowns. In almost all cases of proximal fillings separation of the teeth is required; the method and extent of this will be determined by circumstances. If all the neighboring teeth stand in contact, it cannot be easily accomplished by pressure; in this respect, however, there will be found a great variety; but, if a tooth has been extracted in the vicinity, or there are natural spaces between the others, it can be either in whole or in part. When, however, the teeth stand close together, they must in such case be separated chiefly with the chisel and file. If but one is decayed, the cutting should be exclusively from that. If two are alike affected on their proximal surfaces, it should

be mostly from the posterior surface of the anterior tooth. In regard to the form of the separation effected by cutting, the general practice formerly was to cut down the whole proximal side of the affected tooth, making between it and the adjoining one a V-shaped space, sufficient in extent to admit of free manipulation in all parts of the operation of filling. By thus cutting the teeth, the form is marred, and often to great disadvantage in use, as by it the masticating surface is lessened, and food being crowded into such a space produces very unpleasant pressure. In order to preserve the form and the greatest amount of masticating surface to the tooth, a preferable method is to cut a mortise down from the masticating surface to the cavity of decay, leaving the lingual and buccal sides of the tooth untouched, except, perhaps, a little dressing that may be rendered necessary by the thinness and roughness of the margins. This cutting should extend about as far toward the center of the tooth as the decay has penetrated, and be nearly as wide as the extent of the decay across the tooth. When it is necessary to cut from the whole proximal surface there should be no shoulder or projection left at the neck of the tooth, but the cut surface should be plain from the crown to its termination at or near the neck. The space of whatever form it may be should be large enough to enable the operator

to manipulate with facility, and to see as directly as possible into the cavity.

Cavities of this class are various in form; and they require much skill in their excavation and formation. Great care is to be exercised not to leave any portion of decay in them. By a fatal oversight, decayed dentine is often permitted to remain on that side next to the neck of the tooth; and we have seen fillings that in other respects were good, very deficient here; so deficient, indeed, that a sharp instrument would readily penetrate the softened dentine above them, or even pass between the filling and the wall of the cavity. The removal of the decay from the cervical walls of all proximal cavities is an important particular, neglect of which occasions thousands of failures. This class of cavities at this point should be most thoroughly filled; for it is a point more vulnerable than any other, on account of the facility with which foreign substances are here lodged and retained.

In the formation of these cavities the cervical wall should be made to incline slightly inward, and the lateral walls, if the tooth will bear the loss, made at least parallel with each other; but if that would impair its strength, grooves or pits may be made upon them for this purpose at proper points. When these cavities are large, the dentine is usually all decayed in that part of the cavity next to the masticating sur-

face of the tooth, leaving only the enamel, which by the mode of separating or opening, already described, would be cut away.

Great care must be taken to arrange and dispose the napkins and bibulous paper so as to protect the cavity from moisture during the process of filling. A roll of paper should be placed on each side of the tooth, and on the paper the napkin, properly folded, should be laid, and kept in place by the operator with the left hand, or by the patient with the speculum. The gum between the teeth is liable to secrete mucus sufficient to moisten the work, or to be touched by the instrument so as to bleed; to obviate these difficulties, a wedge of wood, of the proper form, should be driven firmly in between the teeth below the cavity, so as to press the gum out of the way, and thus provide against both contingencies. In addition to these preparations, it will, in many cases, be advantageous to place some appliance between the jaws, in order to keep them apart during the operation; in the absence of anything better a cork may be used. By this arrangement the mouth being propped open, the soft parts are sustained more in repose, and less saliva is eliminated from them to interfere with the work.

With this preliminary the cavity is ready for the filling, which is introduced, if in blocks, as before de-

tailed, beginning with the cervical wall. The caution may here again be urged, not to let the gold overlap the tooth, particularly at the cervical wall. In filling with crystal gold or adhesive foil, special retaining points will be required in this wall, two being generally sufficient, one toward the outer and the other toward the inner lateral wall, on both of which, grooves may be made, if the walls are thick enough to admit of it. If, however, these walls are not parallel, and will not admit of grooves, the crown and the cervical walls should be so shaped as to retain the filling. But in some cases the attachment of the filling is made entirely at the cervical wall; and best by means of three pits, made with the square-pointed drill, at different angles, and in such directions as not to interfere with the pulp. This kind of attachment will serve only for adhesive gold, which is to be very thoroughly consolidated into the pits, making little projections, which are so many anchors for fastening the filling, and built very firmly across from one to the other.

2d Mod.—Decay involving a portion of the masticating surface. There are two methods of filling this modification. One is, to cut down the tooth or the projecting angles, and make a plain, oblique border to the cavity by the V-shaped separation already referred to, and then fill up flush with this border. The

filling will thus exhibit a single, uniform surface, at a considerable angle with the axis of the tooth. When a portion of the crown breaks down in consequence of proximal decay, it is toward the center of the tooth; usually the inner and outer corners remain. If these projections are feeble and liable to be broken away, they should be cut down, and the cavity filled as before described. If, however, they are firm, they should remain, and the cavity, properly formed, may be filled so as to restore the tooth's original form, which in the molars and bicuspidis should be accomplished as nearly as possible, in order that the function of mastication should be perfectly preserved. By properly directed effort the crowns of the teeth can in almost all cases be well restored. Non-adhesive foil is not adaptable to this kind of filling, as it cannot be built in so as to withstand the pressure of mastication. In no case should a proximal filling be left in contact with the adjoining tooth.

FOURTH CLASS.—Proximal cavities of the incisors and cuspidati. If the teeth are not in a crowded condition, and the file is not required by the extent of the decay, separation may be made by pressure; but if the cavity is large, and the walls are thin and friable, cut with a thin chisel and file, only till a good border is obtained about the cavity. Much has been said as to the form of these separations, some recom-

mending that they be larger at the palatine part than at the labial; others, that they be larger at the points than at the necks of the teeth; some, that a shoulder be left at the necks; and others, that there be no shoulder at all. In making these separations, however, the operator must be governed somewhat by circumstances, no general rule being applicable to all cases. The form of the teeth and the extent of the decay, together with the character of the remaining enamel and dentine, will modify the form of the space between them. If the inner wall is thin or broken away,—and it is usually more friable and more broken than the labial wall,—it should be cut off more than the outer; in which case the palatine portion of the separation will be the largest—as, indeed, some prefer to make it in all cases, performing the remainder of the operation from the inside. Almost every operation upon these teeth will require attention and manipulation, in every step, from both the palatine and labial sides, in order to make secure every point. The precise mode of procedure must be determined by the case to which it is to be applied. The most direct approach is always to be employed when practicable.

In some cases separation will be larger at the points of the teeth than elsewhere; as, where there has been a partial fracture at the points. In cutting away to

make the separation, no shoulder should be left at the neck of the tooth that is not to be protected by filling; any projection of that kind is always objectionable: foreign substances lodge upon and adhere to it, and, becoming vitiated, render it very liable to decay. The cutting should always extend entirely beyond the decay, but only far enough to make a perfectly plain border to all the cavity, and should terminate without any projection. It is highly important, in separating the anterior teeth, to make as little alteration as possible in their form. But the preservation of the tooth should not be jeopardized for the sake of maintaining the integrity of its natural form. The first consideration should be to obtain a space sufficient for the purposes of a perfect operation; the second, to have the walls and border of the cavity in such a condition that an efficient filling can be made; and the form and beauty of the tooth should be scrupulously preserved and protected so far as the above requirements will permit.

The excavation of these cavities requires very delicate and skillful manipulation, since they are very readily injured by cutting too much or at a wrong point. All decayed and discolored portions must be entirely removed, as well for the appearance of the tooth as for the permanency of the operation; after which the cavity is to be formed with great care. At

the point of the tooth the dentine often has all been displaced by decay, leaving only the two plates of enamel joined at the edge, and thus forming an acute angle, the obliteration of which is always attended with risk, unless great care is exercised, and in many teeth it is wholly impracticable; and still it is difficult perfectly to fill a very acute angle. The inclination of the inner and the outer walls of the cavity will depend on its size: when it is small or medium, they may be parallel, or, if necessary, slightly divergent; but when large, it is better not to cut much of the healthy dentine from them, lest they be thus weakened. Small grooves, however, are admissible on these walls, near the bottom of the cavity, when they incline to the center, and are generally, in such case, to be preferred to pits. In the formation of grooves or pits for anchorages, the dentine should never be cut through to the enamel; but always dentine sufficient to protect the enamel should remain. More cutting is allowable on the cervical wall than elsewhere, as there is less danger here of weakening the tooth by excavation. In filling with adhesive gold, we may, if necessary, rely exclusively on this part of the cavity for the retention of the plug; and the best method of preparing it is, to make two or three little pits in it at different angles with a fine, square-pointed drill. Another method is, to form two

pits, and make a groove from one to the other. Some operators prepare these cavities by making pits in each of the walls. This, however, is unnecessary, if the cervical wall is properly prepared.

The cavity being prepared, the rolls of bibulous paper or napkin should be placed on the gum inside, and between the gum and the lip; and if the former has been wounded between the teeth, or if it eliminates mucus, a small piece of soft wood or of rubber should be crowded down upon it below the cavity. The gold, prepared as already described, should then be introduced with a small plugger serrated with four points, and somewhat flattened about a line above the point, so as to be freely used when introduced into the cavity. The gold is taken up on the point of this plugger, and condensed in the pits of the cervical wall; which being completely filled, and the gold extending from one to the other, the foundation is ready for the remainder of the filling.

Great care is requisite in packing the gold into these cavities, perfectly to adapt and adjust it to all points, so as to insure its thorough contact with every part of the interior. If the form of the tooth has been measurably retained, and the border of the cavity is even, the surface of the plug should, when finished, be slightly convex, or as nearly the original form of the tooth as practicable; and, in introducing the fill-

ing, reference should be had to this particular. Two-thirds of the cavity may be filled by introducing the gold upon and in the direction of the cervical wall, and the remaining portion filled from the point back to the preceding filling; or, what is probably better, begin at the bottom and fill to the surface, and then finish in the usual manner.

For filling these cavities with non-adhesive foil, the special retaining points already described are not required; but the cervical wall of the cavity is slightly cut under, and the lateral walls so shaped as to secure the filling in place. These cavities are in some cases very difficult to fill with non-adhesive foil, whether in the form of blocks or otherwise, especially where they are large, with the walls inclined to the center, and the tooth bone friable. To force a wedge-shaped instrument into these fillings, for the purpose of condensing them, is inadmissible, since there is thus great danger of breaking the walls of the cavity, and, in many cases, of moving the filling from its place.

1st Mod.—The palatal wall broken away. Fractures of this kind assume different forms; sometimes triangular, extending from the border of the cavity toward the center of the tooth, and terminating in an acute angle; and sometimes the border of the cavity is broken away irregularly, or so as to form part of a circle. When a triangular notch is broken out of the

wall, the operation of filling may be performed in one of two ways: If the portions of the wall remaining at each side of the fracture are thick and firm, they may be left, and the cavity filled, so as to restore the form of both the proximal and the palatal surface of the tooth, the latter being thus restored with gold to the extent of the fracture or notch. If, however, the remaining portions of the wall are frail, they should be cut away till a border is reached sufficiently firm to sustain the filling. Such cutting will leave the notch of a circular form, and, in many cases, will remove almost the whole of the inner wall of the cavity. As the decay extends toward the center of the tooth, owing to the concavity of its palatal surface, this wall becomes very thin and easily broken, this rendering it necessary to cut it almost all away; but, in all cases, the excavation should be such as to leave a definite wall, though it be but slight, all along that part of the cavity. In such a case, good retaining points must be made in the cervical wall, since the permanency of the filling will depend almost entirely upon these.

The surface of the filling, when finished, may be slightly convex from one lateral wall to the other; the palatal portion of the surface, from the point of the tooth to its neck, will partake of the curvature of the border of the palatal wall; but the anterior portion will be only flush with the anterior wall. Much care

is requisite to give these fillings a perfect finish, on account of the irregularity of surface, this, in many instances, being both convex and concave. As a material for filling these cavities, adhesive gold is much to be preferred. Indeed, in many of them it is impossible, with non-adhesive gold, to make a perfect filling, because they have no general embracing form. In such cases, the filling should be introduced from the palatal side of the tooth.

2d Mod.—The labial wall of the cavity broken. The fractures of this wall are of various forms, and in extent corresponding with the amount of decay and the friability of the enamel. There is sometimes the triangular notch, extending far toward the middle of the tooth; and sometimes there are two or three small notches; and still in other cases, almost the whole of the wall will be broken away from the point to the neck of the tooth. When there is simply a notch in the enamel, it is important for the appearance of the tooth to fill it up; and when there is any prospect of success, the remaining portion of the wall being retained, the operation is to be performed as already described for the palatal wall. It will, however, in many cases, be necessary to cut away part of the remaining portions of the wall, leaving the general form of the border somewhat circular; though the notch form, in some instances, is not wholly obliterated.

In filling this kind of cavity it is desirable to restore as much as possible the form of the tooth. The filling should be built out from the border of the wall almost to a line with the tooth's original proportions, so that the whole surface of the filling will be convex; and should be finished with great care, the Scotch-stone or stipple finish being preferable for that part exposed to view.

3d Mod.—The cavity extending almost to the point of the tooth, and terminating, or cropping out at the surface. In the preparation of this cavity, that part next the point of the tooth should be cut in enough to form a definite wall there, and to give room for sufficient thickness and strength in that portion of the plug. Many operators attempt to fill this kind of cavity without such precaution, terminating that part of the plug in a thin edge. This method is very objectionable; for the thin edge will become more or less separated from the tooth, and foreign substances will be forced under it, and, becoming vitiated, induce decay. Indeed, a defect of this kind is a sure precursor of the destruction of the filling. The introduction and finish of the filling in this kind of cavity are the same as first described for this class; and the admonition may be repeated, that there be left no thin overlappings of the filling that may become changed in position.

4th Mod.—The cavity large, and the lateral walls thin and friable. In this kind of cavity the dentine is almost entirely removed from the lateral walls, leaving little else than the enamel after the excavation of the decay. These walls will, of course, admit of no cutting for the purpose of giving them a more desirable form. The cervical wall must be shaped with special reference to a retention of the filling, to consolidate which the requisite pressure must be applied almost exclusively toward this wall. It requires extreme care to condense the gold in cavities of this kind and adapt it to the lateral walls without fracturing them; and various methods have been suggested to prevent such an accident. Pluggers with very fine points are recommended, as consolidating the gold with much less pressure than would be necessary with large-pointed instruments. But it has been maintained that a perfect adaptation of the gold to the inner parts of these walls is not important, provided the adaptation at the border is perfect. It is certain, however, that a filling thus imperfectly adapted, is not so good as though the gold were in contact with all points of the cavity; and besides, the liability of fracturing the wall is just as great in consolidating at the border as within. The walls may be sustained by enveloping the tooth to the borders of the cavity with some material perfectly adaptable to it, and capable of resisting

the force applied in the process of consolidation, as gutta percha or plaster of Paris. If the former is employed, it should be softened by warming, moulded upon the tooth, and then permitted to harden. The hardening may be facilitated by throwing cold water on it from a syringe. It is then to be trimmed even with the border of the cavity, so as to admit the filling. If plaster of Paris is used, it should be the best article. Yet gutta percha is to be preferred. But a better protection than either may be made of cheo-plastic metal, taking an impression of the tooth, and from that moulding the shield; and this material is always to be recommended in extreme cases. In these fillings, when the enamel is clear and translucent, the gold will be visible through it. To obviate this difficulty, some appropriate substance may be placed between the outer wall and the gold—some substance that will restore the natural color of the tooth. Quill, horn, paper, and asbestos have each been employed for this purpose. Horn is, perhaps, the best material, as it can generally be selected of a suitable color. A thin lamina of this may be obtained by pounding a piece of the horn for a few moments, till a layer is detached; which may then be dressed down to the proper size, softened in warm water, and placed in the cavity next to the outer wall, yet so as not to extend quite to the border. The presence of this

substance makes the operation of filling a little more complicated; but the horn being softened, is easily pressed to the side of the cavity and conformed to it; and it may be made to retain its place, when first introduced, by touching it at one or two points with some adhesive material; or it may be made very soft, adjusted in the cavity, and then conformed completely to the wall by a temporary filling of gutta percha, which, after having chilled and stiffened, may be removed, leaving the horn thoroughly adapted and ready for the gold.

Another method, which in many cases is preferable to either of the above is, after the cavity is formed and thoroughly cleansed, to fill it with os artificis and after it has become hard, cut it out, leaving enough to constitute a good lining and support to the walls. The natural color of the tooth may be imitated so well restored and maintained as to elude detection; at the border of the orifice the gold comes in contact with the dentine or enamel. In almost all cases of thin weak borders, the gold may be built on and over them, so as to form a protection against fracture or undue wear. The overlapping portions should be made so thick as not to be displaced or moved.

The loss of a portion of the cutting edge of the cisors by extensive decay is often met

PROXIMAL CAVITIES.

When the structure of a tooth is good, it is not difficult to fill a proximal cavity with gold. In order to insure the best anchorage, in such cases several points of contact between the gold and enamel should be secured. The gold should be placed toward the neck of the tooth, so as to afford the best anchorage; and, if possible, a groove running out from the crown of the tooth. Short crowns present the greatest difficulty in an operation; indeed, upon long thin crowns, such an operation is not practicable; and, generally, the gold presents a contrast in color with the natural color of the tooth, objectionable. In the operation of filling a proximal cavity, the object should be such as to secure the anchorage of the portions of gold of which the filling is composed. With good attachment of the gold, the tooth, if well and in good condition, and the filling is made in the golden portion of a tooth, may be removed to the desired extent without danger of the tooth being cut or broken down. The finish of the filling has already been described for fillings in general.

Proximal cavities of the superior proximal cavities of the upper teeth. These are separated like anterior cavities, except that, ordinarily, to open them, the filling is cut from the tooth, on account

of the greater difficulty of approaching, inspecting and operating in the cavity. The same general principles are applicable to the opening of this class of cavities, as to that of the third class, except that pressure cannot be as frequently employed, since the cavity will not be as well exposed by this as by cutting, nor rendered so easy of approach. Indeed, in operating on these cavities the use of the mirror is often necessary, it being impossible to obtain a direct view into them, after having cut away all that it is admissible to remove. This difficulty is almost wholly obviated by the method of working through the masticating surface of the tooth into the cavity of decay, as already described. The accessibility of these cavities will depend on circumstances; such as the location of the tooth, its inclination, the size of the mouth, the flexibility of the muscles, and the ability of the patient to open the mouth and keep it open. Generally, in operating on these cavities, for the removal of decay, for the formation, and the filling, curved instruments will be required; but their curvature should not be greater than the necessity of the case demands.

The cavity, during its preparation, must be frequently examined. Its general form, and the size, kind, and location of the retaining-points will be the same as in class third. The lateral walls, if the cavity is not too large, should be made parallel with each

other; the undercutting at the crown wall will be less than in anterior proximal cavities; and the cervical wall should have the same general form as in other cases. In this latter there should be made, at different angles, pits for retaining-points—three, if the tooth is a molar, and two if a bicuspid. For making these pits, Merry's drill will be found more convenient than any other instrument.

Preparatory to introducing the filling, the same appliances should be used to protect the cavity from moisture that have been indicated in modification first of class third. Crystal gold makes a better beginning for these fillings than foil; and hence the retaining-points should be filled up with it, and an attachment made from one to the other; on which foundation adhesive foil may be built, almost up to the crown wall of the cavity, and then the remaining portion filled from the bottom to the orifice, when the separation has been made by a V-shaped space, the filling should have a single plain surface, which will be at a greater or less angle with the axis of the tooth, according to the greater or less portion cut away in the separation. It is impracticable to build these fillings up as some of those in the anterior proximal cavities may be, because of the difficulty of thoroughly consolidating and finishing their proximal portions, especially near the neck of the tooth; though the

difficulty is somewhat obviated by placing a piece of polished metal, of the proper thickness, back of the cavity, against the adjoining tooth, introducing the filling, and consolidating it firmly up to this piece of metal: the lost portion of the crown being thus restored, the metal is then removed, and the filling dressed off and finished in the manner described heretofore. But when the opening is made by cutting in, from the masticating surface, the entire opening, made in the tooth, both by the decay and the operation will be completely filled, and the form of the tooth entirely restored; the filling will then present a proximal and crown surface. When the teeth, molars and bicuspid, are decayed upon their contiguous sides, the cavities in both may be prepared as already described, the proper separation and excavation having been made, both are filled together, the gold extending across the space, and after being filled up flush with the masticating surfaces, the separation is effected by dividing the gold with a separating file: thus, each cavity is completely filled and there is always gold enough upon the proximal parts to secure a complete finish. This method is not always practical, as for instance, when there is a large space, or when it is not desirable to fully restore the form of each tooth, but in some cases it may be used with decided advantage. The labor, tedium,

and difficulty of manipulation are increased the farther back in the mouth the decay is situated. The modifications of this class are the same as those of the third class of cavities, and, except the second modification are susceptible of the same methods of filling.

Special Cases.—The first case that we shall consider here, consists in a complication of proximal decay with decay on the buccal or palatal portion of the tooth, thus undercutting one of the crown angles. Sometimes these decays are on both sides, in the form of transverse grooves, meeting at the corner of the tooth. In such cases, if the pendent crown angle of the tooth is firm and strong, the cavities may be formed in the proper manner, and filled without interfering with the masticating portion of the tooth at all; but, if the pendent portion is friable, it should be cut away, and the corner built up with gold. The method of forming the part to be filled will depend on the extent of the decay. When this is large, a greater number of retaining-points will be required than when it is small; and these should be located at such parts as will make them most tenacious of the gold, and least subversive of the strength of the tooth. The filling may be built up so as to restore the original form of the tooth, thus presenting three surfaces, the proximal, the buccal or palatal, and the masticatory; or, it may be made with a single

slightly convex surface, adapted and finished most completely at all its borders. This kind of filling can be made only with adhesive gold.

The palatal portion of the crown broken away, leaving the outer portion standing—nerve not exposed.—The tooth, in such case, is decayed away so that the floor of solid dentine is near the margin of the gum, the labial third of the crown still standing. The decay having been all removed, four or five little pits should be made on this floor, as near its circumference as practical; and a small groove may be cut from one of these pits to another all round near the edge of the floor. Then two little pits should be made at the base of the standing portion of the crown, if practicable, without interfering with the pulp, provided it is still living. The decayed part thus prepared, a sufficient shield, in the form of paper, folds of napkin, or the rubber-dam which is preferable, is to be thrown round the tooth, to protect it against moisture during a protracted operation: in this particular great care is necessary.

For building up a crown of this kind, only adhesive gold can be used; and this should be of the best preparation, and in the most perfect condition, since it is important that the different portions of the filling be most thoroughly united. The instruments employed in the operation should be of the best kind

In addition, the serrate points being
 though not too long: those with
 points may be advantageously used
 But care must be exercised
 be turned; for when that is the
 is liable to displace the portion
 break up its first attachment during
 vibration; and when this is broken,
 can not again be made to adhere as

ing thus in readiness, the retaining-
 be filled, the gold extending from
 which is then to be built all over
 the part to be restored, projecting a
 periphery, and being perfectly con-
 and kept somewhat higher round the
 the center. The gold should be built
 till the crown is large enough.
 to give the desired size and form. In
 the aim should be, to restore as perfectly
 lost form of the tooth. The adaptation
 to the standing portion of the crown
 complete; imperfection in this respect
 appearance of the work, and jeopardizes
 of the operation.

Usually the crown of a molar tooth is found
 all round, almost to the margin of the

gum, the pulp having previously receded so as not to be exposed. It is, in such case, desirable to restore the lost portion of the crown, and make a masticatory surface such as shall antagonize properly with the teeth of the opposite jaw. As yet, there is no other method of accomplishing this, than by building it up with gold—adhesive gold foil or crystal gold. In the preparation for this crown of gold, the edge should be dressed smooth and even all round the tooth; then six or eight deep pits should be made at different angles about on the base thus prepared; and they should be bored with a drill larger than is commonly used for retaining-points. These pits may be slightly enlarged within. The method of building up the crown is just the same as that described for building up part of a crown, the pits being first filled, then joined together, and the gold extended all over the part to be covered by the filling. In extending the gold from a retaining point or points, it is necessary to build up to a considerable thickness above the orifice of the pit. The portion of gold extending along on the tooth from the pit, should be quite thick and firm, so as not to curl up from its position, on the addition of subsequent portions. Every particle of gold, indeed, should be so manipulated, that it will securely maintain its first position. The permanency of the operation will depend very much upon this

precaution. The gold should extend somewhat beyond the circumference of the tooth all around, in order to a thorough adaptation and finish.

The foundation thus prepared, and kept free from moisture, the crown is easily built up by the ordinary method of packing the gold. Any desired shape can be given to this artificial crown; but, of course, that which most nearly resembles the form of the natural crown, is in all cases to be desired. The masticating surface of this gold crown is to be formed from the indications given by the antagonizing teeth. Such crowns will wear for years, and perform all the functions of the natural organs. Artificial crowns of this kind have been attached to the tooth, by screwing into the pits small pieces of gold wire at different angles, and then building up round and between them with the gold foil, on the principle already described, thus making these wires serve as so many anchors for fastening the work. This, however, is a less efficient method than the one first described, since there is no cohesive attachment of the foil to these gold anchors, and it is retained in place only by the mechanical arrangement of the wires; but by barbing or roughening them, or giving them abrupt curves, they may be made to retain the crown well, if it is thoroughly consolidated and united. But the method of anchoring with foil, as before observed, is

always to be preferred, since by this there is a welding of the entire mass, and an anchorage, too, quite sufficient in all cases to retain it in its place.

Filling large cavities on the labial surfaces of the superior incisors.—These cavities are usually superficial, and frequently co-extensive with a considerable part of the surface of the tooth. A method of filling them, somewhat novel, though not without merit, has been introduced to the notice of the profession by Dr. Volck, it having been first suggested to him however, by Dr. Maynard. It consists in filling up the cavity principally with a piece of enamel, as near the color of the tooth as possible. The cavity, when nearly round, should be formed with a wheel bur of the proper size; and after having been thus reamed out, a slight under-cutting should be made all round with an excavator. Then a piece of enamel being selected, it is dressed to a proper thickness, which should be slightly greater than the cavity's depth, and to a perfectly circular form, its size being such as to let it drop, with a little play, into the cavity, and the edge of it being beveled from without. For fastening this in the cavity, roll a strip of several thicknesses of gold foil round its edge, and add as much as can be forced in with it; set it all in place in the cavity, and then condense the gold down into the groove all round with a thin-pointed plugger, more gold being

added, if necessary, to fill the groove completely full. Afterwards, with the file, stone, and burnisher, dress off the whole to a proper level with the surrounding tooth, finishing very carefully with the burnisher. The unsightliness of a large gold filling on a front tooth is thus obviated, no metal except that composing the ring of attachment in the groove being exposed to view. It is a beautiful operation, and one whose successful accomplishment will require considerable constructive talent and skill.

CHAPTER VIII.

PATHOLOGICAL CONDITIONS.

HITHERTO, in our consideration of the treatment of caries, we have postponed the subject of the vitality and pathology of the teeth altogether. It now remains to describe the diseased conditions to which the teeth are subject, and the treatment which those respective conditions indicate. This is an important department of the practice, since upon skill in this, as well as upon the manner of performing the work, the success of the operation depends.

Premising that our remarks on this branch of the subject are predicated on the fact admitted, that the teeth possess vitality, we proceed to consider the pathological conditions to which, in common with all vital tissues, they are liable. There is but one diseased condition of living dentine, anterior to decay, that presents any considerable difficulty in the ordinary operation of filling teeth, and that is, inflammation, or exalted sensibility. This condition was referred to in the remarks on the treatment of caries, as being one that most generally accompanies decay of the teeth. Whether or not this affection is real inflammation, is

a point that has been considerably controverted; and the assertion has been made, that it is of no consequence whether it is or not, provided we understand the true method of treating it. This, however, is not to be so readily conceded; for the confession that we do not know what to call a thing, generally implies an ignorance of its character and phenomena; while the term *inflammation* conveys a more definite notion, the phrase *exalted sensibility* is very vague in meaning. That it is true inflammation, is the opinion of our best dental writers.

The dentine is endowed with the functions of absorption, nutrition, and secretion—characteristics that always imply a susceptibility of inflammation. In inflammation of the soft parts, there are present various indications; as, pain, redness, swelling, and increased heat. But in dentine, on account of its peculiar structure, all these indications can not be manifested: for instance, redness, since the red globules do not circulate through it; nor swelling, since the structure is too dense; nor perceptibly increased heat, since the circulation is of too low a grade. But, one of the most definite indications of inflammation, namely, exalted sensibility, is present here in all its force. And there are various other circumstances that indicate this condition to be real inflammation: the same irritating causes that induce

inflammation in the more highly organized parts, occasion it in the living dentine; this condition of the teeth is always affected by a general inflammatory diathesis, and their sensitiveness, when there is this general tendency to inflammation, is always increased, and local treatment in such case will commonly be inefficient; a modification of such a condition of the system produces a very corresponding change in the affected teeth; and those remedial agents which are employed in the topical treatment of inflammation elsewhere, are successfully used in the treatment of inflamed dentine. From all these circumstances we infer that this affection of the teeth is a real inflammation.

As it has been already remarked, the only definite and direct indication of inflammation of the dentine, is exalted sensibility; though this is not an immediate consequence of that condition, independent of external circumstances; for the pain resulting directly from inflammation in the soft parts, is not experienced here, by reason of the low grade of vitality and the feeble circulation. But the teeth, in a state of inflammation, will suffer pain when subjected to sudden variations of temperature, whether induced by the air, by fluids, or by any hard substance; and when subjected to the influence of agents that irritate the nerve-tissue anywhere, such as acids, some

alkalies, salts, &c. In regard to degree, extent, and location, this affection exhibits a variety of manifestations; in degree, from the most mild to the most intense—sometimes fixed at a uniform pitch of pain, and sometimes passing through the gamut of torture up to the most acute anguish. The character of the affection is modified by differences in the organic structure of the teeth, those most vascular and most highly organized being most readily and most extensively involved; and therefore the teeth of the young are generally more liable to it than those of the old. So, too, persons of a plethoric or a strumous habit, as well as those in a febrile condition, are peculiarly predisposed to this affection. Sometimes irritation or disturbance of other organs of the system, sympathetically or secondarily induce inflammation of the dentine. Uterine irritation frequently does so; and hence, during pregnancy or a protracted suppression of the catamenia, the teeth are very liable to be thus affected, and, if decayed, to become very sensitive.

Inflammation of the dentine will sometimes be exhibited in various degrees in different teeth in the same mouth at one time. This is owing to differences in the organic structure of teeth developed at different periods of life, to differences of their location in the mouth, and to differences of exposure to

those agencies which are apt to induce the condition. As to the extent of this inflammation, it may be confined to a thin lamina of bone immediately beneath the decomposed portion, or may extend deep into the body of the tooth, and, indeed, in some cases, pervade the dentine of the entire crown. This latter extent, however, it is not likely to have, unless there is a general predisposition: if it is produced by local causes, it will not, in general, penetrate very deeply into the dentine. Most commonly, the greatest sensitiveness is at the union of the dentine with the enamel; but, sometimes, it is confined to a small point within the cavity, either because there is a concentration of nerve-fibrils there, or because there has been a determination of the irritating influences to that point—the former being probably the more frequent. The greatest sensitiveness, as already remarked, is generally at the surface of the dentine, because that is the termination of the nerve-fibrils which ramify the dentine, and wherever nerve-fiber terminates, there always we may look for exalted sensibility. Hence it is, that decay of the teeth is often found to be more sensitive in its incipient stages, than when it has become more advanced.

Treatment of Inflamed Dentine.—There are several methods of treatment that may be employed to remedy this condition. In many cases, where time

alkali, and the removal of all irritants, will enable the tooth to return to health. All the pulp should be removed from the cavity, and the cavity withdrawn or neutralized by a filling, and the cavity filled with some non-conducting substance entirely to exclude all contact with the rest of the material may be Hill's or the like, and this, in the property of being a non-conductor, is superior to any other;—or, in the case of a tooth of gold; but, when either of these is used, the purpose of such temporary fillings should be to protect the sensitive dentine. The necessity for a restoration of the tooth, after this treatment, will be much lessened. The cases susceptible of this treatment are those in which there is no necrosis, in which the vitality is still creative power vigorous. When fillings are made of metals, the patient should be protected from sudden changes of temperature; such fillings, in case they are made of short time, a lock of cotton saturated with gutta percha and chloroform, or of gutta percha and chloroform, which the vitality is low, the

affection chronic, the exciting cause highly irritating, and the general diathesis inflammatory, nature, unaided will not affect a cure. In such circumstances, therapeutic treatment is indicated. The agents employed in topical treatment may be divided into two classes: first, resolvents, or those which have for their object an entire restoration to health of the part affected; and second, escharotics, or those which have for their object the death of a portion or all of the diseased part. The former class of agents is of course preferable, when the object can be promptly accomplished by their use, and especially preferable to those agents which endanger the vitality of the whole tooth. In very many cases in which topical applications are indicated, constitutional treatment is also required; and this should be of an antiphlogistic character. The immediately adjacent parts, too, as the gums, the mucous membrane, etc., should be carefully regarded. Indeed, treatment of the gums by counter-irritation, depletion, and various preparations, such as the conditions may indicate, will often be found pre-requisite to a successful treatment of sensitive dentine by topical applications.

There are very few agents used simply as resolvents. The properties characteristic of this class of agents are tonic, stimulant, sedative, and astringent. Tincture of capsicum may fitly represent the stimu-

lant; Peruvian bark, and gum myrrh, the tonic; tannin the astringent; and opiates the sedative principle. Astringents, stimulants, and sedatives all tend to counteract inflammation. The agents of this class are not very extensively used in the treatment of dentine, not because they are not ultimately efficient, but because their action is less vigorous than that of some other agents. When, however, time and circumstances will permit, mild treatment, if efficient, is to be preferred.

But there are many cases in which, for want of time, something more rapid in its action is required. Of this character is the second class of therapeutic agents, namely, escharotics, or those which, by their action, destroy a portion of the tissue with which they come in contact. It may be well to notice, separately, the preparations commonly used for this purpose.

Tannin, or Tannic Acid.—This is the active principle of vegetable astringents, and is found most abundant in nutgalls. It unites with albumen, fibrin, and gelatin, forming with them insoluble tannates. Its medicinal influence is almost necessarily topical, since the promptness of its action on albuminous substances, and the insolubility of its compounds with them, prevent its admission into the general circulation. The action of tannin on dentine has been

already explained. Either its aqueous or its alcoholic solution may be employed, the latter being the better and more convenient preparation. It is however recently used by solution in creosote and glycerin, which constitute very valuable preparations. Where tannin is applied to dentine, there is formed a tannate of albumen, which, being insoluble, protects from irritation, and probably incites to healthy condition, the living parts beneath it.

Creosote, or Carbolic Acid.—Formerly, creosote was obtained by distillation of wood, and differed somewhat from that in present use, which is prepared by distillation of coal tar. It dissolves freely in alcohol or ether, and sparingly in water; its action may therefore be modified by dilution. Creosote produces its caustic effects by its affinity for albumen and gelatin, with which it forms insoluble compounds; and from its *modus operandi*, it is evident that the popular opinion that it promotes decay of the teeth is an error.

Nitrate of Silver.—This salt is a powerful caustic, whether applied to soft parts or to bony tissue. Its action is somewhat complex. Nitric acid is liberated by the decomposition of the salt, when in contact with organic matter. Nitrate of silver has a strong affinity for albumen, uniting with it without difficulty; and the compound thus formed, is soluble in nitric acid. When the nitrate is applied to the skin, the immediate

lation of the salt
 to this section, res-
 ults in the liberation of
 an atom of this set
 of nitric acid,
 acts promptly on the
 destroying its vitality
 which takes place, and
 of the salt, and the
 of the acid, also acts
 section. The compound
 the organic constituents
 with a few substances,
 subjacent parts: and the
 oxide on the surface, it is
 ional protection. The in-
 above mentioned, prevents
 by the dentine, and ren-
 ssarily superficial. When the
 anion with it of an equiv-
 of the dentine, no further
 . The compound formed by
 illution of the nitrate, and
 great a quantity, there may
 sence than is desirable or at all,
 as free nitrate remains in
 the insoluble compound is not

precipitated, and the surface is therefore exposed to the continued action. It is preferable to employ the nitrate in the solid state, or, when this is not practicable, in a concentrated solution and small quantity, rather than in a copious dilution and repeated application.

From the observations already made, it is quite evident that no harm can result to the tooth from a proper application of this agent, beyond the portion of it immediately acted upon. The nitrate can not be absorbed by dentine, but it stimulates the subjacent dentine to more healthy action; though some maintain that it is not as efficient in this respect as some proper chlorid. It acts to a greater depth than tannin or creosote, but not so deep as chlorid of zinc, nor with so much pain. Great care should be exercised that its contact be permitted no further than its action is desired.

Chlorid of Zinc.—This agent has been extensively, though much less now than formerly, used in the treatment of sensitive dentine. It exerts an antiseptic and disinfectant, as well as an escharotic influence. In its operation it decomposes, the chlorine uniting with the animal and the calcareous elements of the dentine. It is milder in solution than in solid, and less efficient and less painful. It is soluble in water, alcohol, ether, or chloroform. The ethereal

The *subnormal* solutions are, in their action, less powerful than all the forms in which this chlorid is employed. The union of this agent with the gelatinous constituent of the tooth is also more prompt in solution than in solid. The ether and the chloroform may diminish the pain by their anæsthetic influence. In the use of the chlorid or any other active caustic, it is important to bear in mind the exalted vitality which attends its application; and the operation should be immediately performed. In the teeth of young persons, or those in which the animal constituent largely predominates, the vitality will be more readily aroused than in those of an opposite texture, and the change, too, will be greater. If the inflammation is confined to a thin lamina, it will be almost instantly allayed by the application of the chlorid, and the cavity may be excavated, as though there had never been exalted sensibility; but if the operation be delayed any considerable time, the tooth will not be found in a worse condition for excavating than before the application. The remarks on absorption under the head of *nitrate of silver*, apply with equal force here: there is not the least danger from its use; indeed, there can be none; even when the chlorid is applied to the soft parts.

Preparation of Gold.—Of this preparation the ether solution only has been employed. This acts with

great promptness on the dentine, forming an insoluble compound with the gelatinous elements, and the chlorine of it forming also a combination with the calcareous portion. On account of the promptness with which this agent operates, neither the pain nor the disturbance of the subjacent parts caused by it, is great. This substance is very liable to decomposition. By exposure, to air or light, the gold is precipitated in the metallic form. But, protected from these, it may be preserved for a long time. This agent will not be absorbed by the dentine.

Arsenious Acid.—The *modus operandi* of this agent is involved in obscurity. In regard to its topical action, Professor Bache, says: “Arsenious acid, when it produces the death of a part, does not act, strictly speaking, as an escharotic; it destroys the vitality of the organized structure, and its decomposition is the consequence. The true escharotic acts chemically, producing a decomposition of the part to which it is applied; a state incompatible with life.” Pereira says: “Though employed as a caustic, yet the nature of its chemical influence on the animal tissue, is unknown; hence it is termed by some a dynamic caustic.” Its escharotic power certainly bears no proportion to its devitalizing power; but it is probable that it forms definite compounds with some of the constituents of living tissue; and if so, these compounds appear to be

readily and rapidly decomposed, so that the acid becomes again free to attack, with similar results, the subjacent parts. The topical application of arsenic is liable to be followed by constitutional effects. .

All dentists are aware of the fact that a tooth-pulp may be destroyed by arsenic, through a wall of considerable thickness. To accomplish this, the agent must in some way penetrate the substance of the dentine; and its vitality is destroyed so far as it is thus penetrated; indeed, the vitality of the whole crown of the tooth, both dentine and pulp, is often destroyed by the use of this remedy, applied even to a small cavity. Exalted sensibility of dentine is subdued by this agent, more by its devitalizing than through its chemical energy. It is soluble in creosote and similar oils, and, to a considerable extent, in alcohol and water. It is absorbed much more rapidly when applied in solution than in solid; and the more vascular the dentine, the more rapid and extensive will be the absorption; and on this account there is great risk in applying it to the teeth of young persons, or to any teeth that are highly wanting in density; indeed, it will destroy the vitality of very dense teeth. The manner in which it passes into the dentine, is not very definitely understood. It is very certain, however, that in more highly organized parts, it is carried through by the circulation, and

also may be taken up by imbibition. In either of these ways it may pass into the dentine, and so far as concerns the results, it matters not in which way. It is enough to know that there are well defined cases of its specific effect on the constitution, after having been applied to toothbone—demonstrating that it must have been taken up by the circulation; and also cases of its manifest effect on the periosteum in a short time after having been applied to the cavity of a tooth, the pulp of which is dead—thus proving that it must have been absorbed by imbibition.

If arsenic is ever employed in the treatment of sensitive dentine, it should be suffered to remain in the cavity but a short time—from one to three hours—and then the part with which it was in contact, should be very thoroughly excavated: and in deciding in what cases it is proper to use it, there is need of careful discrimination as to the tooth's structure and density; for injurious results have sometimes followed its application, notwithstanding the utmost care; if it has once been absorbed by the dentine antidotes will avail nothing. On the whole, therefore, it is better to refrain from its use altogether in the treatment of sensitive dentine.

Alkaline caustics have been, to some extent, used for the treatment of this affection. A preparation made after the following formula, is said to relieve

some cases very promptly : take Canada balsam and slacked lime, and, having made them into a paste, fill the cavity partially full with it, and permit it to remain until the object is accomplished.

The sensitiveness of dentine may be obtunded by thorough friction on the affected part with a smooth burnisher. This method, however, is applicable only to those cases in which there is room to use the instrument. On the surfaces of the teeth, where there may be sensitiveness, it is very applicable and very efficient. Simple pressure, without friction, it is suggested, will accomplish the same object; though pressure and friction combined, are doubtless more efficient.

CHAPTER IX.

EXPOSED PULPS.

USUALLY, when the pulps of the teeth are exposed, it is in consequence of decay, but sometimes of a gradual wearing-down of the organs in mastication. When the pulp of a tooth is found exposed, the course of remedy to be pursued, will be indicated by the following considerations:—

1st. The constitution and the vital energy of the system.

2d. The condition of the mouth and teeth.

3d. The condition of the pulp.

4th. The size of the orifice at which it is exposed.

5th. Whether the exposure is of recent, or of remote origin.

6th. If in a tooth of more than one fang.

7th. The position of the tooth in the mouth, and that of the decayed cavity in the tooth.

The propriety of attempting to preserve the vitality of the pulp after exposure, has been questioned. Some take the position that after the development and formation of the tooth, the pulp is no longer of any use, and may, without damage, be dispensed

with; while others maintain that, when the pulp is destroyed, the tooth is no longer of any value. The truth is, perhaps, a medium between these extremes. The pulp of the tooth is valuable in the economy, or nature would dispense with it. Analogy teaches that it would not be retained longer than it could subserve some beneficial purpose. But it is also true, that a tooth may be retained and perform its proper function for a long time after the destruction of its pulp, notwithstanding it is in a less perfect condition; though it is always desirable to preserve the life of the tooth when practicable; for the crown depends on the pulp for its vitality, and living dentine presents more resistance to decay than dead; besides, a dead tooth never exhibits the bright, life-like appearance of a living one. The parts about a dead tooth, too, are far more liable to disease than those about a living one. These are only a few of the considerations for retaining the nerves of the teeth.

It has been maintained that the structure of the tooth-pulp is of such peculiar character, and so susceptible of diseased action, that after it has become affected, though but slightly, it can not be restored to a healthy condition. We see no ground, however, for such an assumption, except it be in the imperfect treatment which this organ so frequently receives; for the fact of its delicate structure does not neces-

sarily imply an impossibility of restoring it from disease. The pulp of the tooth is endowed with such functions as ordinarily render living tissue susceptible of treatment for abnormal conditions; as circulation, nutrition, absorption, and a distribution of nerves. The success attending the methods of treating exposed pulps, practiced by the dental profession during the last few years, is a source of more encouragement than a thousand theories.

Treatment of Exposed Pulps.—In cases where the conditions are favorable,—the constitution good, the pulp but recently exposed at a small orifice, and in a healthy condition, treatment may be instituted with considerable certainty of success. If there is no inflammation or irritation, therapeutic treatment is not indicated; but the decay should be removed and the cavity formed without wounding the pulp, if possible; though a slight wound is of no serious consequence; for immediately after the hemorrhage ceases, the operation may proceed as though the pulp were intact. There have been suggested various methods for protecting the pulp in cases of this kind: formerly, the capping of pulps was very extensively practiced; by which a shield was thrown over the exposed point, so as to prevent the filling from coming in contact with it. Various materials have been suggested and used for caps; but gold and lead have

been chiefly used for the purpose, especially when the object was to form an arch, over the point of exposure. These caps are cut out of thin gold plate, or thick sheet lead, of the proper shape and size, and stamped with a convex punch, thus receiving such a concavity as fits them for covering the exposed pulp without touching it. A little groove, of depth sufficient to hold the cap and prevent it from being displaced by the introduction of the filling, may be made in the dentine all round the orifice of exposure. The cap is then to be adjusted to its position in the cavity, having been previously touched round its edge with adhesive wax, the filling is then introduced in the usual manner, carefully, so as not to displace the cap; and if this is of lead, great caution is to be observed in condensing the filling above it, since it will be easily compressed.

The therapeutic influence of lead on exposed pulps is supposed by some to be definite and decided; but, though lead is a less perfect conductor of heat, and in this respect is better than gold, and though, in the capacity of a pulp-cap, its indestructibility is probably quite sufficient, yet, if no change takes place in it, it is not very apparent how it exercises any therapeutic action on the pulp. Experience, however, proves that the success is quite as good in the use of lead caps as in those of gold; and the former are more easily applied.

Another method of shielding an exposed pulp is, to form an arch over it by the filling. This operation is performed by beginning the filling at that side of the cavity most easily approached, building on the gold from the points of its attachment almost to the point at which the pulp is exposed, and then attaching from one point to another without permitting the gold to come in contact with the pulp. Care should be taken that the gold present as smooth a surface to the pulp as possible. When the orifice of exposure has been well covered and protected, the remaining portion of the cavity is filled as usual. This method of forming a protection over a tooth-pulp, possesses no advantage over the ordinary cap; and being much more difficult, it is impracticable in any but skillful hands.

This practice with exposed pulps, however, has, within the last few years, been almost wholly abandoned, and for the following reasons: because it so frequently failed to accomplish the object, and because a better method of treatment has been discovered. It was found that, under that practice, many cases which at first promised well, failed to preserve the life of the pulp; though the fatal results were not always immediate, a year or two, and, in some instances, a much longer period, intervening between the operation and the death of the tooth. In favor-

able cases, the pulp, even after exposure, will, if protected from the influence of foreign substances, throw out a bony deposit, and even close up an orifice of exposure, thus forming for itself a natural shield. It is submitted that the capping operation is not the best protection for facilitating this process. It is probable that, in some cases, the space between the cap and the pulp, though it were large, would be filled with coagulable lymph; and, even if it were thus filled, a bony deposit might not be made; and if it were not, it could not fail ultimately to prove injurious to the pulp. But if the space should not be filled with lymph, the difficulty would be equally as great, since the pulp would protrude through into the vacuum beneath the cap, and necessarily become diseased, since it would be irritated by its contact with, and its pressure against, the sharp edges of dentine at the orifice of the cavity; and it may remain thus diseased for a long time, or die at once. Thus it is, no doubt, that the great majority of failures occur, under this kind of treatment. In order to obviate this difficulty, it has been suggested that the space under the cap be filled with some appropriate substance, as a thick solution of gutta-percha and chloroform, or a small pledget of cotton saturated with collodion.

The frequent failures which occur in capping

pulps, have incited the profession to seek some other method of treatment. A vacuum above the pulp being objectionable, some suitable material is employed as a shield for this, being placed on the orifice of exposure, in contact with the pulp; and the filling is then introduced without pressure upon the point of exposure. There are several substances that have been thus employed, the chief of which are asbestos, oiled silk, collodion, gutta-percha, Hill's stopping, and os artificial. The material for this purpose should be a non-conductor of heat, should not be subject to decomposition when in contact with the pulp, and should present a smooth surface and be easily adapted. In shielding a pulp in this manner, it is important that pressure be not made upon it; and there is not much liability to this, where the orifice of exposure is small; but, where it is large, much care is required in the introduction and consolidation of the plug. The opinion has been entertained by some, that the pulp of a tooth will not tolerate any foreign substance in contact with it; but facts refute such an opinion. By this kind of protection for a pulp, secondary dentine is more likely to be developed.

A very perfect covering for an exposed pulp may be made by dropping on it a little collodion or solution of gutta-percha, and after the evaporation of

This method
 ing and occupy-
 ing to the part.
 vice, if the pulp is
 the patient good, the
 at may be adopted,
 s, it will be necessary in
 ration. Indeed, it is
 ration in cases of this
 g only a soft or flexible

g, that is probably more effi-
 es, to prepare the cavity as
 a the pulp two or three drops
 on of gutta-percha, letting it
 then over this fit a gold cap as
 so that it shall rest on the solid
 from the orifice of exposure to
 rious influence on the pulp. On
 s introduced as usual, care being had
 the cap, which, in all such cases,
 s, at made for it, formed at the time
 a of the cavity.

ulp of a tooth becomes by exposure,
 ceased, some more special treatment is
 ; usually it is therapeutic. In every
 e treatment will contemplate either the


preservation of the pulp, when the circumstances will warrant; or when they will not, then its destruction. The former of course is always to be preferred, where practicable. Some of our best operators very strongly denounce the wholesale destruction of the pulps of teeth, practised by many; while some dentists never attempt to restore them to health at all, however slightly diseased. This, as elsewhere intimated, is erroneous practice; for there is no obvious reason why the pulp of a tooth may not be restored from disease to health as readily as other parts; endowed, as it is, with circulation, nutrition, absorption, and the distribution of nerves. The particular kind of treatment required in any given case, however, will be controlled by various circumstances; such as the nature and extent of the disease; whether it is of chronic or acute type; and when the irritation, or inflammation, is but slight, and is kept up solely by the contact of irritating substances, restoration of the pulp may be effected by a removal of these irritating causes, and a protection of the pulp against their further influence: in such case, nature, unaided, effects the restoration. In default of a vigorous constitution, the pulp, though but slightly affected, will require topical therapeutic treatment; and meanwhile general treatment may be employed to give increased tone to the system. In the local treatment, neutral-

izing agents should be applied first, and afterwards such as will counteract and reduce inflammation, especially if this is in an active state. But if the pulp is in a morbid condition, with retarded circulation, and a tendency to enlargement, very active and stimulating applications will be indicated, and in some cases escharotics, such as nitrate of silver, chlorid of zinc, and chromic acid, the latter especially where there is a tendency to prurient enlargement of the pulp. The therapeutic principles embraced in astringents, tonics, stimulants, and escharotics, are mainly to be relied upon in the topical treatment of exposed pulp; but a detailed account of the nature, influence and effects of all the individual agents embodying these principles, and of the respective methods of applying them, belongs rather to dental therapeutics.

The length of time requisite for the treatment of exposed pulp, will vary with different cases. In the case of a recent acute inflammation, the process of restoration may be completed in two or three days while, in other cases, where the difficulty is of long standing and of a more complex character, it will require from a week to two months. The systemic condition of the patient also exercises a great modifying influence upon the treatment. Leeching and counter-irritation of the gums are sometimes resorted to in the

orifice of exposure is closed up, has already been referred to; and it has been suggested that treatment to facilitate this process may be instituted. With a view to this, temporary fillings are sometimes introduced; and irritation of the pulp by frequent slight friction, has been adopted; but the success attending this treatment is not very manifest, indeed not definite enough to warrant adoption. If a shield of secondary dentine is desirable before permanent filling, the best method of securing it, is, after seeing that the general recuperative power is in the best condition, to place in the cavity a temporary filling, of such material and in such manner as shall be least offensive to the pulp,—perhaps there is nothing better than Hill's stopping,—and then leave nature to accomplish the work. In many cases, especially in young persons, this process would be facilitated by an administration of bone phosphate. The pulps of the teeth of the young are more difficult to treat successfully than those of the more advanced in life.

Destruction of the Pulp.—There are cases in which an attempt to restore the pulp, even when recently and but slightly diseased, would prove unavailing; so feeble is the vitality that it is destroyed at almost the first touch. Two cases in *apparently* the same condition pathologically, but in different constitutions, will, under the same treatment, exhibit very



different results. A pulp that is highly diseased, is but seldom, if ever, under any circumstances, susceptible of restoration; and in such case, of course, devitalization and removal are indicated. This was formerly supposed to be an impracticable operation, for two reasons: first, because it was very difficult and painful; and second, because of the consequences likely to ensue. Then, the operation was attempted only on teeth having one root, and those of cylindrical form; but now, it is performed successfully on all classes of teeth. When destruction of the pulp is decided upon, such means should be employed as will effect the object promptly and thoroughly. Every thing should be entirely removed from the pulp-chamber and the canal of the root; for any remaining portion is liable to induce inflammation and suppuration; and alveolar abscess, also, frequently ensues.

There are two methods of destroying the pulp: the one, by an operation; the other, by the application of some devitalizing agent. The choice of these methods will be governed by circumstances; such as the temperament of the patient, the condition of the tooth and parts about it, the class of the tooth to be operated upon. For patients of a nervous, irritable temperament, to whom a removal of the pulp by an operation would occasion great pain and a severe shock, it would be better to apply some agent to de-

stroy the vitality of the pulp, and then remove it; but, on the contrary, where there is vigor, a capacity of endurance, it is preferable to remove the pulp at once by an operation. To accomplish this, there are two or three methods of manipulation. In the first place, however, by whatever method it is removed, it should be fully exposed; the orifice of exposure should be as large as the pulp-chamber, and the entrance as nearly as possible on a line with the tooth's axis; hence it will be necessary in many cases to make an opening into the pulp-chamber at a point different from that of the opening caused by the decay. For instance, in the incisor teeth, when the decayed cavity is small, on the side, near the margin of the gum, penetrating to the pulp-chamber, and exposing the pulp, the entrance through this opening into the canal will be almost at right angles with it; and in such case it would be impossible, through this opening, to manipulate freely in the root; and it would be necessary to make an opening with a drill through the palatal portion of the tooth directly into the canal and on a line with it; which opening should be large enough readily to allow of a removal of the pulp through it, and of an unimpeded performance of all the subsequent operations on the canal of the root.

After the pulp has been exposed by the proper opening, the instrument should be selected for its

removal. There are different forms of instruments for this purpose. Some operators employ the untempered, four-sided, barbed broach, thrusting it up into the canal as far as possible, then twirling it two or three times around, and thus wrapping the nerve round the instrument; when both are drawn away together. This method always occasions considerable pain. Others employ simply the three or four-sided broach, thrusting it through the pulp all the way up the canal, and thus lacerating it and breaking up its structure, so, that it may afterward be removed without much pain. Another method, and one which seems preferable to all others, is as follows: take a very fine untempered steel wire, round and smooth, not larger than 34 to 36 of Stub's gauge-plate; flatten the extreme point, and turn it to an angle of from thirty to forty degrees; place the edge of this against one wall of the canal at the point of exposure of the pulp; press it steadily up the canal, with its edge bearing against the wall, as far as it will go, and then twirl it suddenly round: thus an excision is effected near the point of the root, when the pulp with the instrument may be drawn away together; or, if not thus removed, it may be caught with some fine point, and removed with little or no pain. This manner of introducing the instrument, too, causes less pain than either of the others; for there are no sharp edges or

points presented in passing the instrument up the canal, to cut or lacerate the pulp. In the removal of the pulp from the teeth of young persons, care should be taken lest the instrument pass entirely through the foramen, at the apex of the root; but with adults, there is little or no danger of such an accident.

The directions given here would be quite sufficient, if closely followed, for the removal of the pulps of the six anterior superior teeth. For the removal of the pulps from the bicuspid, the entrance can ordinarily be effected through the decayed cavity. Usually, there is some lateral compression of the roots of these teeth; and the canal through the root corresponds in its formation, so that it represents a mere fissure expanded a little on each side of the center. It is often difficult, and requires very delicate manipulation, to remove all the pulp from these fissures: a very fine instrument may be pressed down each side, and yet a portion of the pulp remain in the center. This difficulty is most fully presented in those cases in which there has been an apparent, though abortive, effort of nature to produce two roots.

The removal of the pulps of the molar teeth is a more extensive and complicated operation. The pulp to be operated upon should be fully exposed, the orifice of exposure being made as nearly as possible of the size of the pulp-chamber; and the instrument

to be used, should be such as last described, except that it should be much larger, and is to be introduced, in the same manner, to the bottom of the pulp-chamber, and rotated suddenly, so as to cut off the ramifications of the pulp into the roots, thus at one sweep dislodging the entire body of it without laceration. The practice of plunging a large barbed or cutting instrument into the pulp of a molar tooth, is barbarous in the extreme. The branches of the pulp in the roots should be removed in the manner already directed for the removal of the pulps from teeth of single roots. The palatal root is very easily operated upon; but, as to the buccal roots, there is frequently encountered the same difficulty referred to in speaking of the bicuspid. Commonly, when a pulp is removed in this manner, the wound heals by first intention, and there is formed a permanent cicatrix.

Actual Cautery.—Formerly, for destroying tooth-pulp, the actual cautery was employed to a considerable extent, and was at one time a favorite method with French dentists. This consists in heating a wire of proper size to a white heat, and thrusting it up the canal of the root to the apex, the object being to destroy the pulp the instant the wire comes in contact with it. The operation requires much skill, and is attended with many difficulties. It is fraught with terror to the patient; if the temperature of the

wire is not at the white heat at time of its insertion, the pain of the operation is most intense; it is liable to leave the parts in such a condition as often to induce inflammation and suppuration, which may involve the investing membrane and the surrounding parts. Besides, by this method, the object is, at best, no more successfully attained than by others.

Potential Cautery.—This term is applied to those therapeutic agents which destroy vital tissue by establishing a condition incompatible with vitality. Many preparations have been employed as topical applications to devitalize the pulps of teeth, but only two or three to any considerable extent. A consideration of the nature, and something of the specific action of these agents may not here be out of place: and, first, of

Arsenious Acid.—This has been more used, topically, for the destruction of tooth-pulp, than all other applications. The first account we have of its use for this purpose, dates back to 1836, when it was applied by Dr. Spooner, though others claim to have employed it at about the same time. The specific action of arsenious acid on vital tissue is not well understood. It is supposed by some that it forms a compound with some element of the tissue, and in this way destroys the vitality.

Any such combination, however, has hitherto es-

caped detection; and it is certain that if a compound is formed, it is not fixed or permanent in its character, since the arsenic will be carried to different parts of the system, and its specific influence manifested wherever it goes; which could not be the case if it formed a fixed compound. The more probable theory is, that it destroys vitality by its influence on nerve tissue; producing such a change in its structure as to arrest its function at once; in reference to the action of this agent upon living tissue, much investigation remains to be made. Animal tissue takes it up by imbibition; and it is also absorbed by the circulation, and conveyed by it, as already suggested, throughout the system. Frequently, however, it is applied to living tissue under conditions that prevent such absorption. It is often employed in the treatment of carcinoma. In the application of arsenious acid to the pulps of teeth, for their destruction, several circumstances are to be considered; such as the age of the patient, the constitutional tendency, the vascularity of the dentine. Where the vascularity is great, the utmost caution is required. The indiscriminate use of this agent in the teeth of the young, is attended with great risk. Some constitutions are peculiarly susceptible of its influence, experiencing its effects even in remote parts of the system, after its application only to the pulp of a tooth. It is

absorbed more readily in solution than in solid. It is soluble in creosote and most of the essential oils, and to some extent in alcohol and water. In many cases, when it is applied to the pulp of a tooth, more or less disturbance of the periosteum is exhibited a short time after—in some instances in a few hours and in others after several days; thus giving evidence that it has, by some means, come in contact with the periosteum. Its influence on this, will often be manifested under percussion, in advance of any other symptom.

Application.—There are two or three methods of applying arsenious acid for the destruction of the pulps of teeth. The ordinary arsenic of commerce is used. It was formerly employed very extensively in connection with sulphate of morphia, mixed in equal parts, and applied to the pulp with a small pledget of cotton, moistened with creosote or some essential oil, the former being most frequently used. Alcohol, ether, or water may be employed in stead of creosote and in some respects and in some cases would be preferable. The pledget of cotton, thus prepared, is introduced into the decayed cavity, with the preparation in contact with the exposed pulp. Another pledget of cotton, saturated with a thick solution of gum sandarac and alcohol, or gutta-percha and chloroform, is placed over this in the cavity, to prevent the

by some of whom it is claimed that the charcoal counteracts the specific effect of the arsenic on parts other than those for which it is directly designed. But this theory, in the light of any elucidation yet given, is very vague. The claim can not be, that charcoal is an antidote to arsenic, since facts refute it; for if it were, the arsenic of the preparation, when applied to the pulp of a tooth, would fail of its effect, because the charcoal, being also in contact with the pulp, would there, if ever, counteract the poison. But this it does not do; for the pulp is destroyed about as readily by this preparation as by arsenic alone. And if, when the arsenic and charcoal are thus together, no counteracting influence of the latter is manifest, much less will there be any when the arsenic, escaped from the charcoal, runs riot through the tissues, whither the latter can not follow. The only probable advantage, then, of this preparation, is, that the arsenic is not taken up from it by the tissues so rapidly, as when it is applied alone or with any thing that is soluble with it; for, when thus applied, the whole is very soon dissolved, and taken up by the pulp and dentine. But, when combined with charcoal or the like, little more of the arsenic is absorbed than that which comes in contact with the pulp. Hence the conclusion, that the influence of the charcoal is mechanical, and not therapeutic.

This preparation is better applied perfectly dry, beneath a lead cap, which should completely close the cavity. Any other material that would mix as readily with the arsenic, without being soluble, and that would not induce irritation when in contact with the pulp, would be quite as good for this purpose as charcoal. Irritating gases generated in a tightly closed cavity, are absorbed by charcoal.

Cobalt, in which the active principle is arsenic, has been extensively used for destroying pulps; but it is in no respect superior, and in some respects it is probably inferior, to the preparation of charcoal and arsenic: it is applied in the same manner.

The length of time the preparation should remain in the tooth, will be determined from the condition of the pulp when it is applied, the age of the patient, the vascularity of the dentine, the susceptibility of the patient to the influence of arsenic, and like circumstances. It will usually be from three to twenty-four hours. In some cases, a very small particle will thoroughly accomplish the work; while in others, a much larger quantity may remain in contact with the pulp even for a much longer time, without producing more than a superficial result. And cases occasionally occur, in which it seems almost impossible to destroy the vitality of a pulp with arsenic. A case is on record, in which the pulp was first fairly exposed

in a superior bicuspid tooth, the health and constitution being good, and the temperament sanguinolympathic; and arsenic with morphine was applied to it, directly, five times within ten days, without producing any apparent effect; then an application of creosote and tannin was made three or four times, during as many days; afterward the tooth was temporarily filled with gutta-percha; and finally, in ten or twelve days, this filling being removed, the pulp appeared in a state of perfect preservation and health, with all the indications of undiminished vitality. Over the exposed point there was placed a non-conductor, and upon it a filling of gold; and one year after, the tooth presented the appearance of perfect life and health, having given the patient no annoyance during the whole period. Several similar cases might be cited, were it necessary.

Hence it is quite obvious that there is a great diversity of susceptibility to the influence of arsenic, and that the study of these idiosyncrasies is both interesting and valuable. The recurrence of injurious consequences from the use of arsenic, has induced many operators to abandon it altogether. But these injurious results perhaps occur always either through mal-administration, or from a peculiar susceptibility to the influence of the drug; and a superior skill and a more accurate diagnosis would avoid them almost

entirely. After the desired result with arsenic has been obtained, it has been thought that antidotes to arrest its further operation might be made available. The hydrated sesquioxyd of iron is one of the best antidotes to arsenic, and has been used in the teeth to counteract its injurious effects; but it is of no avail here; the arsenic has the start of it, and, indeed, would outstrip it, with an equal start.

From the foregoing in regard to arsenic as an application for destroying the pulps of teeth, the following conclusions are justly deducible: it is, in general, very efficient; it is a heroic agent; it should in all cases, be used with great caution; in some cases it is entirely inadmissible; a free administration of it is liable to be followed by bad consequences; and skill and care, rather than counteracting agents, are to be relied upon in its application.

Filling Pulp-cavities and Canals.—After the pulp of a tooth has been destroyed, whether by an operation or by therapeutic treatment, the part at the point of its detachment should, in all cases, before the filling is introduced, be rendered healthy; if possible, a permanent cicatrice should be formed. In cases, however, of good constitution and strong recuperative power, where a pulp has been removed by an operation, the root may be filled as soon as the hemorrhage has ceased; but such cases rarely occur. Generally,

the part will require treatment; and the character and duration of this will be determined by the circumstances—as, the vital energy of the system, and the method employed for the pulp's destruction. When this has been effected by an operation, the wound produced by the excision is restored to soundness much more readily than when by an application of arsenious acid, and less topical treatment will ordinarily be required; indeed, in many such cases there will be nothing else required, than to keep the canal well cleansed, so as to obviate any irritation that otherwise might be induced by decomposition. When the pulp has been destroyed by arsenious acid, more energetic treatment is usually demanded; for then there is always a greater or less disposition to slough or discharge through the tooth; which must of course be entirely abated, before the operation of filling is at all admissible. In the treatment of this condition, the canal should be kept perfectly clean by frequent syringing; floss silk, moistened with creosote and tannin, should be introduced to the extreme part of the cavity or canal, and should be changed every twenty-four hours, the cavity being thoroughly washed each time. It will be necessary, in many cases, to continue this treatment for several days. In order to determine whether the condition is such as to admit of the filling, the floss silk should be removed after a sufficient time is supposed to have elapsed, the cavity thoroughly

cleansed and dried, and a portion of dry floss silk or cotton introduced loosely into the canal. Then close up the decayed cavity with adhesive wax, gutta-percha, or some other substance that will effectually exclude the moisture; let it remain thus from twelve to twenty-four hours; then open the cavity, and withdraw the silk or cotton, and if this is found free from moisture and odor, the tooth is ready to be filled.

The treatment just described will be sufficient for all cases in which the pulp has been destroyed by the operator. But teeth whose pulps are already dead, would seem to be less difficult of treatment and filling; yet such is not the case;—indeed, the therapeutic treatment of these is usually more protracted, and their diseased condition less easily controlled; and this because of the fact that the decaying pulp, remaining in the canal, becomes very offensive and irritating to the living parts adjacent, in which it induces a chronic diseased condition, frequently involving the dentine along the walls of the canal in decomposition.

A classification of these teeth, based on their conditions, might be somewhat auxiliary to a further examination of this subject; and the following will probably embrace them all:—

1st. Those whose pulps are dead, but their attachment and adjacent parts alive and healthy.

2d. Those predisposed to disease.

3d. Those already diseased, either discharging acrid matter through the root, or exhibiting inflammation of the periosteum.

4th. Those having alveolar abscess.

Sound or slightly decayed teeth are sometimes found with dead pulps. This condition may be produced in various ways: by blows, or by any force that will partially loosen the tooth; by undue pressure in filling; by excessive sensitiveness of the dentine, even where the decay is not extensive; and, sometimes, by a filling of the tooth when it is in an unfit state for the operation. Ordinarily, in cases in which the pulp is dead before its exposure, and there is no abscess from the root or periosteum, the pulp-chamber may be opened, and the remains of the pulp removed. The canal should then be cleansed out, and floss silk moistened with creosote, introduced and permitted to remain from one to six hours; when it should be withdrawn, the pulp-cavity and the canal again thoroughly cleansed, when, if there is no discharge of pus through the root, it may be filled. The fact that the dead pulp is inclosed in its chamber without producing irritation is evidence that there is no secretion of pus. Occasionally, where the pulp has died from exposure, the living part immediately adjacent will present a healthy condition, and there

those cases, where there is a discharge through root of the tooth, such treatment should be adopted as will most speedily and effectually suppress it; if it proceeds from a remaining portion of the pulp near the point of the root, this should be removed and such application made as will prevent a recurrence of the discharge, and assist the part to recover its health. The discharging surface may be broken up by cutting it away with an instrument, or destroyed with an escharotic—either nitrate of silver, creosote, or chlorid of zinc, in the use of which, several applications will, in many cases, be necessary. From their action, the secreting surface is destroyed, healthy granulations spring up, and a healthy condition is established.

The discharge should be wholly suppressed before the tooth is filled; otherwise, alveolar abscess would be speedily formed. In cases where there is periodontitis, it must be subdued before the tooth will tolerate the operation of filling. To attain this end, the treatment to be adopted will be dictated by the nature of the causes which operate to induce the disease. General treatment will be indicated where there is a constitutional condition favorable to the local affection, but where there is no such general predisposition, the treatment should be chiefly local, and may consist of the following or similar appliances: depletion, either

extend to the alveolus, the gums, and the periosteum of the neighboring teeth. Whenever the existence of this disease is suspected, and yet not very apparent, as is often the case, the examination should be very thorough. In some instances, percussion of the tooth at one particular point and at a certain angle, will produce pain; whereas, striking on any other part of the tooth, or at any other angle, will cause none at all. By an exercise of care and discrimination, the exact point of disease, even if confined to a small space, may be ascertained. For instance, if striking on the labial surface of a central incisor near the point, produces pain in the socket, while on any other point it does not, the place of the inflammation is the anterior portion of the root, at or near its point. By such means, the skillful and discerning will be enabled to form a tolerably accurate opinion as to the extent and location of periostitis in all cases; and this is an important consideration; for, if inflammation is found confined to a small portion of a root, the treatment, if local, should be as near that point as possible.

Inflammation of the periosteum may sometimes be induced by the presence of foreign substances forced down between the free margin of the gum and the neck of the tooth, which have remained there till they have become vitiated, so as injuriously to affect

the gums and periosteum. A deposit of salivary calculus sometimes produces inflammation of the gums and periosteum. Teeth otherwise healthy are, in some instances, thus affected; though those which have lost their internal vitality, are much more liable to such disease.

Preparing the Teeth and Roots for Filling.—After the tooth has been brought to a healthy condition, the decayed cavity is first to be excavated and made of proper form, the pulp-chamber to be shaped, and then the canals and the roots to be prepared for filling. For the preparation of decayed cavities here, the directions given on that subject hitherto, will be quite sufficient. In the formation of the pulp-chamber, the abrupt projecting portions of dentine should be cut down; and if there is any decomposition of this, it should be removed. The pulp-chamber may be, when it is excavated, of a general retaining form, or there may be retaining points made within it at proper situations. In the preparation of the canals in the roots, some operators do nothing more than cleanse them out thoroughly. Another method is, to pass fine bur-drills into them as far as practicable, thus making the opening of the same size all the way; or to scrape out the canal with a fine No. 10 excavator. Very fine, delicate instruments are required for cleansing out and forming the canals; and they should be quite

elastic and of low temper. A set of instruments for forming the canals in the roots of the teeth have been devised and made by Dr. C. Palmer. These are of such forms and sizes as to be suitable for every case. They are represented in Fig. 54. Before

Fig. 54.



the introduction of these instruments, the method of forming these canals was by the use of a three or four-sided broach, tapering to a sharp point, and in inclination corresponding as far as possible to that of the canal. This instrument was employed to enlarge the canal, and give it a regular shape; a variety should be at hand, so that one of the proper size and taper can be selected. In cleansing and forming the canal, care is necessary to prevent the instrument from passing entirely through the point of the root.

Such an accident is not very liable to occur with the tapered broach; but with the miniature excavator or barbed wire, it is,—especially in the teeth of the young, where the foramina through the roots are large; and it is especially liable to happen to the incisors, the canine, and the palatine roots of the superior molars. But, after the complete development of the teeth, there is no excuse for an accident of this kind; for then there is an abrupt contraction of the canal near the point of the root, which may always be detected by a careful introduction of the instrument.

The decayed and pulp-cavities and the canal all being thus prepared, are now ready to receive the filling. For filling the root, there are several methods; one of which is, to prepare small strips of gold, of two or four thicknesses of foil, take these on the point of an instrument, and pack them into the root, in successive folds, till the canal is full. Another method is, to take small portions of gold, and pack them in, one on another, till the canal is full. Another is, to take strips of from two to four thicknesses, and from one to two lines wide, and roll them on a fine broach in such a manner as to make a cone-shaped block, a little longer than the depth of the canal to be filled, and of the same taper; quite a number of these blocks will be required for any given

•

FILLING ROOTS.

case, of various sizes, lengths, and densities; the longest, largest, and least dense should be first used, the last requiring to be of less size and greater density. These cones may be made as dense as desirable by rolling them firmly between the thumb and finger after having taken them off the broach. They are then introduced with the plugging pliers, and passed up as near to the point of the root as is consistent with safety. In some instances, there is danger of thrusting them through the point; and, in order to prevent this, the end of the first block introduced may be made so large that it will not pass through, even when forced up; or, what is probably better, a very small round pellet of gold may be forced up the canal as near to the point of the root as admissible, this serves as a foundation for the subsequent portions of gold, and prevents them from passing too far. The cone-shaped blocks may be introduced and consolidated with an instrument of the same general form as the canal, but much smaller. This kind of instrument should be made of untempered steel; though some operators make them of whalebone, to prevent breaking off in the canal,—an unnecessary precaution, no skillful operator would ever break off. Properly tempered, well-polished, properly-formed instruments of this kind. After a block is placed in the canal, the instrument is thrust in by its side, thus

dating the gold to the side of the cavity. Thus, the blocks are successively introduced and consolidated, till the canal is filled. It is better so to arrange as to introduce the last portion of gold near the center of the canal, rather than at the side.

The last blocks introduced should be stiff and dense, that they may be thrust in with considerable force.

The method of filling canals at present employed by many, is in the use of the filling instruments invented by Dr. C. Palmer, represented in Fig. 55. There is a variety

Fig. 55.



in size and somewhat in form, so that in all positions they will readily enter the canals and effectually consolidate the gold, which is introduced in small cone-shaped pellets, loosely rolled, so that they may be thoroughly consolidated.

Another method of preparing gold for filling roots is, to take the pure metal, and roll it down, on a

FILLING ROOTS.

...ing-utill, as thin as possible, keeping it well
... and of this, form the cones, and introduc
... already directed. Made in this way, they
... suffer, and fill up much more rapidly, than whe
... of foil. They are to be condensed in the sam
... manner. Where the canal has been formed with
... tapered broach, it may be filled with a gold wire
... made of the same size and taper of the broach; thi
... wire may be cut off at the orifice of the canal, or le
... protruding more or less into the decayed cavity, and
... be covered up with the filling. When a lost por
... tion of the form of a tooth is to be restored, such
... projecting wires may be made very valuable a
... anchorages.

Some other substances have been thought quite
suitable for filling the roots of teeth as gold. Le
has been employed for this purpose; but the princi
difficulty with this is, to get it into such a condi
as to be used with facility; but, if as comple
introduced, it would probably answer the pur
quite as well as gold. Tin foil is also used,
under favorable circumstances, with success.
experiments, too, have been made with plas
Paris and similar substances, for filling roots an
cavities; but with what success, it is not asce
—some claiming instances of success, and ot
porting, in every instance, failure; so that 1

FILLING ROOTS.

leaving the canal unfilled; and it is maintained that as indicated well, in favorable cases, answer the purpose as well as that of filling the root, and with less risk. The treatment will be such as already described for the restoration of diseased roots. All discharge through it must be suppressed, and all foreign substances liable to decomposition, removed from the canal, so that there may be a complete restoration before it is closed.

Sometimes, when a tooth has been filled without filling the roots and pulp-chamber, if the pulp be dead, or if the pulp afterward dies, the chamber becomes the receptacle of a very vitiated and acrid material, the retention of which will almost invariably produce irritation. In all such cases, an opening should be made for the escape of the offensive matter. This is done, if the filling is not to be removed, by passing a small drill into the pulp-chamber or canal, just above the filling, as close as possible. The handle of the drill should be depressed, so as to give the opening a downward inclination from within outward, and thus favor the escape of any secretion.

In the superior molars, this opening may be made through the masticatory surface; it may, sometimes, be in the depressions on the crown surface, even though there be no filling. In incisors, it is made through the palatine portion of the crown. It is bet-

DENTAL PERIOSTITIS.

When it is impossible to command the time and opportunity for the proper treatment; and even when it is not possible to make the opening and entrance into the chamber and canal just as though it were to receive immediate treatment; for in a great many cases the opportunity for that may soon occur.

DENTAL PERIOSTITIS.

This affection of the investing membrane of the roots of the teeth, is of frequent occurrence after the death of the pulp; but rarely if ever before. Inflammation of this tissue in its manifestation, is modified by the anatomical structure of the parts.

Whether there be two membranes in the alveolar sockets, the one lining the walls of these, and the other investing the roots of the teeth, is not a matter of importance, so far as the nature and treatment of this affection is concerned. This condition of the dental periosteum, is induced by such irritating causes as would produce inflammation in other tissues.

The first indication of approaching difficulty in this tissue, is a sense of slight fullness, which invites contact, and even pressure from the opposing teeth; such pressure affording a rather pleasurable sensation, and seeming relief.

This condition is brought about by determination

of blood to the part, and the surroundings being such as to prevent free expansion of the capillaries, and other small vessels, ramifying this membrane, these walls are pressed upon in proportion to the force of this determination.

This effort at expansion will occasion, especially in those teeth having very conical roots, quite a perceptible elongation, and this more particularly occurs when active inflammation supervenes, which is the sequence of the state of irritation, to which reference has just been made.

After active inflammation has occurred, pressure or percussion upon the affected tooth, usually causes great pain; to such an extent, that sometimes the slightest contact even by the tongue is intolerable.

This condition varies much in degree, in different cases, dependent largely upon the predisposition, and susceptibility to exciting causes of irritation and inflammation, together with the character of these exciting causes, whether concentrated in action to a mere point, or more extensive in their sphere of operation.

Oftentimes only a very small portion of the periosteum of a tooth will be affected; it may be confined to the immediate vicinity of the point of the root, or to one side, or to the periosteum near the margin of the alveolus and the border of the gum.

Indeed, so circumscribed is this affection often found, that the periosteum on one side of a root, will pass through all the successive stages of inflammation to suppuration and destruction, without that upon the opposite side having undergone anything more than a slight irritation, if even that. In such cases the vitality has sufficient power to hold the disease at bay, and confine it to the immediate point of attack.

When there is a systemic predisposition, the local exciting causes will sooner and more vigorously attack. Always when the pulp of a tooth is devitalized, the periosteum is more liable to disease, and perhaps for several reasons. In almost all cases there are irritants at hand, that did not exist before; and the periosteum is either enfeebled, and consequently less resistant, or the demand upon its function greater than before, in view of its being the medium of connection, between the normally vital tissue and that which is devitalized, or at best, its life very much impaired, and when the latter condition exists, the nourishment received by the cementum and dentine is wholly through the periosteum. In these facts doubtless are to be found the cause of the greater susceptibility of the dental periosteum to disease, after, than before the death of the pulp.

The exciting causes of this affection are to be found in the acrid debris of the dead and decaying pulps of

the teeth, passing either in a fluid or gaseous state, through the foramen at the point of the root, and there coming in contact with the periosteum, and in various deposits, calcarious and others, insinuated beneath the margin of the gum, encroaching upon and irritating the periosteum.

It is also sometimes occasioned by an extension of disease from some other point. As an illustration of this, in susceptible cases, the periosteum of one tooth may become affected, by the action of some local irritant, and two or more of its neighbors become affected by extension of the inflammation.

Some medicinal agents act specifically upon the dental periosteum, inducing a very painful condition, thickening of the tissue, and elongation of the teeth.

Mercurials present an illustration of this class of agents. The precise condition produced in the dental periosteum in mercurial ptyalism is perhaps not clearly comprehended. It is more than simple inflammation. It is not modified or controlled by the same remedial treatment. It attacks the periosteum of living teeth, as readily and with quite as much violence as of those which are devitalized. Alveolar abscess is not a common result of this affection of the periosteum.

Treatment.—The treatment of dental periostitis, in its details, will be governed by the attendant conditions, such as systemic predispositions, the vital force, and the local causes, and their peculiarities.

Systemic treatment should have for its object, removal or counteracting of predispositions, and abatement of the determination of blood to the part in question, by inviting it to other parts, by the stimulation, and by introducing into the system such agents as will tend to allay excitement in the affected part, and induce, so far as possible, an equilibrium of circulation throughout the system.

The local treatment must also be wisely and faithfully attended to. The principle applicable to the treatment of inflammation in any tissue is that to be employed here. It will be remembered, however, that there are many medicinal agents which possess very desirable properties, that are still totally inefficient, because of a want of adaptation. We have, however, at our command some very efficient remedial agents, for the treatment of this affection, and the list is being constantly enlarged.

We propose here to consider rather the principles involved in the treatment, than details for special cases.

The causes producing and influencing the disease should always be fully apprehended, immediately which, the following points should receive attention. First, remove all irritants; this will embrace removal of the dead pulp, and all the debris from the chamber, and from the canal in the root, or rendering them perfectly free from all offer

Simple scarification of the gum, cutting it more or less deeply, will secure sufficient hemorrhage, especially if the gums are quite vascular; when this fails, cupping, or the artificial leech, may be employed; but the natural leech is the most efficient means of local depletion, in this treatment; and every dentist should always have these at command, and be familiar with their use. The application of a leech in very many cases will, in a very short time, subdue the most violent attack of acute periostitis.

In the treatment of this affection, hyperdermic injections give promise of most desirable results; for this purpose, the solution of morphine, or tincture of opium from ten to twenty drops, may be injected, with a proper syringe, beneath the mucous membrane, when the pain would be found to subside in a few moments, and the severest symptoms be abated in a few hours.

In all cases of periostitis, the sooner it can be brought under proper treatment after the attack, the more easily will it be subdued.

In cases of longer standing where the affection has assumed a chronic form, the membrane more or less thickened and indurated, and a persistent soreness of the tooth affected, heroic and persevering treatment will be required to overcome the difficulty; in the great majority of cases, however, the result is the

abscess is exceedingly variable in character, according to the constitutional peculiarities and susceptibilities of the patient, the condition of the parts immediately adjacent, and, to some extent, the cause which has produced it. In a good constitution, after an abscess is formed, it will discharge healthy pus. Occasionally, yet very seldom, does nature alone effect a permanent cure. In constitutions of a cachectic diathesis, alveolar abscess is liable to constant discharge of an unhealthy pus, or purulent acrid matter; and the parts about it are usually in a diseased condition.

The cases in which alveolar abscess is most likely to occur are those of a manifest inflammatory diathesis, or those in which there is considerable local inflammation, from some local exciting cause. In the cases of constitutional predisposition, the abscess after a time assumes a chronic character, constantly secreting and discharging pus, but does not usually cause much pain, though the tooth from which it proceeds will experience some soreness and an uneasy sensation. In the acute forms of it, however, there will be intense pain. In some cases, the sac will be formed without much irritation of the surrounding parts; while in others, irritation and inflammation will extend to parts more remote, especially if there are any irritating agents at work.

Usually, the sac is found at the point of the root;

but, sometimes, it is located on the side, the point remaining comparatively free. In the molars, particularly the superior ones, the sac will frequently be found in the bifurcation, often occupying the entire space between the roots. When it is on the point of

Fig. 56.



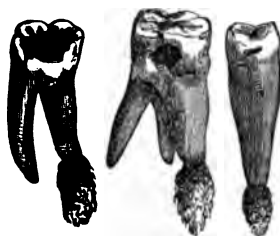

one of the roots, this is usually the palatine. Fig. 56 represents the position of the sacs on the roots of the different teeth.

Treatment.—The treatment of alveolar abscess will be governed by the constitution of the patient and the condition of the part affected; a case of recent origin will yield much more readily than one of long standing. When a case has assumed the chronic form, and the surrounding parts have become implicated in the diseased condition, a restoration to health is often very difficult. Indeed, till within a few years, the removal of alveolar abscess was thought to be, as a general thing, wholly impracticable. But, by the treatment now employed, this affection is readily eradicated, unless the parts in the

immediate vicinity are very much involved. In some cases, the sac on the point of the root is very large, and absorption has taken place, to accommodate it: in such instances, the sac being destroyed, the space occupied by it will be filled up with a healthy tissue. In young persons, when an abscess is formed on the point of a root, especially in the single-root teeth of the superior maxilla, the discharge is frequently through the tooth, in consequence of the large size of the foramen at the point of the root; and generally, in such cases, the local treatment may be made through the canal. Sometimes the discharge is between the root and the wall of the alveolus. More often, however, especially in persons over twenty-five years of age, the discharge is through the alveolus and the soft parts to the surface, by the shortest course.

When an alveolar abscess is influenced by any constitutional derangement, general treatment must be resorted to, such as the condition indicates. The local treatment always demanded, is such as will break up and destroy the secreting sac. This is effected either by surgical or by therapeutic treatment, and frequently in chronic cases, by both together; but, in the great majority of acute cases, therapeutic treatment alone will be sufficient. In order to break up an abscess by an operation, it must be easy of

access; and it is very seldom that an operation of this kind can be performed through the root of a tooth; but, fortunately, in almost all those cases where the discharge is through the root, therapeutic treatment alone will answer the purpose. When the point of discharge is on the gum opposite the secreting sac, a sharp-pointed bistoury should be used, and the canal of discharge sufficiently opened to admit the free use of the instrument at the seat of the disease. Then the secreting sac should be dissected from the point of the root, and its connection with the circulation severed as completely as possible, thus cutting off its supply. After this, if the case is a favorable one, nature may be left to accomplish the work; in which case, the broken up sac will be thrown off, healthy granulations developed, and the parts restored to complete health. In other cases, however, after an operation, nature unaided will not complete the cure; but such therapeutic treatment must be resorted to, as the circumstances seem to require. In some cases, the opening through the alveolus will require to be enlarged; and this part of the operation requires great care. All detached particles of bone should be removed from the opening, since, if permitted to remain, they would produce irritation and tend to increase the difficulty.

When the therapeutic treatment is applied through

the root, the canal is to be cleansed of all foreign and detached matter, and opened freely through to the point; and, if the discharge is very fetid, some disinfectant should be used, than which perhaps nothing is better than diluted creosote, since a fetid condition keeps up irritation. The cleansing of the root may be accomplished by injection of chlorid of sodium; after which, the agent to act on the disease at its seat, is to be introduced. Of this agent, there are various kinds employed, the chief of which are chlorid of zinc, nitrate of silver, and creosote, the first being applied in the solid, and the latter two in the liquid state—though the nitrate may be employed in the solid form. The method of using the chlorid of zinc is, to pass it in small portions up the canal, on a piece of silk, with a fine probe, entirely through the point of the root; which process should be repeated every twenty-four to forty-eight hours, as the case may indicate. After this, during two or three days, floss silk, moistened with a mild solution of creosote and tannin in alcohol, should be applied daily; and then clean silk or cotton may be worn in the canal, changed every day, for three or four days, or till it is manifest that there is no longer any discharge, and that the parts are in a healthy condition. If nitrate of silver, in solution, or creosote is used, it should be absorbed into a piece of floss silk, and passed through

the root in the manner already described. The nitrate is more prompt of action than creosote, and will accomplish a specific object in a shorter time. Either of these solutions may, by the use of the syringe, be very effectively thrown through a root in the following manner: fill the orifice of the canal with gutta-percha; drill through it a hole large enough to receive tightly the point of the syringe; and then, charging with the solution, inject it through the root; and, in cases where there is an opening through the gum, the injection may be forced round through this. The condition of the parts will indicate how long this kind of treatment should continue. Ordinarily, when the discharge is entirely through the gum, the bistoury should be used to enlarge the opening. In many cases, therapeutic treatment alone will accomplish the object; and, when the opening to the sac is large and direct, the therapeutic agents may be introduced through it directly to the seat of disease. If nitrate of silver, in solution, or creosote is used, it should be introduced to the point of affection on a pledget of cotton or floss silk, as heretofore directed; or if, as is preferable, chlorid of zinc or nitrate of silver in solid, it should be passed through the opening into contact with the sac. This treatment should be kept up till the indications are fulfilled.

In the treatment of abscess of the inferior maxilla,

much difficulty is often experienced from a want of free egress for the secretion: while, in the superior teeth, the pus may frequently escape through the tooth by gravitation; this force, in the inferior jaw increases the difficulty. The sac being usually formed on the point of a root, the secretion then rests at the bottom of the socket, and is frequently pent up there till it finds an outlet through the gum somewhere between the point of the root and the neck of the tooth. It is, in many instances, very difficult to get an opening as low down as the point of the root, since the buccal attachment to the gum is usually quite above that point, particularly in the case of the molars and second bicuspid. Very seldom, if ever, can a secreting sac on the root of an inferior tooth be destroyed by treatment applied through the canal of the root. Some are accustomed to make a vertical incision of the gum, as low as the point of the root, and perforate the alveolus, and treat through this channel, as already described. Owing to the disadvantage above mentioned, much more energetic treatment is necessary to attain success with an abscess of the inferior than with that of the superior teeth.

In the great majority of cases, where one half or more of the periosteum of a root is involved in an abscess, the indications certainly point to the re-

enter into the details of the pathology of this
or very minutely into the rationale of its ~~tr~~
A thorough knowledge of these involves
range of pathological knowledge.

than those of any other in the mouth. The roots of the first bicuspid frequently terminate in two points, and are always more or less compressed, so that they will not receive a pivot large enough to sustain a crown; besides, these teeth are masticatory, and crowns pivoted to them very soon become loose and useless. The roots of the inferior incisors are also compressed, and thus subject to the same disability. Occasionally, however, pivot crowns are attached to the roots of the superior bicuspid, and the inferior incisor, cuspid, and bicuspid. But in order that such an operation shall be of any utility, the conditions must be favorable, the roots with as little lateral compression as possible, in a very sound and healthy state, and without any tendency to inflammation.

The preparation of the root for the reception of an artificial crown, is a very simple process. It will, however, be somewhat modified by the kind of crown used, and the method of attaching it. Ordinarily, the first step is, to remove the natural crown, or any remaining portion of it, with a fine saw or excising forceps. Of this latter instrument, there are various forms, that in most common use having narrow, transverse edges, closing squarely together, as represented in Fig. 57. With these forceps, any broken fragments of the crown can be removed with great facility. Many operators, placing their edge on the

neck of the tooth, are accustomed to excise with them the principal part of the crown at a single cut. This method, however, is objectionable, since it

Fig. 57.



always gives too great a jar to the root, and is liable to loosen, and, in many instances, to fracture it so as to unfit it for the reception of the crown. But, in every case in which an artificial crown is required, the natural crown is very much decayed; and, in this condition, is very readily removed with excising forceps, nipping it off in fragments, beginning where it is weakest and thinnest, and encroaching on it till it is all cut down—at least, as far as the forceps are available. Yet care is necessary even in this manner of using the forceps, lest the root be fractured or too much jarred.

After such excision with the forceps, the root is to be dressed down for the reception of the crown, with a round, or, better, an elliptical file. But, for this

operation of removing a crown, a very fine, smooth narrow saw, set in a frame (Fig. 58), is, in several respects, preferable to the forceps, it being less liable to injure the root, than the latter. With this,

Fig. 58.



crown is sawed off at the margin of the gum, leaving the end of the root about the form required for reception of the artificial crown. In the process, crown being sustained by the fingers, the saw, kept constantly wet, is applied to the tooth, and passed along its proximal side to the margin of the gum, and then along this through it, cutting it off at right angles with its axis. After the crown has been sawed off, the root is fitted, with a fine, round file for the artificial crown; and, ordinarily, it should be dressed at right angles with its axis.

At this stage of the work, if the pulp remains alive, it should be removed; and the preferred method is by direct operation, in the manner already described (p. 263). It is better, in all such cases, to avoid the use of arsenic for destruction of the pulp. It will often be necessary to destroy the pulp before the crown is removed. For a successful operation it is always preferable that the root have the pulp

FITTING THE CROWN

living. After it is removed, the crown is enlarged to a suitable size, with a diamond drill. If there is any remaining dentine, as is very seldom the case, it may be used for this purpose; but in the common case a spear-pointed drill will be employed, either the bur drill or the four-flute drill. The depth to which the crown is enlarged, will be determined by the length of the root; but it should, in all cases, be so fitted as to retain a pivot—which is the size of the root. The hole is first moistened with water, and then the shaft of the instrument is pressed into it, so that it may be in a line with the cutting edge of the teeth, and midway between the crown and the root, as far as possible.

FITTING THE CROWN

The tooth selected should be of a color to correspond with the natural color of the tooth it is to represent. It should be fitted with the sides or point; and should be so fitted that it ought not to be touched with the finger.

However a different opinion is entertained by Dr. C. Palmer, in which he suggests the grinding of the entire anterior surface of the artificial crown, thus removing the vitrified surface of the enamel; by which it is claimed that the appearance corresponds much better with that of the natural teeth; which, in many cases, at least, is correct. The diameter of the neck of the crown should correspond with that of the articulating surface of the root to which it is to be attached. In fitting the crown to the root, the joint should be made as nearly perfect as possible; for the tooth is thus more permanent and comfortable; an open joint offers a receptacle for the lodgment of food and other foreign substances, where they become vitiated, and produce unpleasant, if not injurious effects. The crown may be principally fitted to the root without a pivot, by dressing the latter with a round or elliptical file, and frequently trying the crown on in its proper position. After having been thus pretty accurately fitted, a trying pivot of soft wood should be introduced, by means of which, grinding it to its exact position, the crown may be fitted to the root in its proper position.

For fitting pivot teeth, Dr. E. Townsend invented a round file, with a counterpart, into which the file exactly fits; with the former of which the root is dressed, and with the latter, the articulating surface

of the crown. This apparatus would be good, were it not for the great difficulty of dressing porcelain teeth with a file. By care, a very complete fit can be made with a round file alone. Some coloring material, as rose pink, for instance, may be put on the base of the crown, and then the tooth, with the pivot inserted, set in its place—when the root will be marked where the crown has touched it, and this can be dressed at the point of contact. This operation is repeated till a perfect fit is attained. This method is to be recommended to those who have had but little experience in adjusting pivot teeth.

Another method of making the articulation is, to dress the end of the root square, and then counter-sink it about half a line deep with a square-ended bur, about three fourths the diameter of the root. The base of the crown is then ground down, by the measure of the bur, perfectly round, so as exactly to fit into the depression in the root. The bur used for counter-sinking the root should have a center-point to fit into the hole in the root, and thus guide the instrument. This method of fitting on crowns is objection-

Fig. 59.



able, by reason of its too great exposure of the root of the tooth. Fig. 59 represents the bur used for

method now very seldom er

method of making an articulation is first described; then take a part in plaster of Paris; and from which to fit the crown. This is advisable only in cases where to avoid annoyance to the patient by the process.

ATTACHMENT OF THE CROWN.

Means of attachment in most common use is by pivots; for which, wood in the natural state is ordinarily employed, though it is much compressed. The kind best adapted is the fine-grain, tough, slow-growth hickory, straight, uniform fiber, which should be well seasoned. For its preparation, take sticks eight inches long, and split them into strips one fourth of an inch square; then, with a draw file, dress them down to a size one third that of the intended pivots; afterward, pass them through three or four holes of the ordinary draw file, thus making them of uniform thickness throughout; and finally, turning the draw file over them through it in the same manner as

with the artificial crown; and this latter should never press against the tooth, on either side of it;—indeed, it is better that there be a small interval on each side.

When the crown is in its proper position, the hole in the root and that in the crown do not always have precisely the same direction; in which case, a pivot will be required, having a curvature according to the variation; and the extent and direction of such inflection, should be carefully observed while adjusting the crown with the trying pivot. The pivot is to be neatly and accurately fitted into the crown first, and then the length of it required for the root, ascertained with the gauge represented in Fig. 60. This gauge

Fig. 60.



consists of a wire of a size freely to enter the pivot-hole, having a little slide with a flange attached. By introducing this wire into the pivot-hole, the slide is pressed back, and the depth of the hole indicated at once. The pivot is then cut off accordingly, and dressed to the proper size and inclination, and gently pressed to its place with the thumb and fingers. Before being introduced, however, it may be wrapped with gold foil, which will serve to protect the dentine

of the root from decay, and also to preserve the pivot. Two or three thicknesses of gold foil, too, may be placed between the crown and the root, so as to make a more perfect joint and exclude the moisture. There is, however, not much advantage in an arrangement of this kind; a thin sheet of Hill's stopping placed in the joint, makes a better adaptation than the gold, and os artificial may be used for the same purpose, and in many instances is far better than either Hill's stopping or gold. The canal in the root above the pivot should be filled with gold; though, in cases where there is a discharge through the root, this would not be admissible.

The canal at the orifice is sometimes considerably enlarged by decay, so that when the crown is fitted, and the canal sufficiently opened for the reception of the pivot, there will be a cone-shaped space which the ordinary pivot will not fill. There are several methods of obviating this difficulty; one of which is, completely to fill the enlargement with gold, and then perforate this filling with the proper-sized drill for the reception of the pivot; or, which is better, to introduce into the canal a polished steel wire of the size of the intended pivot; round this consolidate a filling of gold, having first made retaining points at the proper places in the dentine; finish perfectly flush with the end of the root; and then withdraw

with the artificial crown; and this he never press against the tooth, on either indeed, it is better that there be a spur each side.

When the crown is in its proper position in the root and that in the crown is precisely the same direction; in will be required, having a curvilinear variation; and the extent and direction, should be carefully observed. The crown with the trying piece neatly and accurately fitted, then the length of it required with the gauge represent



consists of a wire of gold, or silver, or steel, having a little sliding piece on the side of the pivot through which this wire can be introduced, and pressed back, and the discharge of the secret once. The pivot is made of soft wood, or of hard wood, dressed to the shape of the root, and pressed to the shape of the root. Before being pressed to the shape of the root, it is with gold or silver.

the pulp of the root, immediately, or at least some arrangement to abate the discharge of pus. For this purpose, some arrangement to close up the shape of pus. For this purpose, some arrangement to close up the shape of pus.

entirely to close up the shape of pus. For this purpose, some arrangement to close up the shape of pus.

consists of a wire of gold, or silver, or steel, having a little sliding piece on the side of the pivot through which this wire can be introduced, and pressed back, and the discharge of the secret once. The pivot is made of soft wood, or of hard wood, dressed to the shape of the root, and pressed to the shape of the root. Before being pressed to the shape of the root, it is with gold or silver.

PIVOTS.

to wear off at the
 as well as to
 of removing the
 some less objection-
 e been experimented
 spects preferable. Gold
 this purpose more than any
 made of this do not become
 wear off; and admit of any desire
 easy removal of the crown. Then
 methods of attaching this kind of piv
 and a very common one is, to fit into t
 the crown a piece of pivot wood—cut it
 with the base of the crown, and perforate
 with the proper-sized drill for the reception of t
 metal pivot, which may be roughened, or barbed
 its sides, and then forced into the place prepared
 it. Another method is, to drill into a block of wood
 insert the pivot, prepared as above, then dress do
 the wood round it till this will fit closely into
 crown; and, after it is pressed in, cut off the
 protruding portion of wood. In either of these metho
 when the wood becomes moist, the metal pivot
 be very firmly retained. This pivot may also be
 tached to the crown by soldering: place the edge

1

... amalgam of gold and mercury,
... mercury by heat. A better method
... is to have teeth manufactured with
... inserted, into which the pivot can be
... may also be attached to the ordi-
... tooth.

... the metal pivot to the root, it is
... fitted tightly to the canal, and introduced
... at any other substance. This is object-
... account of the wearing of the root, certain
... if there is the least jarring or moving
... crown. To obviate this, various methods
... been devised; one of which is, to wind floss
... the pivot before introducing it; but this
... becomes offensive, and requires frequent re-
... Another method is, to introduce a piece of
... into the root, and drill through it for the re-
... of the pivot, which is squared and roughened
... squared to prevent it from turning round, and
... to secure it from drawing out. But if it
... desirable to remove the tooth occasionally, the
... should not be barbed.

are fitted in with the screw, though they are sometimes placed in without this, and gold foil packed around them to retain them. They may be made to rest on a square pivot, by being drawn, in their manufacture, on a square wire, instead of a round one. For the escape of pus, as already referred to, the pivot may be made of hollow wire, with a hole through the crown of the tooth.

A plate tooth, with a metallic pivot attached, may be used instead of the ordinary pivot tooth; and this is in some cases required, on account of the malposition in which the teeth antagonize. But in all cases where a plate tooth is used, it should have a metallic base to rest on, and cover the end of the root. Properly to construct this, an impression must be taken, and models and countermodels made, and the base swaged; and then to this the pivot tooth are attached. Irregularity of the teeth, especially of the root on which the crown is to rest, may require a peculiar adjustment of the pivot, which may be very happily effected by the method just referred to.

Occasionally, bad consequences follow the operation of inserting a pivot tooth, the most frequent of which is, inflammation of the periosteum. This manipulation is very liable to induce this condition where there is an inflammatory diathesis; in which

of the improved methods of inserting teeth on plate~~==~~
Under favorable circumstances, however, they ma~~==~~
be worn with great comfort and usefulness, from fiv~~==~~
to fifteen years.

out being required to submit to it; and, indeed, the majority, before middle age, lose in this manner from four to ten teeth, and many, all. The following are some of the objects for which a resort is had to this operation:—

1. To obtain relief from pain, caused either by disease of the pulp, by inflammation of the periosteum, or by any other affection involving the teeth, that can not be readily controlled without their removal.
2. To prevent pain in future. This, of course, has reference only to those teeth which are very much decayed, or rendered useless by any cause, and which are liable at any time to occasion disease in the parts about them.
3. To save sound teeth from the attack and ravage of decay. This implies those teeth which, by their offensive condition, would prove injurious to healthy teeth.
4. To relieve a diseased condition of the contiguous parts, such as alveolar abscess, neuralgia excited by dental irritation, diseased antrum—and sometimes, indeed, remote parts, which are in many instances affected by diseased teeth.
5. To anticipate and obviate irregularity. Of this there are many cases, in which all the teeth can not be accommodated with a proper position in the arch.

approach. In all such cases, great care should be exercised, and a thorough examination made. There is often extensive decay on the proximal portion of the tooth, that is not apparent at first view.

The constitution is also to be noted—its peculiarities, tendencies, and susceptibilities; as these will often modify the operation. A highly nervous temperament will not endure an operation that one of a different character will undergo with impunity. There may also be idiosyncrasies and conditions that will forbid the extraction of a tooth. One of these, and not the least formidable, is a hemorrhagic diathesis.

The manner of performing the operation is an important consideration: it should not be precipitate or hurried. A very good criterion is, that the eye should critically follow, and the mind attentively comprehend every movement of the hand and instrument. It is a very common method, to seize the tooth, turn away or shut the eyes, and make the most rapid motions possible, regardless of consequences. Accidents, such as breaking the tooth, fracturing the alveolus, laceration of the soft parts, and rupture of the blood-vessels, are very liable to follow a hurried execution; and there are many cases on record, in which injury has resulted from a rapid application of force in the extraction of teeth.

The ancients were cautious in this particular: it is recorded of them, that they made extracting instruments of lead, to prevent injury from the employment of too great force. It is difficult, indeed, always to determine what amount of force may be necessary for the removal of a tooth in any given case; though by long and close observation, it may be pretty accurately calculated; and it is important for the operator to know it, so as to prepare for the emergency, and to select the instrument appropriate to the occasion. In order to be successful, an operator must be confident of his ability, and, to be so, must be possessed of it. He should be familiar with the anatomical structure of the parts to be operated upon; should understand the physiological and the pathological conditions of the parts adjacent; and should properly appreciate their influence on, and their connection with, the teeth.

There is a great difference in teeth with regard to their facility of removal. Those most difficult to extract, possess the following peculiarities: shortness and thickness of crown; in the incisors, thickness—the edges of the superior and the inferior meeting squarely on, or deviating but little from their points; freedom from prominences on the crowns of the molars and bicuspid, their masticating surfaces being smooth; regularity in arrangement, all being in cor-

rect position and in contact with one another; color slightly yellow; denseness and thickness of alveolus; unyielding firmness of the soft tissues; lack of prominences on the gums to indicate the size and position of the roots. Another class of teeth, differing in characteristics from those of the above, are also very difficult of extraction, namely: those having crowns of medium length and of a diameter at the neck much less than at the masticating surface; roots long and divergent, and in some cases considerably curved; and often a very firm union with the alveolus, so that a portion remains adhering to the tooth when it is extracted; which occurs more frequently with the superior cuspid teeth than with any others; and often the septum between the roots is so firmly embraced by them, especially when they converge, that it is brought away with the tooth on its extraction. Bony union of the teeth has been enumerated as one of the occasional obstacles in extraction of the teeth; but this rarely if ever occurs—the mode of development almost precluding the possibility of its existence—so that it need scarcely be reckoned. Exostosis of the root sometimes renders extraction very difficult, especially when the enlargement attaches to the point of the root, and forms a bulb larger than the diameter of the root elsewhere. It is then like a ball in a socket, and, if the walls of the alveolus are thick and

firm and closely embrace the root, the tooth is very securely retained. Exostosis of the same extent in the inferior as in the superior teeth, will render the latter the more difficult to remove, because of the greater density of the inferior maxilla; and it has been maintained that this cause would produce a like difference even in the normal condition of the organs; but experience does not warrant the opinion. The superior molars have more numerous and more divergent roots than the inferior; and the roots of the anterior superior teeth are much larger, and consequently have a greater amount of attachment, than the anterior inferior ones. In a healthy condition, the periosteum of the root has comparatively little sensibility; but in proportion as it is subjected to acute disease, is the sensibility, and thus the pain consequent on the removal of the tooth, augmented.

Instruments adapted to all the different forms and locations of the teeth, are requisite in the various operations of extraction. It is impossible to remove all teeth in a proper manner with but three or four instruments, as recommended by some.

For any kind of successful manipulation in the mouth, and especially that involved in the extraction of teeth, the patient should be placed in such a position as to make him the most comfortable, and to secure to the operator the greatest facility of execu-

tion. But different positions, of course, will be required for the removal of different teeth. Finally, there should be as little show of preparation, and as little display of instruments as possible—thus to avoid exciting the nervous apprehensions of the patient; and the operator should at all times exhibit a gentle and encouraging deportment, yet work promptly and surely.

INDICATIONS FOR EXTRACTION.

The most common and imperative indication is, continued and violent toothache. In all cases where the teeth are diseased and painful, and can not be restored to health, they should be removed. There are, however, few cases of diseased teeth, that cannot be relieved by the present methods of treatment, so as to remain in the mouth with some degree of comfort and usefulness. Alveolar abscess terminating on the outside of the face, or tending to it, always indicates the removal of the offending tooth. Chronic inflammation of the investing membrane used to be considered an indication for extraction; but it is found that many cases thus affected, may, by judicious treatment, be restored to comparative health. Ulceration of the investing membrane clearly points to extraction as the remedy. Teeth that have no

rary teeth, may indicate the removal of one or more of the latter. It is important to understand the true indications for the removal of temporary teeth; in these, as in the permanent teeth, apparent indications are liable to be mistaken for real ones. Teeth may sometimes, even though undecayed, produce nervous affections, and in such a manner as to render their removal necessary. This indication is most frequent with teeth affected by exostosis.

A high state of inflammation in the contiguous parts, is regarded by some as a counter indication; but it can be such only in cases in which the inflammation would be increased by the operation; and this would happen only where there is a decided inflammatory diathesis; which peculiarity can be readily detected by careful observation.

EXTRACTING INSTRUMENTS.

Numerous and various instruments have been employed for extracting teeth; and each of these has passed through various modifications. Imperfection and inadaptation have, till within a few years, characterized them all in a marked degree, as indicated by the numerous changes they have undergone. Two general classes comprehend them all—represented by the key and the forceps. The former makes its

attachment on one side of the tooth, coming in contact with but a small portion of it, and has a resting point for a fulcrum on the adjacent parts, the gum and the alveolus. The latter embraces the tooth on both sides, and has no fulcrum resting on the adjacent parts. There are other instruments somewhat different from these in their application; but the principle on which they operate, is the same. For instance, the elevator has a point of embrace or contact with the teeth, and a fulcrum or resting point on the adjacent parts, the power being applied to the handle, as to a lever. The screw makes its attachment inside of the tooth, instead of outside, like the forceps, and does not touch any other part.

There should always be at hand a sufficient number and variety of instruments to meet every case, however rare its occurrence. Desirabode recommends the employment of but four instruments for the removal of all the teeth: the first is a forceps, and the other three are nothing more than so many different forms of the elevator. He was not familiar with the present improvements in extracting instruments, or he could not have made such a recommendation.

THE KEY.

The principle of this instrument was, at a very early period, brought into requisition for the extraction of teeth; it is, emphatically, an old instrument. It consists of a shaft six inches long, with a handle four inches, attached at right angles, while the hook is attached laterally at the other end of the shaft, and the bolster, either movable or fixed, to the side of it, immediately below the articulation of the hook. This instrument has passed through a great variety of forms and modifications; having the shaft straight, curved, or double-curved; the fulcrum large, small, flat, round, long, short, fixed, movable, and anterior, posterior, or opposite to the point of the hook. There has also been a great variety of forms of the hook; and it has been made with machinery attached, to control its grasp, the object of which is, to prevent the instrument from slipping off the tooth, and skill in the use of which would doubtless add to the efficiency of the instrument. The principle of the forceps, too, has been combined with the key, and probably with very decided advantage.

The *modus operandi* of the key is worthy of some consideration. The hook is attached to the shaft directly above the bolster, and starts off at right

angles with its vertical axis, but curves down to the point, almost or quite as low as the base of the bolster. When properly constructed, the hook embraces the tooth at the neck on one side, and the bolster rests a little below this on the other. When the instrument is applied to a tooth, the center of the shaft is the axis of motion; but, as force is applied to the instrument, this axis is transferred from the shaft to the base of the bolster, which is the center of motion the moment it is fixed on the gum and alveolus, and the shaft describes an arc about it. Now, as a result of this motion and arrangement, the line of force is at an angle of from forty to sixty degrees with the axis of the tooth; and hence it is at this angle that the tooth must be extracted, if at all. The axis of power exerted on the tooth by the instrument, is in a line from the point of the hook to its attachment to the shaft; and the line of this force has its termination below the neck of the tooth on one side, and just above the crown on the opposite side. The angle formed by the line of power with the axis of the tooth, is different in the different relative positions of the key to the tooth. If the instrument is applied to an inferior molar, with the bolster on the inside, the angle of the line of force with the axis of the tooth is about forty degrees; but, if placed on the outside of the jaw, as recommended by some, the angle con-

tained by the line of power and the axis of the tooth, is sixty degrees or more. The line of force is not changed by any form the hook may assume ;—it may be regularly or irregularly curved, or be turned at right angles, and yet the line of force is not changed. Indeed, this line can not be changed, except by changing the relative position of the hook and its attachment. This application of the power constitutes one of the prominent objections to the use of the instrument: the force is applied at too great an angle with the axis of the tooth, and hence, in numerous instances, it is broken off. The bolster of the key rests, in the operation, on the gum, on which it exerts great pressure, and which it always bruises, and frequently lacerates in a cruel manner; the pressure exerted by the bolsters of the variously constructed keys differs but little; though, perhaps, the bolster which has a broad base, and attached to the shaft by a joint, would cause less pain to the patient by its pressure, and be much less liable to lacerate or cut the gum, than the small and permanent one. The pressure of the bolster on the gum and process is always greater than the power required to extract a tooth; and this extreme pressure and its consequences constitute another strong objection to the use of the key. The power being applied at a disadvantage, much more is required than when economically applied.

This instrument is so seldom employed for the extraction of teeth, that any very special directions as to its use will scarcely be required; yet a few general suggestions may not be out of place. Whether a tooth should be drawn inward or outward depends on its position and inclination. As a general rule for the removal of the molars, the bolster should be placed on the inside of the inferior teeth, and on the outside of the superior. For removing the lower teeth of the left side, the operator should stand at the right of the patient; and for the teeth of the right side, in front or at the right. For the inferior teeth of the right side, he should stand at the right of the patient; and for the left superior, in front of him. There have been a great many different opinions as to the manner of applying and using the instrument. One recommends that "the teeth should be always turned towards the tongue." Another, "that the fulcrum should be so placed that it would not come in contact with the tooth." Another directs: "Place the fulcrum on the margin of the gum." Another: "Place the fulcrum on the gum below its margin." Another suggests, "that the fulcrum be placed on the side of the tooth opposite the point of the hook." Again, we are directed "that the tooth should be drawn from the higher alveolus." This great diversity of opinion as to the manner of using the key, as well as

the great variety of changes in its form, is evidence that it is, at best, a very imperfect instrument. It is impossible to embrace a tooth as deep with it as with well constructed forceps; and with it, the liability to accident in the extraction of teeth, is much greater than with any other instrument. A strong advocate of this instrument says that "the key *always* produces injury; but the greatest skill exhibits the least injury."

FORCEPS.

The forceps are the most efficient extracting instruments in use; and the improvements made in them during the last few years have been very great; indeed, twenty years ago, they were not made with any special adaptation whatever, and were totally unfit to be used for the extraction of teeth; but now, they are constructed with such various shapes and curves as to facilitate their approach to the teeth, whatever their position in the mouth may be, and to fit all the various forms, and make the most perfect embrace of the teeth possible. Forceps, with the present improvements, take a deeper and more thorough hold on the teeth than any other instrument. The beaks may be made so thin that they will penetrate between the roots and alveolus, and the adaptation so

complete that the instrument will not slip or move from its position when placed. The form of the beaks should be such as to fit the crown without pressing on it, and yet perfectly embrace the neck of the tooth; and the entire instrument of such form and curve as to give to the hand, arm, and body of the operator the best position for ease and facility of execution.

There are various opinions as to the position relative to the patient which the operator should occupy while extracting teeth with the forceps. Some recommend different positions for the removal of different teeth; but it is preferable, on many accounts, to occupy as nearly as possible the same position in the removal of all; and this is at the right and a little back of the patient.

The forceps for removing the superior incisors are straight, and have thin beaks, which are sufficiently broad to embrace the anterior and the posterior surfaces of the teeth entire (Fig. 61); and they should

Fig. 61.



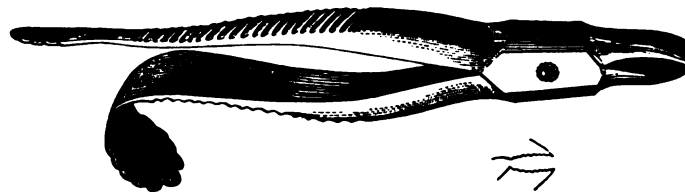

be much broader for the centrals than for the laterals. The points should not be so broad, however, as to

come in contact with the contiguous teeth, in the rotary motion made to break up the attachment. The same principle in regard to the width of the forceps is to be observed for the lateral incisors and cuspids. The ordinary straight, root forceps, may be employed for the extraction of the lateral incisors; though, for this purpose, it is desirable that their beaks be somewhat thinner than usual. For the superior cuspid teeth, the ordinary bicuspid forceps are frequently used; but their beaks are commonly too narrow, and those of the central incisor forceps too thin. The cuspid forceps should be about as wide as those for the central incisors, with the thickness of the bicuspid forceps (Fig. 62), and with a

Fig. 62.



greater concavity, so as to fit the neck of the tooth. The superior bicuspid forceps have narrow, thick, and quite concave beaks, and the instrument is straight, or nearly so; though for the second bicuspids, especially in a small mouth, it should have some anterior curvature. (Fig. 63.) One pair of forceps will serve for both sides, though it is desirable to

have one for the first, and another for the second bicuspid. For the removal of the bicuspids, there is

Fig. 63.



a form of forceps with thick, smooth beaks, and of such a form as, by pressure, to force the tooth from its socket, taking advantage, for this purpose, of the conical form of the root. The superior molar forceps, a pair for each side, have one of the beaks a single concave, to embrace the palatine root, and the other a double concave, with a projecting point from the center of the beak, to pass into the bifurcation, and with the edge of the beak so formed as to embrace the two palatine roots. The concavity and curvature of the beaks should be first just sufficient to accommodate the crown of the tooth. These forceps should have a double curve, to facilitate their approach to the teeth—an anterior curve just above the joint, and a downward curve just below it; sometimes, also, a lateral curve above the joint, throwing the instrument more toward the angle of the mouth. (Fig. 64.)

For the second molars, the forceps should have a little more curve above the joint, than for the first.

A third pair of forceps for these teeth, and especially for the roots before they are separated, have the inner

Fig. 64.



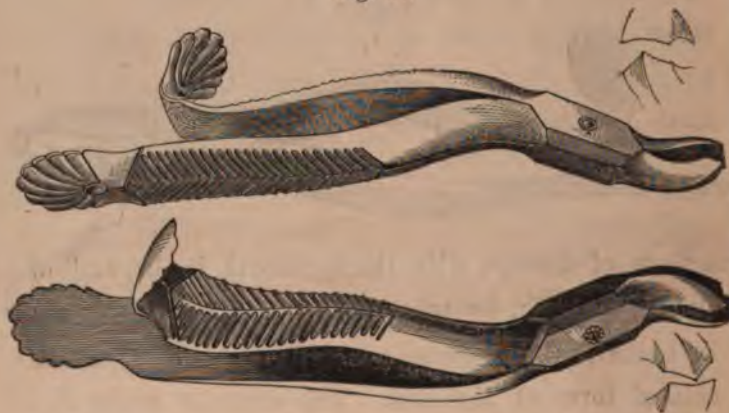

beak similar to the one above, and the outer a curved, attenuated, sharp point, to pass between the

Fig. 65.



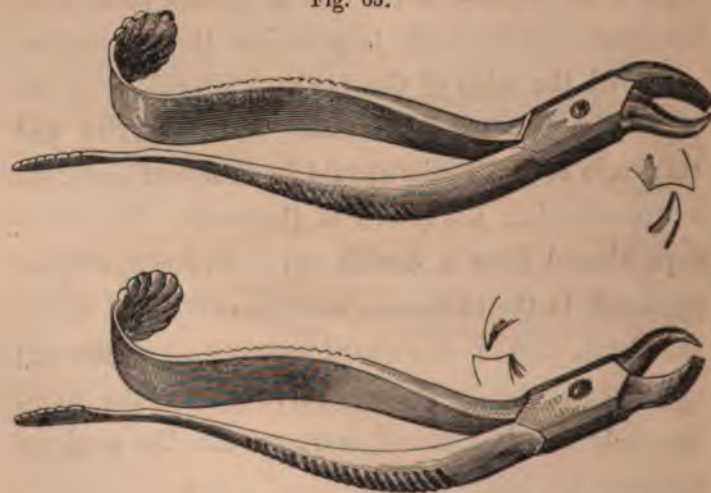

buccal roots (Fig. 65.) The forceps for the superior *dens sapientiæ* have two single-concave beaks, made

to embrace the tooth, as though it were cylindrical, or nearly so, at its neck. The instrument has two curves, or rather angles, the one forward, and the other downward, so that its handle is somewhat anterior to, but almost parallel with, the axis of the tooth. (Fig. 66.) It is a principle that should be

Fig. 66.



observed in all forceps, that the handle of the instrument when placed upon the tooth be as nearly parallel with the axis of the latter as possible, and as

Fig. 67.



nearly in a line with it as the location of the tooth, the size of the mouth, and other circumstances will admit.

The forceps for the inferior incisors may have

ment, and the inner beak of each being longer than the outer. The beak should be of sufficient breadth to embrace the entire side of the tooth, of double-concave form, with a ridge and a long point in the center of the beak, to pass into the bifurcation of the roots. The inner beak of these forceps should be longer than the outer; for the teeth on which they are designed to operate, have an inward inclination, and the outer alveolus is higher than the inner.

A pair of forceps for the left side, similar in form to those for the right, would be preferable to the ordinary left forceps, when the mouth can be opened wide; and the curvature of the handle of this instru-

Fig. 71.



ment would be toward the center of the mouth, instead of outward, as that of the right forceps. With this form of forceps, more power can be exerted than with the ordinary left inferior forceps.

Forceps for the removal of the inferior *dens sa-*
entia have large single-concave beaks, to make general embrace of the tooth, and have but a curve, which is between the joint and the point, and almost a right angle. (Fig. 71.) One pair of forceps of this kind is quite sufficient for both the right and

root. All the ordinary elevators make a fulcrum of the alveolus or of an adjoining tooth; but some operators, in using this instrument, contrive to make a fulcrum of the thumb or one of the fingers; which is the preferable way.

HOOKS.

These are formed so that the point shall embrace the root and remove it, without resting on the surrounding parts. The root is removed simply by

Fig. 77.



pressure, applied in the proper direction. Of the various forms of this instrument, there are the forward hook, the backward (Fig. 77), and the compound (Fig. 78), which last includes the former two.

Fig. 78.



These are valuable instruments, but require care in order to avoid injuring the surrounding parts.

SCREW.

This is a cone-shaped instrument, with a very definite, sharp screw-thread; the manner of using it in the operation of extraction is, to screw it into the root. It will be required of various sizes to correspond with those of the different roots to be extracted. It is commonly attached to the handle by a permanent shaft (Fig. 79); but, sometimes, it is

Fig. 79.



made with a square shaft fitted into a socket handle (Fig. 80), by which arrangement the handle is used only to introduce the screw; and this serves only as a support to a frail root, the forceps being then brought

Fig. 80.



to bear in connection with it, for the removal of the root. A screw-tap, of the same form as the screw, should accompany it.

When the screw is combined with the forceps, for the purpose of supporting the root and preventing it from crushing while it is removed with the forceps,

the latter is of the same form as that of the ordinary straight root forceps, with the shaft of the screw attached in the joint. In some, the screw is attached with a spring and ratchet, so that it can be drawn out, seized between the beaks, and introduced into

Fig. 81.



the root; and then these are slipped on the root, which they embrace and remove. In others, the screw is fixed; but the movable screw is to be preferred. (Fig. 81.) An arm attached by a joint, and bearing a pad, to rest as a fulcrum on the other teeth, is sometimes attached to the shaft of the screw; but this is objectionable because of its liability to impede the action of the instrument, and also to injure the adjoining teeth.

GUM-LANCET.

Of the various forms of the gum-lancet, the most common is that with the round point, and with the blade from two to four lines wide, and from half an inch to an inch long, attached to a shaft and handle; the whole being about six inches in length. The instrument should have a keen edge on the sides, two

or three lines from the extreme point. It is sometimes made with the edge square; but the round edge is the better form. The edge is parallel with the handle in the ordinary lancet. (Fig. 82.) This

Fig. 82.



form is used for separating the gum from the buccal and palatal surfaces of the tooth. A lancet with the edge transverse to the shaft is required for separating the gum from the proximal portions of the teeth. The blade of this should be of the same general form as that already described, except that it should be quite narrow—in no case more than two lines wide. (Fig. 83.) Gum-lancets are made with the

Fig. 83.



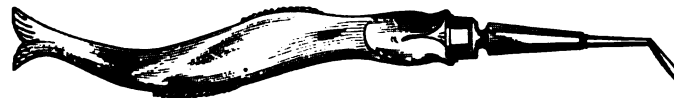

blade set in a socket on the end of the shaft, so that it can be rotated and set to any angle, to meet every case.

A very ingenious instrument, invented by Dr. Merry, and denominated "Merry's Revolving Gum-lancet," has recently been brought to the notice of the profession. This is a very excellent instrument—

EXTRACTION OF TEETH.

The gum and lense, and would obstruct the free passage of the forceps to the proper position on the tooth. It is sometimes necessary to make a vertical incision in the gum, even after it has been separated, directly opposite the root. But it is in many instances necessary to cut away a portion of the free margin of the gum, in the extraction of roots that are partially covered by it; and there is no objection to this method in any case where it may at all facilitate the extraction; for this portion of the gum, if let remain, is always absorbed or sloughed away after the extraction of teeth. It is also sometimes necessary to dissect the gum somewhat from the alveolus, in those cases in which a deep hold on the tooth or root is required, and in which the alveolus is either cut or embraced by the forceps. The character and position of the tooth will somewhat modify the extent to which the gum-lancet should be used.

EXTRACTION OF THE TEETH.

In the following remarks it is the design to convey those principles obviously involved in the extraction of the teeth with forceps, and in the extraction of roots with forceps, elevators, and screw extractors. — After an examination, the gum should be perfectly separated from the

of the following methods may be adopted: the gum may be dissected from the alveolus, and the latter cut away with the thick cutting instrument, so as to expose the root sufficiently for extraction with the root forceps; or, after the gum is dissected up, the alveolus and the root may be together embraced, and the former broken and removed with the latter. This is a rather rough method of operation, though it is often adopted. Or, an elevator of the proper form may be introduced between the root and the alveolus, and the root thus dislodged.

The screw, either simple or compound, is a valuable instrument for the removal of these roots. But the gum should be separated even when the extraction is to be accomplished with this. The canal in the root should first be enlarged with a taper drill, of the same shape as the screw, till all the softened dentine is removed. Then the screw, selected of proper size, having a very sharp thread, is introduced till it takes a strong hold in the solid dentine, especially if it is the simple screw. In some instances, while it is being introduced, the root will be loosened. In using the screw in connection with the forceps, it is not necessary to introduce it with the same firmness as when the screw alone is employed. In the use of the screw-forceps, the screw is embraced in the beaks, and introduced; then, the forceps are passed

up on the root, or between it and the alveolus, if need be, the screw serving to sustain the root under the pressure of the forceps. The attachment of the root is broken by a rotary, or an inward and outward movement, as the case may require.

Superior Cuspids.—For the removal of these teeth, the central incisor or the bicuspid forceps may be used; though usually, the beaks of the former are too thin, and those of the latter, too narrow. The forceps appropriate for the removal of these teeth, have broad, deep, concave beaks, so as to embrace the tooth as completely as possible; and they are thick, so as to possess sufficient strength. The gum being separated, and the forceps adjusted on the tooth, the attachment is broken up, either by an inward and outward, or by a rotary movement; the former will be far more frequently brought into requisition, since these teeth are generally so firmly attached that they can not be loosened by the latter; but the skillful and experienced operator will often combine the two, with the happiest effect. These teeth have larger roots than any others in the mouth, and the alveolar process, especially the outer plate, closely invests them; and thus they are very firmly fixed in the sockets, and are also more frequently found curved than the roots of the incisors. Often, in extraction of the cuspids, a portion of the outer wall of the alve-

olus is broken off, and comes away with the tooth. But this accident is not attended with any serious results; indeed, in the preparation of the mouth for artificial teeth, it is desirable that it be broken away somewhat.

The movement in the extraction of a tooth should always be very deliberate—never sudden and violent. A very good criterion in regard to the rapidity of movement, is, that the eye should follow and distinctly recognize every motion of the forceps, the tooth, and the contiguous parts.

The removal of the roots of these teeth is far more difficult than that of the incisors. Frequently the gum has to be separated up two or three lines on the alveolus, and the latter broken in with the forceps before the root is removed. The compound screw is often very valuable in the removal of these roots, the simple screw not commonly being of much avail, since the force necessary to extract the root, is generally so great that the screw alone will not take sufficiently firm hold to accomplish it. The elevator is not a very efficient instrument in the removal of these roots.

Superior Bicuspids.—For the removal of the bicuspids of both sides, one pair of forceps is quite sufficient (see Fig. 63). These forceps are without any curve; though, in a small mouth, for the second

bicuspid, a slight anterior curve would be desirable, since it would admit the instrument to a better position on the tooth. These forceps properly adjusted on the tooth, according to the directions already given, the attachment is broken up by an inward and outward movement, carried just to the extent necessary to accomplish the object; and then, traction is applied to remove the tooth from the socket. This application of the force is specially adapted to the first bicuspid. Rotary motion should be very seldom applied to these teeth, because their points generally terminate in a bifurcation, and it is impracticable thus to detach them without breaking off, at least, one of the roots; and, where they do not bifurcate, they are so much compressed as generally to forbid such a force. Occasionally, however, there is but one root, and this is nearly cylindrical, as will be indicated by the cylindrical form of the crown and neck of the tooth; and, in such cases, the rotary may be combined with the inward and outward motion. The root of the second bicuspid commonly has no bifurcation, is usually somewhat compressed; and, in general, the rotary motion may be combined with the inward and outward in its extraction. There is occasionally, however, some curvature to the roots of these teeth; but very seldom is it sufficient to cause any difficulty in their removal. The skillful and

experienced operator will, in most cases, determine very accurately the size, shape, and position of the roots by the peculiarities of the crown; and the attention of the young practitioner should be directed very closely to this point, till he is able to arrive at accurate conclusions. For the removal of these teeth, there are forceps with thick, peculiarly-formed beaks, constructed to take advantage of the conical shape of the roots. The instrument is placed on the tooth at the border of the alveolus, or, if need be, a little beyond it; and then, the process having been first cut away, firm compression is made on the handle of the instrument, and thus great pressure on two sides of the root,—which are relatively as two inclined planes,—by which the tooth is forced directly from its socket, without either the oscillating or the rotary motion. This instrument is rarely ever applicable to the removal of any other teeth than the second bicuspid, and occasionally the central incisors, and then only when the roots are very tapering. The roots of the bicuspid, especially the second, are usually not difficult to remove. Sometimes, however, the first bicuspid has two well-formed roots, somewhat divergent, that are difficult to remove, especially if the decay has eaten away till there is little of the tooth left for the instrument to take hold upon. But, frequently, if one of the contiguous teeth is absent, a lateral seizure will remove the root at once.

Root forceps with narrow, thin beaks, which may be readily forced between the root and the alveolus, are very valuable for the extraction of all small roots.

The screw, whether simple or compound, is not applicable to the extraction of the roots of the bicuspid.

A bicuspid will sometimes stand somewhat out of the true circle, and the contiguous teeth approximate so that it will not pass between them. In such a case, the principal part of the movement for its detachment should be in the direction of its inclination. The cuspid teeth are sometimes found in the same condition, and a similar application of force for their removal is to be made; indeed, this method is appropriate to all cases where the teeth stand out of a proper position and the contiguous teeth impinge on the space.

Superior Molars.—The first and the second superior molars have each three roots, one palatal, and two buccal; the palatal being the largest and longest, and the anterior buccal larger than the posterior. The palatal root diverges very considerably from the axis of the tooth; while the buccal are often parallel with it and with each other; but they sometimes diverge in both directions. Occasionally, the divergence of some or all of these roots, is so great that

they can not pass out of the socket without either fracturing the alveolus or breaking off one or more of the roots. On the contrary, there is sometimes such a convergence of the buccal roots, that the intervening portion of bone is necessarily brought away with the tooth. Indeed, the three roots are sometimes found all in contact, forming an irregular conical root; but this is a condition of unnatural development.

The appropriate forceps being firmly fixed on the tooth, an outward and inward movement is applied, and traction at the same time. In the examination of these teeth, to ascertain the force necessary for their removal, two particulars have to be considered; the firmness of the attachment, and the position and inclination of the roots. When these teeth, as they occasionally do, stand somewhat outside of the correct position, great care must be exercised in their removal, especially if the contiguous teeth impinge. In small mouths, the contiguous impinging tooth is liable to be injured by the pressure in extraction; but this injury may be avoided by directing the pressure backward. Commonly, the first effort made to break up the attachment, should be outward; except where the tooth stands inside of the circle, or where it is decayed very much on its inner side, while its outer remains firm. In those cases in which the roots

diverge so much that they will not pass out of the socket, without tearing away some of the wall of the alveolus, it would be impossible to break up the attachment by an inward movement; for the palatal roots brace the tooth, and the inner process is very strong and unyielding. Where a molar is decayed on its proximal sides, and the contiguous teeth encroach on it, so that it can not pass out directly between them, it must either be cut away with the chisel or file till it is small enough to pass out or be drawn from between them.

The decay on the buccal or palatal sides often extends below the gum, and even below the border of the alveolus; or there may be extensive softening of the dentine of the crown; and in either case, the gum and process must be cut away sufficiently to admit a firm hold on the root where it is strong enough to sustain the embrace of the forceps.

Extraction of Roots.—The extraction of the roots of the superior molars is not attended with much difficulty when they are separated by decay, or are easily broken apart; the method then is the same as for single roots. They should be deeply embraced with the curved, sharp-pointed root forceps (see Fig. 68), and rotated to break up the attachment, traction being applied at the same time. It is very rarely necessary to resort either to the elevator or to

the screw for the removal of these roots. The greatest difficulty is experienced when the bifurcation is deep, and the roots all adhere firmly together. In such case, the same force is required for their removal as before the crown was decayed off. The root forceps, shown in Fig. 65, can be very effectively used in the extraction of these roots. The round, sharp beak is passed between the buccal roots, the other beak embracing the palatal; and with this hold, by an inward and outward movement, the root is removed. These forceps are not applicable where there is but one large conical root. For the removal of roots of this form, the wisdom-tooth forceps, or those with similar beaks, are required. When it is necessary to dissect off the gum, and cut away the process, in order to obtain a firm hold of the root, this should be done in preference to crushing in the process with forceps—except, indeed, it may be the case of a very irritable patient, who will not tolerate a protracted operation; in which case, it is better to complete the operation at a single effort.

REMOVAL OF THE SUPERIOR DENTES SAPIENTIÆ.

There is not usually much difficulty attending the extraction of these teeth. The appropriate forceps for this purpose (see Figs. 66 and 71) have two large

single-concave beaks, so formed as to embrace the neck of the tooth, without any reference to the bifurcation or the number and position of the roots. Ordinarily, the attachment of these teeth is broken up by the inward and outward movement; but where a single, round, conical root is clearly indicated, the rotary movement would be preferable, or the rotary in conjunction with the inward and outward. These teeth sometimes stand out of the true position, more frequently inclining outward, as already suggested in another place; and the direction of the force for their extraction will correspond with this inclination.

Sometimes these teeth are very difficult to extract; and this difficulty is dependent on the following circumstances: first, an anterior inclination of the tooth, so that it stands at a considerable angle with the adjoining tooth, and in contact with its posterior proximal surface, the posterior border of the process being thick and firm, and extending down full on the crown of the tooth; and second, the existence of several roots, with great divergence, irregularity, and curvature. The removal of a tooth in the first of these conditions is often a very protracted operation, fraught with much pain to the patient and considerable labor to the operator. Such preparation must be made, as will permit a free egress of the tooth from the socket, before an effort is made, for its

extraction. This is effected either by cutting away the portion of process behind the tooth, so that it may be forced backward sufficiently to let it pass out of the socket, or by cutting away enough from the anterior portion of the tooth; or, if the posterior proximal surface of the second molar is decayed, it may be quite as well, and more convenient, to cut this down so as to permit the ready removal of the tooth.

Physic's forceps can be used very effectively for the extraction of these teeth, when they occupy such a position, provided the root is straight, or has a posterior curvature; but if there is an anterior curvature, the tooth is most difficult to extract, and Physic's forceps would be wholly inefficient—except to break off the tooth. In such case, the posterior portion of the process should be cut away as much as possible. Physic's forceps are frequently employed for the removal of these teeth, when they occupy a correct position; but their use is somewhat objectionable, especially in the following respects: the instrument acts first on the principle of a wedge, being forced between the teeth; and then on that of a lever, the second molar being the fulcrum; and hence, when it is employed, the second molar must always be present, and it is liable to injury from the pressure which may do violence to the periosteum, or fracture and scale off portions of the enamel. But if the first

molar is absent, there is almost as much liability, with the Physic's forceps, of loosening the second as of extracting the third. Indeed, it is always objectionable to use a sound tooth, under any circumstances, as a fulcrum for an extracting instrument.

A wisdom tooth the roots of which are irregular in number, inclination, and curvature, should be grasped firmly, and an oscillating force applied, sufficient to remove it from its socket. There is nothing pertaining to the removal of the roots of these teeth that involves any different principle or application of instruments from that given for the removal of the teeth themselves. The anterior inclination which so often renders the whole tooth difficult of extraction, very seldom affects the removal of the roots. These are, in general, easily extracted with the common curved root-forceps.

EXTRACTION OF THE INFERIOR INCISORS.

In the extraction of these teeth, either of the forceps described for the purpose, may be employed. The beaks should be quite narrow and thin (see Fig. 67). The instrument well fixed on the tooth, the attachment is broken up by an inward and outward movement, the rotary being seldom applicable, since, in general, the roots are flattened, and in many cases

quite thin, so as to be incapable of turning in the socket. Care must be exercised in the oscillating movement, and especially where the tooth to be extracted stands out of the proper position, and the contiguous teeth incline together; though this is of little consequence where the teeth are all to be removed. When the crowns of these teeth are short and thick, the roots are shorter, thicker, more conical, and more nearly cylindrical; and, in the extraction of such, the rotary may be combined with the oscillating movement.

There is seldom any superadded difficulty in the removal of the roots of these teeth, the same instruments and movements being applicable as for the removal of the teeth themselves. The only difference in any respect is, that where the teeth are decayed off far down, the forceps should be forced down on the process, in order to obtain a firm hold on the root. Neither the elevator nor the screw is ever required for the removal of these roots.

INFERIOR CUSPIDS.

These teeth may be removed with the inferior bicuspid forceps of the right side; though an instrument of the same general form, but of less curvature would be preferable, since with such, the required movement

for breaking up the attachment could be more easily given. They commonly have long, round, conical roots, not so large as those of the superior cuspids, nor so difficult to extract—seldom having any curvature, and thus being susceptible of detachment by the rotary motion. They often stand so much anterior to the true circle, that an attempt to thrust them inward, would be liable to break or loosen the lateral incisors. Their situation, as indeed that of all teeth, should be strictly attended to before any attempt is made to remove them.

The crowns of these teeth decay off, and leave the roots standing, far more frequently than do those of the superior bicuspid. But there is no difficulty in the removal of their roots; and the only indication is, when they are deeply decayed, to pass the forceps far down on them, either first cutting away the process or embracing it, as the circumstances may warrant; the former method being preferable. After the root is extracted, the fractured pieces of process, if any, should be removed.

A long, tapering screw may sometimes be advantageously used for the extraction of these roots, when they are decayed so deeply that an extensive breaking away of the process would be incident to their removal with the forceps. The elevator, however, is rarely ever called in requisition here.

INFERIOR BICUSPIDS.

These teeth, two in number on each side, have one root each, and that generally round, or nearly round, and not so long as that of the cuspids; and have a smaller diameter at the neck than they. They require extraction, forceps for each side, as already described (see Fig. 69). They may be removed either by a rotary, or by the inward and outward movements both combined. With the handle of the forceps thrown very far out of a line with the axis of the tooth, it is always more difficult to be removed accurately in its socket; a straight instrument is better for the rotary motion. In the removal of these from the right side, when the mouth is small, care should be taken that too much pressure is not exerted against the anterior tooth. This accident is liable to happen in the removal of the second bicuspid, than in that of the first, and especially when the mouth can not be opened wide. As the tooth is forced out, the forceps are liable, without some attention, to strike the superior teeth, and in this way fracture them or scale off their enamel. In many cases, forceps with a forward and an outward curvature combined, would be very desirable, for facility in approaching the tooth; but with such a combination of curves, the operator loses control of the instrument.

nations to the axis of the tooth, being in some cases divergent from, and in others parallel with it, and in others convergent, or curved together so that their points almost meet. The forms of the crowns will give some indication of the inclinations of the roots: if the former are short, the latter are so, and *vice versa*; if the diameter of the crown is about the same at the masticatory surface and the neck, the roots do not diverge; if the crown is *long* and of uniform diameter, the roots will be either parallel or convergent; and if the angles on the crown are not sharp and well defined, the roots most probably curve together at the points. If, however, the angles formed by the masticatory and lateral surfaces of the teeth are sharp and well defined, the roots generally diverge.

Forceps adapted to each side are required for the removal of these teeth. These forceps have a prominence, or point, in the center of the beaks, to pass into the bifurcation; and, in separating the gum, it is important to dissect it away, and, if need be, even cut away the margin of the process, so that the bifurcation may be well exposed, to admit the forceps to a proper position on the tooth, without obstruction. The tooth being firmly grasped in the proper manner by the forceps, is moved gradually, but steadily, inward and outward, to break up the attachment, and then drawn from its socket. In the removal of

these teeth from the right side with the ordinary forceps, there is great danger of undue pressure on the anterior contiguous teeth; which is to be avoided by directing the pressure backward in the operation. And there is also danger of injuring the upper teeth with the forceps; which may be obviated by wrapping the point of the instrument with a small napkin.

In the removal of the inferior molars of the left side, the application of force is the same—an inward and outward movement—but the handles of the forceps occupy different relative positions to the teeth to be extracted; passing directly out at the front of the mouth, instead of at one side. In consequence of this arrangement, the operator can not exert the same force on them, as, with the proper forceps, on those of the right side. Very little traction can be employed in connection with the oscillating movement, but the attachment must be almost wholly broken up before beginning to lift the tooth from the socket. But in extracting the teeth on the right side, with the proper forceps, traction is always combined with the inward and outward movement.

In the extraction of the roots of these teeth, little difficulty is experienced after the decay has proceeded so far as to effect their separation. They are then embraced with the appropriate forceps, and removed as single roots are elsewhere. These for-

ceps have narrow, thin, sharp beaks, turned to almost a right angle. With them, the root is embraced, and moved inward and outward till loosened, and then removed. When the mouth is large, and can be opened wide, the slightly curved root forceps are convenient, and the rotary movement may be employed with them, if the roots are not very much curved, flattened, or firmly set. The removal of these roots is more difficult when the bifurcation is low down, and the roots remain firmly attached together, and especially when they diverge. If the bifurcation is not too low, and the attachment not too firm, the roots may be separated with the separating forceps (Fig. 85), and then removed singly, as in other cases. This is the preferable method, when

Fig. 85.



there is much divergence; but if the fangs can not be separated, they may be extracted with the forceps shown in Fig. 74. The round, curved, sharp beaks are passed down between the roots, and the whole is removed at once; the attachment being broken up on the principle already described.

These teeth sometimes have but one, large, round,

conical root; and there is seldom, if ever, enough curvature of the roots to render extraction difficult. The ordinary inferior-molar forceps are not well adapted to the purpose: for the central points of their beaks will prevent a perfect adaptation. The broad, single-concave beaked forceps are best adapted; the curves and general forms of which, except the beaks, are the same as those represented in Fig. 71. The removal of teeth having this kind of roots is easily accomplished. Rotary movement would be applicable here, if the exact form of the root could be ascertained before extraction; but it is, in general, the safest course to employ the inward and outward movement.

INFERIOR DENTES SAPIENTIÆ.

These teeth require, for their removal, the broad, single-concave beaked forceps, the beaks curved at a right angle with the handle, and the handle straight. This instrument fixed deeply and firmly on the tooth, the attachment is to be broken up by the inward and outward movement. These, more frequently than the superior *dentes sapientiæ*, stand out of the proper position; their variations and the manner of obviating the attendant difficulties, however, being about the same—at least, so far as deviation is concerned.

Physic's forceps may be used here with greater facility than on the upper teeth.

These teeth frequently exhibit but a very small portion of the crown through the gum. Being erupted with an anterior inclination, the tooth comes in contact with the posterior portion of the second molar, and is thus checked in its external development. Thus the crown is left partially covered with the gum, which frequently inflames, and even suppurates, remaining in that condition for a considerable time, to the great annoyance of the patient. Such teeth are difficult to remove; first, because of their inclination and contact with the second molar; and secondly, because the crown is more than half below the borders of the thick, firm alveolus, rendering it impossible to obtain a firm hold of the tooth, without cutting away a portion of the alveolus. In such cases, it is generally best to make a free excision of the alveolus all round the tooth, sufficient to permit its easy removal.

EXTRACTION PREPARATORY TO THE INSERTION OF ARTIFICIAL DENTURES.

Whenever there is a number of teeth to be removed, the method and the duration of the operation will depend on the following circumstances: first, the

number to be removed; second, the firmness of their attachment; third, the patient's power of endurance; and fourth, the manner in which the immediate parts are affected. Where the number to be removed is considerable, and the attachment feeble, or not very firm, and the patient's power of endurance good, the extraction may be as rapid as is consistent with efficiency. In many such cases, from three to six teeth may be removed, without any relaxation, by the operator, of his hold on the parts with the left hand. This is generally practicable with the front teeth of the lower, and frequently with those of the upper jaw; but it is not proper to remove more than three or four of the molar teeth, without respite, even when they are quite loose, or have but a feeble attachment in the socket. The gum should, of course, be well separated previously to the operation. Only so many teeth should be removed at one sitting as the nervous system will allow without too great a shock. In many instances, however, it is practicable so far as this is concerned, to remove at once all the teeth in the mouth. In the extraction of a large number those most easily removed should be first taken, so as by degrees to bring the patient to the more severe operations. If there is a manifest hemorrhagic diathesis—a disposition to bleed freely from the capillaries, as well as from the larger vessels—but two or

three teeth should be removed at a sitting, lest uncontrollable hemorrhage ensue.

After all the teeth are removed from one or both of the jaws, the gums and alveolus should undergo a trimming process : all detached, flabby, or prominent portions of the gums should be dissected off; the whole ridge made uniform; all loose portions of the alveolus removed; all the prominent points and sharp edges cut down; and the whole border of the process rendered as smooth and even as possible. By this means, the healing of the parts is facilitated, and they assume the desired condition and form in much less time, and with far less soreness and inconvenience.

CONDITIONS TO BE OBSERVED IN EXTRACTION.

Such conditions are often found to exist in the system, as indicate the necessity of great care in the operation, or of prior treatment, or forbid the extraction of the teeth altogether. Of these conditions, the following are some of the more obvious :

Extreme debility.

Great nervous irritability.

Excessive local inflammation, especially where it tends to the other parts.

Much irritability of the parts intimately connected with the teeth.

Pregnancy, and all uterine irritations.

A tendency to epilepsy.

In many cases, where there is great debility, so painful an operation as the extraction of a tooth, will cause extreme, and sometimes alarming prostration. This, however, may be anticipated, by prior invigorating treatment, continued till strength and tone are obtained sufficient to endure the operation. This treatment may occupy considerable time; while an urgent case may arise, in which the removal of the offending tooth is immediately demanded; in which case, it is proper to administer stimulants—brandy or wine, or such as the case may seem to require. By such means the system may be so invigorated as to withstand the shock of the operation with comparative fortitude.

There is in some cases a highly irritable condition of the nervous system, that almost absolutely forbids the extraction of teeth, convulsions being sometimes produced, in such cases, by a simple operation. This remark does not of course apply to facial neuralgia that may be either partially or wholly produced and kept up by diseased teeth; neither general nor local neuralgia would be aggravated by an operation of this kind. Accompanying general nervous irritability, there is usually excessive dread of an operation, such as to occasion rapid prostration—even

greater and more rapid than that caused by the operation itself. In such cases, if the extraction is effected immediately, it will give relief; but where the excitement has been very high, and the tension for some time great, the depression after the operation will be correspondingly great, and considerable time be required for complete recovery; indeed, the shock is sometimes so severe as to occasion confinement for several days. Treatment for quieting the nervous system, consisting in agents of a sedative character, may be employed previously to the operation: stimulants, as a general rule, should be avoided.

Where there is a high state of inflammation in the immediate parts, especially if there is a general inflammatory diathesis, the propriety of extracting the teeth is questionable. Under such circumstances, there is probably less danger in the extraction of the inferior teeth, than of the superior. Where the inflammation has a disposition to extend, it is liable to go to the head from the superior maxilla, and to the fauces and throat from the inferior. In cases, then, where there is excessive inflammation in the immediate parts, accompanied by a general inflammatory condition, both local and general antiphlogistic treatment should be adopted.

Extreme irritability, or a diseased condition of parts having an intimate connection with the teeth,

as the immediate surrounding tissues, the salivary glands, and the throat, is a circumstance admonishing to great caution in the extraction of teeth, especially when such condition does not depend on the teeth for its exciting cause or modifying influence. It is, however, very generally the case, when any of the parts having an intimate relation with the teeth, become in any way affected, diseased teeth will exercise an injurious influence on them. If the necessity for the removal of the offending tooth is not too urgent, the parts that may be diseased about it, should be brought to as good a condition as possible.

Pregnancy and uterine irritation frequently produce strong sympathetic influences on the teeth, and especially on those which are in an irritable condition: even sound teeth may be thus affected, so as to occasion great annoyance. Such teeth are frequently presented for extraction; but these cases should always be thoroughly examined before deciding as to the propriety of an operation. As a consequence of this sympathetic connection between the teeth and the uterus, the latter, when in an irritable condition, is very liable to be affected by any special violence to the former. In many cases, under such circumstances, the extraction of a tooth is attended with pain in the uterus; and in cases of pregnancy, where there is debility of the parts involved, abortion is

liable to follow the operation. It is the duty of the patient, under such circumstances, to notify the operator of the condition; or, if the latter has any knowledge of it, it is his duty to become fully acquainted with the circumstances, and then to conform to the indications. In such case, treatment will avail but little to prepare the system for the operation. The better method is to adopt palliative treatment; which, if the affection is wholly sympathetic, must be directed to the organ producing the difficulty. But if the affection is in part local, then topical treatment is also indicated. When there is a suppression of menstruation, there will be an increased disposition to hemorrhage; and in the extraction of the teeth of a patient of hemorrhagic diathesis, this is a point to which observation should be very specially directed: here, of course, a remedy for the obstruction would meet the difficulty.

Persons subject to epilepsy should be very cautiously treated in all operations on the teeth, and most especially in their extraction. It is not probable, however, that an operation of this character would increase the tendency to epilepsy; but any undue excitement is liable to produce a paroxysm of the disease; and hence the operator should proceed to his work with as little parade as possible; yet, not stealthily; the patient should be thoroughly aware of

what is to be done; for, of all patients, such a one is the last that should be deceived. Of course, in a case of this kind, there can be no prior treatment that will avail anything; the most that can be done is, to await the fittest opportunity in respect to the paroxysms. There is no more liability to fatal results with such patients than with others.

CHAPTER XII.

ACCIDENTS IN THE EXTRACTION OF TEETH.

THE accidents liable to occur to the teeth and the contiguous parts in the operation of extraction, were formerly far more frequent than at present. This results from the existence of more perfect instruments and of more accurate and extensive knowledge. Formerly, very few studied the peculiarities of the teeth, either in their physical or anatomical structure; their peculiar forms, as indicated by their crowns; their anatomical and physiological relations to the contiguous parts and to one another; and their attachment as affected by the character and structure of the tissues about them. The instruments employed, too, were, till within a few years past, very crude in their forms, very inapplicable in that part which embraces the tooth, inappropriate in their shapes, and defective in their manner of applying the force in the operation. But these causes of accidents, so far as the better part of the dental profession is concerned, have been in a very marked degree diminished.

Some of the accidents attendant or consequent on the extraction of teeth, are of a grave character. Permanent deformity has sometimes been occasioned by extensive laceration of the soft parts, or by fracture of the alveolus and of the maxilla. Intense and protracted suffering frequently, and death sometimes, follows such accidents.

HEMORRHAGE.

Excessive and obstinate hemorrhage in some cases follows the extraction of teeth, occasionally resulting seriously and even fatally. There is in some constitutions a hemorrhagic diathesis, so that from a small wound, or even a scratch, there will ensue persistent bleeding. This condition is dependent, first, on a lack of tone in the bloodvessels, so that they fail to contract at an injured or ruptured point; and secondly, on a peculiar condition of the blood, such as to prevent ready coagulation, as, when there is a relative deficiency of albumin and fibrin. • It is one of the most important duties that ever devolve on the dentist, to make a correct diagnosis in cases where there is a tendency to hemorrhage. Close attention to the following points, will assist much in arriving at a just conclusion. In persons of a hemorrhagic tendency, there is a lymphatic, serous temperament;

a lack of tone in the soft parts—a :
 tion; the skin pale, and devoid of
 appearance; the eyes and hair of lig
 flow of saliva and mucus abundant
 indications, much may be learned s
 perly directed inquiries of the patie
 disposition to hemorrhage on being
 in his own case, or in that of his rel
 former, under what circumstances;
 extensive or slight wound; from le
 sels—from arteries or veins; or, wh
 immediately, or after the lapse of so
 patient has never met with an a
 to occasion excessive hemorrhage,
 relatives have, and a tendency to
 pected in the case, the operator
 whether there is a similarity of t
 constitutional tendencies between
 such relative.

There are certain conditions in
 hemorrhage would be more likely
 others; as, for instance, when there
 relaxation, or deficient tone, in the s
 the vascular; and also, when the
 sion of any periodical discharges.
 excessive hemorrhage from a ruptu
 there is no constitutional hemor

extraction is not urgent; and that is determined by the peculiar condition there is a lack of tone in the vessels contract—then the treatment should be of a different character; and, if the blood is in good state, the only treatment necessary; but if the blood is in a bad state, other treatment will be demanded, of which is to produce an increase of albumin and fibrin. It is always best to wait until after the operation, if at all practicable, until the system can be had as will bring the system to a normal condition.

Of the several methods of arrest the proper one in a given case will be determined by the circumstances. Styptics, or agents which act directly to the ruptured surface, will produce coagulation of the blood, and stop the flow, without anything else. This will be efficient in those cases in which the action will produce contraction of the vessels as well as coagulation of the blood. A class of agents will fail to accomplish the object in which case, in addition to them, compress will be made upon the part. Indeed, in many cases compress will effect all that is desired without other application.

There are several methods of app

much caution. After this, the packing should remain in the socket from one to three days, and then be removed very carefully, one piece at a time, lest the ruptured vessels be opened and the hemorrhage caused to recur.

The object in applying a compress is to bring it to bear upon the aperture of the wounded vessel, and in this way to prevent the escape of blood, till coagulum is formed and the opening permanently closed. The operator should ascertain the precise point from which the blood flows, and form the compress so as to bear full upon it. If the flow is from all the wounded surface, then the compress must be made to conform exactly to that throughout.

Another method of making the compression, is to force softened wax into the socket, so as to fit it perfectly; remove it and chill it in cold water; and then introduce and make compression upon it in the manner already described, following, throughout, the general directions. Another, and probably better method, is, to form cones of wax cloth, as near the shape and size of the root removed from the socket as possible. This material is prepared by dipping thin linen into melted beeswax, withdrawing it and letting it cool, and then cutting off strips of from a fourth to a half an inch wide, and rolling them to the proper size and shape. Having softened this material

by heat, and freed the socket of coagulum, introduce and press it firmly into place, making the compression on it as already directed. This makes a very efficient compress for many cases.

Plaster of Paris is sometimes used on the principle of a compress. Having the plaster mixed of the proper consistence, and the cavity clear, fill completely with it, let it set, and then make compression on it in the usual manner.

The root of the tooth is sometimes returned to the socket to serve as a compress. It possesses the advantage of having a perfect adaptation. This method of compression may be made more thorough by immersing the root in melted wax, and then, before this becomes too hard, introducing it into its original position. This makes a very perfect and efficient compress. If the crown is still remaining, when the jaws are closed it will come in contact with the opposing teeth, and thus be kept firmly in place, without anything further. It may be removed carefully after from one to three days. In cases where there is hemorrhage from the entire wounded surface, there will be a considerable flow of blood from the margin of the gum, even after plugging up the socket, and making compression by either of the methods described. In such case, after the socket is plugged up as already described, a plate is so formed as to fit

tightly over the gum, and draw its margin down closely upon the compress. This pressure on the bleeding edges of the gum, checks the flow of blood there. The plate must be held down by the means already described. It is sometimes difficult to obtain an accurate fit for the plate, so as entirely to prevent the blood from continuing to ooze out. In such cases, make the plate to conform as nearly as convenient to the part; then fill up its concavity with plaster of Paris, mixed to a proper consistence; and then place the whole upon the part, till the plaster conforms exactly to it, and retain it there till the plaster sets. This is then used for the compress. Or the inside of the plate may be thickly coated with softened gutta-percha, instead of plaster, and pressed upon the part in the manner already described, and employed in the same way.

It will often require considerable discrimination to determine the best method of obtaining compression. Very great difficulty is occasionally experienced when a portion of the process has been broken away, or the soft parts have been lacerated.

Various preparations are used as hemostatics. These agents serve to check hemorrhage in two ways: first, by facilitating a coagulation of the blood; and secondly, by producing a contraction of the orifice of the ruptured vessels. It is proper in all cases

to use styptics in connection with the compress. The following agents have been used as styptics: tannic acid, creosote, nitrate of silver, chlorid of zinc, sulphate of zinc, oil of turpentine, muriate of iron. The methods of applying these different preparations are the same. The agent is simply to be retained in contact with the part till it has exerted its influence. A solution of tannin in alcohol with creosote, equal parts, makes a very powerful styptic; or tannin and creosote alone is perhaps equally efficient.

The actual cautery is sometimes used to arrest hemorrhage; but the propriety of using it in cases where there is a manifest hemorrhagic diathesis, is exceedingly doubtful. When the cauterized surface is sloughed off, the hemorrhage is liable to recur with increased vigor, indeed, is certain to do so in almost every case when there is a strong predisposition. Constitutional treatment may be employed to anticipate hemorrhage; and it should have in view an increase of the relative amount of red corpuscles, albumen and fibrin, in the blood; and also the production of a normal tone of the system. Saline purgatives may be used with very decided advantage, followed with acetate of lead, in connection with opium; the effect of the lead being to increase the coagulability of the albumen and fibrin. Care should be exercised, however, in its administration.

Excessive hemorrhage will sometimes occur from very slight wounds; death has been known to ensue from simply scarifying the gums. Mr. C. desired the removal of the first superior molar. The gum was separated from the neck of the tooth with the lancet, in the usual manner, when he refused to have anything further done, and left the office, there being a slight discharge of blood from the gum. After a few hours, the hemorrhage increased so as to cause alarm to the friends. The patient was some eight miles from a dentist, and a physician of rather moderate skill was called to the case. He probably acted according to his best knowledge, but failed to arrest the hemorrhage, and succeeded in convincing the friends that no one else could do better. The flow of blood continued three to four days, proving well-nigh fatal, but at last abated, and the patient recovered. In this case, a properly directed compress would have checked the bleeding in a few minutes.

Another case: Mrs. T. had nine teeth removed. The operation was not followed immediately by unusual hemorrhage; but, within two or three hours, the flow of blood had increased to an alarming extent, so as to run from the mouth in a continuous stream. The indications were that the patient would soon die. She had become very weak. On examination, the blood was found issuing only from the socket of one

root of an inferior molar. The mouth and socket being cleansed of blood and coagulum, it was perceived that the hemorrhage was from a small artery at the bottom of the socket, spouting out in jets with the pulsations. The treatment consisted in rolling up pledgets of cotton very tightly, saturating them with creosote and tannin, and forcing them in on the bottom of the socket, so as to make compression upon the bleeding vessel. The socket was then filled up, compression made, and the head bandaged in the manner already described. Thus the hemorrhage was immediately checked, and did not return. The constitution of this patient was of a scorbutic diathesis.

Excessive bleeding often does not occur till considerable time after an operation; and it may come on without any exciting cause, or be induced by vigorous muscular exercise, or by any intense mental excitement. Everything of this kind should be avoided, where there is a predisposition to hemorrhage, and everything invited, that would tend to maintain the equilibrium of the circulation and the utmost quiet.

FRACTURE OF THE ALVEOLUS.

The ordinary fracture of the alveolus is a matter of no considerable consequence, if it receives proper attention. This fracture occurs to a greater or less extent under the following circumstances: first, when there is great divergence of the roots, so that the tooth can not pass from its socket, unless one or more of them are broken off, or the alveolus fractured; second, where the tooth is forced out of the socket at a very considerable angle with its axis; third, where the alveolus is very firmly attached to the roots, and is very thin toward the points of these. Usually, the fracture is of that part which forms the socket of the tooth removed; and when this is the case, it is of but small moment. It sometimes, however, extends far beyond this, involving the alveolus of from one to four of the adjacent teeth, and causing very serious injury, even the loss of the teeth themselves. Extensive fracture, however, is far less liable to occur now, than when less perfect instruments were employed. When the key was in general use, extensive fracture of the alveolus was frequent; but with the forceps, it is comparatively rare.

When an accident of this kind does occur, all of the detached portion, whether large or small, should be removed. A pair of bone nippers, or enucleating

forceps will answer for this purpose. If there is much attachment to the soft parts, it should be dissected off, and then removed. If such fractured portions are permitted to remain, inflammation, and oftentimes sloughing of the gums, will ensue; necrosis of the bone is also sometimes produced by detached bone remaining in contact with the living.

Sometimes extensive fracture occurs, involving the adjacent bony structure. In the case of Mr. W., in an effort to remove the first superior molar, the outer wall of the alveolus was separated from the other teeth. The fracture extended almost to the zygomatic process, and detached a portion of the floor of the antrum, as well as a part of its outer wall. After the removal of this detached portion, there was a considerable external depression, that very much marred the form and symmetry of the face.

Fracture of the alveolus should always be guarded against as carefully as possible. It always makes an unfavorable impression, on the mind of the patient, which in many cases no explanation can obliterate. Whenever the accident does occur, the disagreeable knowledge of it may, if practicable, remain a secret with the operator.

adapted instruments, or in the unskillful use of good ones. It is of very common occurrence when the key is employed for extracting, even in the hands of those who claim to be skilled in its use. And with forceps, too, of the primitive form, the teeth were so frequently broken, as almost to preclude their use as extracting instruments. This accident usually occasions great pain to the patient, as well as protracts the operation, and diminishes his confidence in the ability of the operator. One such accident will create more prejudice than fifty skillful operations can obliterate.

In all cases where a tooth is broken, the root, if possible should be removed; for, if it be not, continuous or periodical pain, inflammation, alveolar abscess, and like affections, are liable to ensue. The remark is often made, when teeth are broken, that the gums will close over the roots and thus effectually protect them, and no disagreeable consequences will follow. In no ordinary case will the gums unite over even the smallest portion of root that may have been left in the socket.

REMOVAL OF A WRONG TOOTH.

There is very rarely any excuse for the removal of a sound, healthy tooth in the immediate vicinity of a

diseased one, unless it be in a case of those deep-seated, hidden affections which are difficult to diagnose. It sometimes happens, however, that a sound tooth is removed; and when a mistake of this kind is made, the diseased tooth should also be at once removed, and then, if the conditions are favorable, the healthy one should be immediately replaced. The circumstances most favorable for such replacement, are, a good constitution in a state of health, and a normal condition of the mouth, especially of the gums and mucous membrane, so that the attachment would take place with as little inflammation and soreness as possible. If the tooth is necessarily kept out of the mouth many minutes, it should be placed in water at about blood heat; and before the replacement, the socket should be thoroughly cleansed of coagulum. The tooth is then introduced, pressed firmly to place, and allowed to remain without disturbance or irritation, till the attachment has become complete. During the time it is reuniting, treatment may be required to counteract inflammation. Meager diet, abstinence from stimulants, and quiet, should always be recommended in the case.

This operation has been wholly condemned by some very good dentists. Dr. Koecker declares that it should never be attempted. But numerous successful cases, well attested, give assurance that it may

very frequently be accomplished with the most satisfactory results. Mr. T., aged 15 years, of good constitution, and in good health, and with the mouth principally in a normal condition, had the second inferior bicuspid of the left side removed by mistake, the first molar being the offending tooth. The former was at once put into cold water, and the latter forthwith extracted. The socket of the bicuspid was then cleansed, and the tooth replaced. There was slight soreness for a few days, after which the tooth was found to have made a firm and permanent reattachment; and from that time to this—twenty-five years—it has remained perfect, and is now as healthy, lifelike, and valuable as any other tooth in the mouth.

Since the issue of the first edition of this work, many cases have come under the observation of the writer, in which detached teeth have been replaced, and become as firmly fixed in the sockets as before removal, and remained in apparently a healthy condition so far as the attachment is concerned. In some of these cases very unfavorable conditions were present.

So numerous and successful have these cases been, that the feasibility of replacing teeth that have been improperly removed, is a matter no longer to be controverted, and especially when favorable conditions exist—good health and tone, both general and local, and the parts involved not too much fractured and lacerated.

DISLOCATION OF THE INFERIOR MAXILLA.

The dislocation of the inferior maxilla is an accident of not very frequent occurrence. In persons of lax muscles and with large mouths, the operation of extracting teeth is liable to produce it; sometimes when the operation is on the upper jaw, but more frequently when it is on the lower. In the former case, it is an effect of the patient's effort to open the mouth; but in the latter, generally that of the movement of the jaw by the instrument. The dislocation consists in a downward and forward movement of one or both of the condyles, so that they are thrown out of their sockets, and rest in front of the anterior rim. In such case, the mouth is distended to its utmost, the chin thrown down on the breast, and deglutition and speech rendered impossible. Sometimes but one condyle will be thrown out; in which case the jaw is thrown downward and to one side.

This accident seldom or never occurs with patients who have small mouths or firm muscles. When it does happen, however, the dislocation should be promptly reduced. Of the various methods of accomplishing this reduction, the one most commonly employed, which is very efficient, is as follows: if both condyles are dislocated, place corks, or some similar

substance, between the superior and the inferior molar teeth of both sides; and then, with the fingers of both hands, make firm, steady pressure on the chin upward and backward, thus forcing the condyles downward and backward into their proper places. If but one condyle is out, the cork should be applied only on that side, and in the manner already directed. Another method is, to substitute the thumbs of the operator for the corks, placing them in the same position between the teeth, and manipulating with the fingers on the chin, as before. The patient should be placed in a recumbent position for the operation. Another method is, to make downward and backward pressure on the coronoid process, and in this manner cause the condyles to glide into their places. This accomplishes the reduction without taking hold of the jaws, or placing a fulcrum between them.

This accident is far more liable to occur the second time in the same case. In extracting the lower molar teeth for one who has suffered a dislocation, or is predisposed to it, the lower jaw should be very firmly supported with the left hand; or, the accident may be prevented by placing a bandage under the chin, and over the head, so that the mouth can not be opened to its furthest extent; and this is the surest method. In all cases after an accident of this kind,

the patient should abstain from solid food for a few days, or at least till the soreness is abated, and avoid everything promotive of inflammation.

SYNCOPE.

Syncope, or fainting, is frequently brought on by extraction of the teeth, and even by other operations upon them; indeed, it is sometimes produced simply by cutting the gums, or by the sight of blood, or, in some instances, by dread of an operation. It consists in an intermission of the heart's action, and consequently irregularity of the circulation of the blood, accompanied with a temporary suspension of the functions of the brain and a loss of consciousness. Difficult or suspended respiration, lividness of the skin, and inability to move, are the external indications of the condition. There are no constitutional appearances known, by which a predisposition to syncope can be determined: persons of all apparent conditions and peculiarities are subject to it. The most strong, robust, and healthy sometimes faint under the most trivial influences; while others, of the weakest and feeblest constitutions, can not be brought into this condition by any ordinary means; so that nothing can be predicated of appearances as to such predisposition. The fainting may occur once or twice in the same case, even under the most sim-

ple operation, owing to some temporary condition of the system, and never happen again under any circumstances whatever.

It sometimes comes on before, sometimes after, and sometimes during, the operation. There is greater liability to it after a recent meal than after digestion is completed, since the nervous energy, during digestion, is directed to the stomach and its appendages, and thus the circulating apparatus has less of nervous force.

The frequent occurrence of syncope indicates a constitutional predisposition to it, and may enable the operator to anticipate it to some extent, by the aid of stimulants, such as brandy, or, what is in some respects preferable, a galvanic current. The patient subject to such affection, should be placed, for an operation, as nearly as practicable in a recumbent position—especially for the extraction of teeth—and his mind kept as tranquil as possible.

To restore the patient from syncope, place him in a horizontal position, the head quite as low as the body, and apply volatile stimulants to the nostrils, and dash water on the face and chest. All compression should be removed from the body, especially from the chest, as it would constrain the action of the respiratory muscles. This remark is peculiarly applicable to female patients. This treatment will usually be quite sufficient to effect a rapid reaction and resuscitation.

tained over the patient, having reference to the following points: the breathing should be free and easy, without irritation of the throat or bronchia; the skin should not become blanched, but should retain a florid, lively color; but the great criterion is the pulse, and the indications given here should be strictly observed and obeyed. In order that the operator may follow every indication, he should be familiar with the manifestations of the pulse in different constitutions, and under different circumstances. During the administration of ether or chloroform, the pulse usually becomes more frequent; but it should not be much accelerated, nor its strength and fullness be much diminished. Enfeebled or irregular pulse should in all cases be regarded as a warning; and if the feebleness and irregularity be very marked, the operator should desist. In some instances, death has occurred after a few inhalations; but perhaps only in the use of chloroform. This fact indicates that the first effects of the administration should be very closely noted.

The degree to which the anæsthesia should be carried, is a matter about which there is much diversity of opinion. Every condition of it, from that of simple allayed irritability to that of complete insensibility and unconsciousness, has its advocates. But the extent to which the administration may be carried,

will be suggested by the indications already referred to, and, if these are unfavorable, should be determined at once. Mere nausea, however, without any other unfavorable symptom, is not a counter-indication in the use of ether or chloroform.

The method of administering chloroform is the same as that for ether, except that, in the use of the former, more care and closer observation are required. Chloroform is more rapid and powerful in its action than ether, and hence more liable to do injury; but, independently of this fact, it is generally believed that the former is less safe than the latter, when taken into the system, especially by inhalation. A mixture of ether and chloroform, or chloric ether—usually equal parts of chloroform and ether, but the proportions are sometimes varied—is used by some; the object being to secure greater promptness than with ether alone, and incur less danger than with chloroform; and it is probable that a mutual compensation in these respects is thus to be attained.

If either chloroform or ether has been administered to entire unconsciousness, the patient should be permitted to pass out of the condition spontaneously; for, after such a revival, there will be less liability to unpleasant feelings, as headache, depression, and nausea. The fingers of the person administering the chloroform should be kept on the carotid, since the

state of the circulation will be better recognized than by the radial artery, and it is a convenient point for observation. In favorable cases it is preferable to continue the inhalation till total muscular relaxation.

When a condition arises in which respiration is suspended, and the circulation partially or altogether stopped—a condition of imminent peril—certain measures must be resorted to for the patient's recovery. Efforts must be directed to a recovery of the circulation, by friction, motion, etc.; but to re-establish respiration, is the first, immediate, imperative consideration. Any or all of the ordinary measures for re-establishing suspended respiration may be employed. Cold water should be dashed in on the face and on the throat and chest, and volatile spirits applied to the nostrils; the glottis stimulated with a feather, or some such implement to excite it to action; and artificial respiration, by the approved method, should be at once adopted. A galvanic current, too, may be brought into use to excite the respiratory muscles to action, and also upon the circulation. In all cases of apnea of this kind, prompt and efficient measures should be immediately taken; for a delay of a few minutes may be attended with fatal results.

nitrous oxide will sustain respiration for an time.

To a patient in an anæsthetic state, it readily administered as chloroform or ether patient under its influence, is quite as man with any other agent, and the anæsthesia but not as prolonged without continued admi

It is scarcely justifiable in ordinary dent to use a more heroic general anæsthetic th here referred to.

LOCAL ANÆSTHESIA.

Because of the frequently prejudicial and fatal consequences to which systemic an liable, local anæsthesia has been brought i sition; the first method of accomplishing t

Congelation.—This was effected by th tion of two parts of pulverized ice and o applied by means of an instrument of the description: a vulcanized India-rubber tu five inches long and one inch in diameter, its superior extremity by a screw-cap, and o inferior, which latter is slightly enlarged an so as to leave two lips to reach down on th the tooth; within the tube, a follower and spring, the latter forcing the former down to

rubber ball with the proper valves, and the points from which proceed the spray, and these all connected by the proper sized flexible tube.

It will be observed that there are variously formed points, single and double, straight and curved: these are required for the various purposes to which the instrument is applied.

For the extraction of teeth, the double point is applicable, throwing a jet upon the gum each side of the tooth at the same time. The single points are required where an incision or excision is to be made.

This is a very valuable instrument, and is extensively used in minor surgical operations, and is especially adapted to the dentist's use. Ether is perhaps as yet the best agent employed. Rhigolene, a far more volatile fluid than ether, has been used to a limited extent, but owing to its exceedingly rapid evaporation, its action is too violent, and not so easily controlled.

EXTRACTION BY ELECTRO-MAGNETISM.

The employment of electro-magnetism in the extraction of teeth was introduced to the profession some ten years ago; and at one time was extensively used. There is a great diversity of opinion as to its efficiency for relieving pain; for, while some

have been disposed to assume that, when properly employed, it would, in the majority of cases, mitigate pain, and, in many, obviate it altogether; others, after having thoroughly tested it, as they affirm, maintain that it does not produce insensibility to any appreciable extent, and consequently does not relieve the pain, but that, at most, it only complicates the sensations, the pain of the tooth-drawing becoming involved in the confusion of other feelings, so that the patient can hardly decide whether he has been definitely hurt or not!

In using this agent for the process of extracting teeth, the susceptibility of the patient to its influence must be carefully regarded. Some persons are so peculiarly constituted that an electric current is almost intolerable to them; while others will receive a strong current with pleasurable sensations. To the former, the electricity would be as painful as the extraction of the tooth; but to the latter, when properly applied, it mitigates, and in many cases altogether obviates, the pain. The reason of this difference in its action is not very clearly understood. Several theories in regard to it have been advanced, but none of them sufficiently plausible to challenge conviction.

Again, the manner in which, and the condition of the parts to which, this agency is applied, are to be

closely observed. Where there is acute periostitis, an electric current, even though feeble, would produce intense pain, and should not be applied; though, in such cases, it has been suggested that an application of the charged sponge to the gums will produce insensibility.

APPLICATION.

The method of application is very simple. Any ordinary battery, of convenient form, may be employed for this purpose. It should be uniform in its action, and the vibration as short as possible. The common zinc-and-copper battery, with the sulphate-of-iron solution, is perhaps the most convenient and safe. One pole of the battery—no matter which—is attached to the forceps, and the other to a handle of size and form convenient for the patient to grasp. To ascertain his susceptibility, the current should always first be tested on the patient, by placing the handle and the forceps one in each of his hands, and letting it on first feebly, and then gradually increasing it till he experiences the sensation just beyond the elbows; when, finally, it is to be slightly weakened. The gum having been separated, the forceps, with its appendages, is adjusted to the tooth, the connection made by placing the handle in the patient's hand, and the tooth at that moment removed. It has been re-

commended by some to place the forceps on the tooth, and complete the circuit, as above, with the current very feeble, and then gradually increase it to the proper force for the operation. In some instances, perhaps, this would be the preferable mode.

Another method of producing insensibility by an electric current is, to place two moistened sponges, connected with the two poles of the battery, on the gum, one on each side of the tooth, keep them there a few moments, and then operate. This method, however, has not yet been sufficiently tested to ascertain its merits.

INDEX.

- Atrophy, 29.
 - cause of, 30.
- Amalgam, 90.
- Adhesive foil, 67.
- Actual cautery, 65.
- Arsenious acid, 45, 266.
 - application of, 68.
- Alveolar abscess, 97.
 - treatment of, 99.
- Attachment of an artificial crown, 314.
- Accidents in the extraction of teeth, 388.
- Anæsthetics, 410.
- Application of electro-magnetism, 422.

- Broaches, 101.
- Bur drill, 96.
- Breaking of the teeth, 402.

- Chloroform, 410.
- Chemical abrasion, 37.
 - cause of, 38,
- Comparative liability of the teeth to decay, 63.
- Caries of the teeth, 42.
 - causes of, 52.

- Caries, exciting causes of, 56,
 - consequences of, 65.
 - treatment of, 67.
 - Crystal or sponge gold, 88, 174, 198.
 - Classification of decayed cavities, 183.
 - Creosote or carbolic acid, 241.
 - Chloride of zinc, 243.
 - Conditions to be observed in extraction of the teeth, 342.
 - Cylinder or block filling, 159.
 - Cobalt, 271.

 - Deposits, 18.
 - points of, 20.
 - Denuding, 35.
 - Drills, 99.
 - Drill stocks, 103.
 - Drying cavities, 139.
 - Destruction of the pulp, 260.
 - Dislocation of the inferior maxilla, 406.
 - Dental periostitis, 290.
 - treatment of, 293.

 - Ether, 410.
 - Extraction preparatory to the insertion of artificial dentures, 380.
 - Exostosis, 32.
 - effects of, 34.
 - cause of, 34.
 - Examination of decays, 135.
 - Excavators, 105.
 - manufacture of, 109.
 - Exposed pulps, 249.
 - treatment of, 251.
 - destruction of, 260.
 - Extraction of teeth, 325, 358.
-

- Extracting instruments, 334.
- Elevators, 351.
- Extraction by electro-magnetism, 420.
- Extraction of the inferior incisors, 371.

- Filling teeth, 134.
 - examination of, 135.
 - opening cavities, 136.
 - drying cavities, 150.
 - removal of decay, 138.
- Forming cavities, 142.
- Forming blocks, 160.
- Finishing fillings, 179.
- Filling by classes and modifications, 185.
- Filling with foil, 195.
- Filling with adhesive foil, 196.
- Filling large cavities on the labial surfaces of superior incisors, 231.
- Filling pulp-cavities and canals, 273.
- Forceps, 340.
- Fracture of the alveolus, 400.

- Green tartar, 24.
 - its origin, 25.
 - treatment of, 26.
- General remarks on filling, 73.
- Gold, 85.
- General remarks on extraction, 325.
- Gum Lancet, 354.

- Hooks, 352.
- Hemorrhage, 389.
- Heavy cutting-instruments, 97.
- Hill's stopping, 94.

172.

172.

172.

172.

172.

excavators, 109.

no tile, 123.

119.

teeth, 39.

41.

silver, 241.

- Pathological conditions, 233.
- Potential cautery, 266.
- Preparing the teeth and roots for filling, 281.
- Pivot teeth, 307.
 - fitting crowns of, 311.
 - attachment of, 314.
- Pellets for filling, 166.

- Removal of the dens sapientiæ, 368, 379.
- Removal of decay, 138.
- Removal of a wrong tooth, 403.

- Saliva pump, 190.
- Screw, 353.
- Silver, 83.
- Separation of the teeth, 127.
- Special cases, 226.
- Superior cuspids, extraction of, 361.
- Superior bicuspid, extraction of, 362.
- Syncope, 408.
- Scranton's drill, 101.

- Tartar, 18.
 - origin of, 19.
 - points of deposit, 20.
 - effects of, 21.
 - method of removing, 22.
- Tin, 80.
- The mallet, 171.
- The file, 119.
 - use of, 122.
- The palatal portion of the crown broken away, leaving the outer portion standing—nerve not exposed, 227.
- Treatment of inflamed dentine, 237.

Tannin or tannic acid, 240.

Terchloride of gold, 244.

The key, 336.

The method of lancing the gums, 357.

Treatment of hemorrhage, 391.

Various preparations of gold, 87.



LANE MEDICAL LIBRARY

**To avoid fine, this book should be returned
on or before the date last stamped below.**

--	--	--

STANFORD J. UNIVERSITY
MEDICAL CENTER
STANFORD, CALIF. 94305

LANE MEDICAL 11
STANFORD UNIV
MEDICAL CENTER
STANFORD, CALIF. 9

SE01 Taft, J.
T12 Operative Dentistry.
1988 33076
NAME DATE DUE

33076

